

Department of Avian Diseases

Date 13-X-70 Accession No. -17850

From JOSEPH HAEICK

Address 507 Rhode Island St - Buffalo, N.Y.

Breed Muff Tumbler No. Age 7 mo

Other Material

20-30 - only 1 bird affected

firm swelling - dorsal portion of rectum

Diagnosis Tumor - not classified

Reported. Date Oral By [Signature]

5065
rectal swab
- NSB

1 to coll Fri. 10/16/70

PM5 - NASAL discharge; mucous trachea;
Lt. wht. ; vagus nerves enlarged; tumors -
pectoral muscle; omentum & ovary

PM6 - thin; nasal discharge; mucous trachea
vagus nerves

*PM7 - Lt. wht. nasal discharge; slight clouding
air sac membranes

PM8 - thin; nasal discharge; vagus nerves, Liver,
Spleen, Kidney & proventriculus enlarged
mucosa intestine thickened

PM9 - thin; vagus nerves enlarged

PM10 - thin; nasal discharge; vagus nerves enlarged
mucosa intestine thickened micro exam neg

PM11 thin; tumors pectoral muscle liver spleen
Kidney & proventriculus enlarged; tumors intestine
with few white streaks - E. acervulina

17851-5	-
6	PPT.
7	1+
8	-
9	-
10	-
11	-

Slides

nasal discharge # 5 -
6 -
7 -

Trachea sub frozen

ORLEANS

Department of Avian Diseases

SEE 17822

Date 17-X-70 Accession No. -17851

From Bowman Poultry Farm via J. Christiansen

Address Albion, New York

Breed Babcock B 300 No. 11 (AD) Age 19 wks

Other Material Babcock 1/14/74 last 2 days 9 pages Grinch 2 wks New 14 wks J. Miller - moved Dunkirk 16 wks. AG Way Grower 16% 2 wks ago 2 1/2 wks w/ SF

Little respiratory

PM10 - thin; liver, spleen, kidney & proventriculus enlarged; tumors intestine

PM20 - thin liver, spleen & kidney enlarged, lymphoid tumors - lungs

PM30 - thin; liver, spleen & kidney enlarged; tumors lung & heart

PM40 - thin; vagus nerves enlarged; tumors liver, spleen & proventriculus

Diagnosis Neurol & visc lymph, Excrementa, Resp Inf

Reported. Date Letter 10/30 By SN

Blood Smear #5, 6, 7, 8, 9, 10, 11
Blood Agar Heart 1- No growth 2- " 3- " 4- " "



ppt	17852-2	-
	3	-
	4	PPT
ppt	5	PPT

Wyoming

Department of Avian Diseases

Date 14-X-70 Accession No. 17852

From Russell Miller via W. Weydman

Address Carriers ^{Rel.} ~~At~~ Arcade ~~Address 1818~~

Breed Babcock @ 30s No. 5(10) Age 24 wks

Other Material Babcock @ 20 wks ^{Van Ethen, N.Y.} BLASCH (Grave)

99/2200 55% 24/cage Agway 18% 4 lbs/r

PM1 - Lt. wht. head traumatized; lymphoid ^{today}

tumors ovary & omentum

PM2 - fair flesh; ovary functioning ^{starting}; Liver

mottled

PM3 - U. thin; vagus nerves enlarged; lymphoid tumors

Liver, spleen, ovary, proventriculus & omentum;

PM4 - Lt. wht. head traumatized; ovary functioning

PM5 - Lt. wht. head ^{ear lobes} traumatized; ovary functioning

Diagnosis Neural & Vasc Lymph, Hepatitis, Injury

Reported. Date Letter 10/19 By Sh

Blood Samp BGB

2, 3, Pink, yellow 2- Positive

4- Positive

5- Negative

Continue with Trazolam for 7-10 days

Wyoming

Department of Avian Diseases

SP# 17804

Date 15-X-70 Accession No. -17853

From Walter Makowski v.a G. Barthel

Address ARCADE, N.Y.

Breed H+N No. 3 Age 16 wks

Other Material Weigner

-1000 18,000 15-16 CAGES Bronch, 10 wks New 15 wks (Rouwer T)

Some knots on top of head (vacc @ 1 day w/ Turkey blood)

PM1 - Lt. wht. abscess top of head; catarrhal enteritis

PM2 - good flesh; internal organs negative
considerable amount of abdominal fat present

PM3 - good flesh; considerable amount of
abdominal fat

Diagnosis Abscess, Neg.

Reported. Date Summary 10/29 By sh

Blood Agar

#1 neck -

stop

SB65

Int -

NSG



LB-2

Department of Avian Diseases

566 17831

Date 19-X-70

Accession No. -17851

From Weidner Farms

via G. Barthel

Address North Collins

Breed H & N

No. 4(20) Age 79 wks 2 days

Other Material Weidner's Hatchery

NF-180

- PM12 - good flesh; egg yolk peritonitis
PM22 - good flesh; internal hemorrhage from liver +
 old hematocysts; ovary functioning
PM3 - fair flesh; ovary functioning; pt. hemorrhages
 liver; slight catarrhal enteritis
PM4 - good flesh; ovary functioning; hematomas
 and old hematocysts - liver; slight catarrhal
 enteritis

Diagnosis Egg yolk peritonitis, (Hepatitis)

Reported. Date Summary 10/29

By [Signature]

ECB
 3 - Neg.
 4 - Pos.

Blood Agar
 Liver 10 - No growth
 Yolk 10 - mit. stuff
 Liver 3 - mit. stuff
 Liver 4 - No growth

SAB5
 Int 304 -
 N56

✓

183

Department of Avian Diseases

SEE 178.32

Date 19-X-70 Accession No. -17855
 From Weidner Farms U. G. Barthel
 Address North Collins
 Breed H & N No. 4(20) Age 6.5 wks + 3 days
 Other Material

NF-180

PM10 - good flesh; mottled liver; kidneys enlarged.
 Dehydrated

PM20 - thin; iritis; liver, spleen & kidney somewhat
 enlarged; long bones thickened.

PM3 ^{9/28} good flesh completing molt; ovary functioning

PM4 ^{10/28} fair flesh; neck molt; ovary functioning
 Liver yellow; few ppt. hemorrhages

Diagnosis Dehydration, Ocular & Visc Lymph, Osteopetrosis

Reported. Date Summary 10/29 By Sh
E

4A

Department of Avian Diseases

17815

Date 19-X-70 Accession No. -17853
From Bert Weiner via G. Parthel
Address EDEN, N.Y.
Breed W 70 No. 2 Age 22 wks
Other Material Weiner's
breeder
wife

PM1 - fair flesh tumor pectoral muscle
molting - out of production

PM2 - neck molt; fair flesh; ovary functioning
slight Diffuse enteritis

Diagnosis Hepatitis, Tumor not classified

Reported. Date Summary 10/29 By Sn

REG

#1 - Pos.

#2 - ~~Pos~~ Neg.

AB

Department of Avian Diseases

17816

Date 19-X-70 Accession No. 17857
From Bert Weiner via G. Barthel
Address EDEN
Breed HN No. 2 Age 3 wks
Other Material Weiner's
Gressler
wire

Pm1 - Lt. wht. ribs soft; sternum pliable;
ovary functioning

Pm2 - fair flesh; tumors pectoral muscle; ribs
soft; sternum pliable; ovary functioning

Diagnosis Osteoporosis, Tumors not classified

Reported. Date Summary 10/29 By

868

1 - Ps. Neg.
2 - Neg.

7858-1	pp4.
2	=

Department of Avian Diseases

Date 20-X-70 Accession No. -17858

From Ralph Mitzel

Address 5042 Pavement Rd Lancaster 683-8380

Breed Kimber No. 2 Age 7 mos.

Other Material Marshall's @ 1 day
^{1-2/day} 4 wks floor shavings -40% production own mix laying
250 Never peaked above 40% shells free choice + some mash
Grand New f fowl grain scrub what + oats

PM1 - fair flesh; molting; mucosa intestine
thickened; catarrhal enteritis; micro exam - neg.

PM2 - fair flesh; molting; mucosa intestine
thickened; catarrhal enteritis; ascarid - 1
micro exam - neg.

Diagnosis Ascariids, Hepatitis

Reported. Date Oral to Mr Mitzel 10/18 By SL

Blood Samp #1 #2 GGB H1 - Neg Pos SGS Int 112 - Neg
2 - Neg Pos. 115 G At 200 ppm E. coli 70-100 million per ml

tumors intestine

PM6 iritis within lymphoid tumors ovary + omentum

PM7 - Lt. wht.; lymphoid foci liver + spleen

PM8 - Lt. wht.; sciatic nerves enlarged

opt

17859-3	1+
4	2+
5	1+
6	1+
7	-
8	2+

GENESEE

Department of Avian Diseases

Date 20-X-70 Accession No. 17859

From Don Starkweather via J. Christensen

Address East Pembroke

Breed Hy-Line No. 8(2D) Age 30 wks Larry Cush

Other Material Wallace hatchery @ 1 Day's Bacteria
2.5/wk. 8500 5/cages 65% prod. Bronch New Vacc AGway 18%

mortality; no production increase; some lameness

PM1 - thin; tumor upper pallet left side of cleft;

internal organs neg; sciatic nerves enlarged

PM2 - Lt. wht; legs injured - caught in wire

PM3 - Lt. wht; molting; tumors liver & kidney

PM4 - thin; small soft shelled egg abdominal cavity

mucosa intestine thickened; slight catarrhal enteritis

long bones thickened

PM5 - thin; liver spleen kidney & proventriculus enlarged

Diagnosis Ocular Neuromatosis Lymph (injury), osteopetrosis

Reported. Date Summary 12/10 By

Blood Samp Blood Agar
#3 → 8 liver #7 - No growth
Spleen #7 - No growth.

✓

17860-5 || 1⁺

Department of Avian Diseases

Date 20-X-70 Accession No. 17830

From Marvin Childs via J. Christiansen

Address RD Basom

Breed Hy Line No. S(4D) Age 19 wks

Other Material Wallace hatchery Starkweather @ 1 day
1500 floor sawdust Bronch vacc.
New 2 wks Abway Grower
Lameness 0125
Amprol

PM107 Lt. wht; vagus nerves enlarged; tumors liver
* spleen *
* spleen omentum;

PM20 - Lt. wht; mucosa intestine thickened; oocysts E. acervulina

PM30 - Lt. wht; liver & spleen enlarged

PM40 - thin; mucosa intestine thickened - oocysts

PM5 - Lt. wht; torticollis; slight air sac infection

Diagnosis Neural + Visc Lympho, E. acervulina

Reported. Date Summary 10/20 By Sz

Blood Samp

#5

R/ Continue w/ Amprol.
+ with high Vst A.

Wyoming

Department of Avian Diseases

Str 17841

-17861

Date 20-X-70 Accession No.

From Don Longhine v. G. Barthel

Address Wyoming, W.Y.

Breed W & N No. 13 Age 42 1/2 wks

Other Material Weinaver's

10,000 CAGES Layer

mortality high; prod. up little; NF-180-7-10 days

PM1 - V. thin; VAGUS nerves liver spleen Kidney
& ovary enlarged

PM2 - fair flesh; Ovary functioning; soiled vent
feathers - intestine clear; Liver slightly mottled

PM3 - V. thin; liver, spleen & Kidney enlarged;
tumors ovary & intestine

Diagnosis Neural + Visc Lymph (Hepatitis)

Reported. Date Summary 10/29 By

Wyoming

Department of Avian Diseases

See 17840

Date 20-X-70 Accession No. -17862
From William Wilson via G. Barthel
Address JAVA
Breed H&N No. 3 Age 39 wks 5 days
Other Material

8000 CAGES Layer

mortality high; prod. low NF-180 7-10 days

PM1 - neck molt; lt. wht; ribs soft; sternum pliable;

ovary functioning; mucosa intestine thickened

PM2 - fair flesh; pale comb & wattles; apt. hemorrhages

liver; ovary functioning; air sac membranes cloudy

PM3 - fair flesh; ribs soft; sternum pliable; liver

enlarged - old hematoxysts - flaccid ova

Diagnosis Osteopetrosis, Osteoporosis (CLF), (Hepatitis)

Reported. Date Summary 10/29 By JS

Blood A.

Liver 2 - No growth
3 - No growth

17863	-
-------	---

E

Department of Avian Diseases

Date 21-X-40 Accession No. -17863

From MRS. John Dampkowski 937-9783

Address 11714 Westwood Rd. Alden, N.Y.

Breed White-rock ? No. 1 Age 4 mos. NAPROX

Other Material Montgomery Ward's @ 1 day INDIANIA

²³/₅₀ floor STAYB DRY Wayne Growing Pkash Hatchery

Lameness

PMI - 4 wht. sciatic nerves enlarged, spleen
and proventriculus enlarged; mucosa intestine
thickened with white streaks anterior 1/2
numerous oocysts E. acervulina
tumor pectoral muscle

Diagnosis Neural tissue Lympho, E. acervulina

Reported. Date Dec By [Signature]

Blood Samp
#1

Blood Agar
Heart -
no growth

SEGS
HLS - No growth
Int - NSC

✓

17864/-

Department of Avian Diseases

Date 21-X-70 Accession No. 17861
From University of Buffalo 831-4010 via Paul ANDREESSEN
Animal Facility for Dr. Nakeeb
Address Capen Hall (409) Buffalo (Dr. Grafton)
Breed Obese ♀ X ♂ male No. 1 Age 1 y.r.
Other Material

Pm1 #8079 - down ribs soft, sternum pliable;
long bones brittle

Diagnosis Osteoporosis

Reported. Date Paul & Andreesen
& Dr. Nakeeb

By [Signature]

Blood Samp

#1

10537 - Live - C strain $\bar{c}$ NWL Spleen
 10534 dead - C-strain $\bar{c}$ NWL Spleen
 10535 dead - C-strain $\bar{c}$ NWL Spleen
 10545 Live - C-strain Control
 10539 dead - C-strain Control
 10548 dead - C-strain Control
 10556 Live - NWL $\bar{c}$ NWL Spleen

Blood Agar	Results	B. Green Results
Yolks - 10537 -	Coli + Sulfur forms	Coli
10534 -	Coli + Sulfur forms	Coli
10535 -	Coli + Sulfur forms	Coli
10545 -	Coli	Coli
10548 -	Coli + Sulfur forms	Coli +
10539 -	Coli + Sulfur forms	Coli +
10556 -	Coli, Sulfur forms +	Coli
Liver 10556 -	Coli +	Coli

SBGS
 Yolks $\left. \begin{array}{l} 10534 \\ 10535 \\ 10537 \end{array} \right\}$ NSG
 $\left. \begin{array}{l} 10545 \\ 10548 \\ 10539 \end{array} \right\}$ NSG - Proteins +
 10556 > NSG

Int 10535 }
 10537 }
 Int 10556 > NSG
 Liver 10556 > NSG

C-strain - EGGS from Dr. Cole - Cornell
NWH - EGGS from Kreher
C+ - control birds

Department of Avian Diseases

Date 21-X-70 Accession No. 17865
From University of Buffalo via Paul Andreessen
Animal Facility
Address 409 Capen Hall Buffalo
Breed No. 7 Age 3 days

Other Material

10539[♂] - NAVAL scab; thick gelatinous unabsorbed yolk.
10545 - NAVAL scab; thick gelatinous unabsorbed yolk.
10548[♂] - NAVAL scab; thick gelatinous unabsorbed yolk.
10534[♀] - NAVAL scab - large unabsorbed yolk.
10535[♀] - NAVAL scab - cecal contents thick; large unabsorbed yolk.
10536[♀] - NAVAL scab - cecal contents thick; large unabsorbed yolk.
10556[♂] - NAVAL scab; thick unabsorbed yolk; cecal
contents foamy; liver somewhat enlarged.

Diagnosis Omphalitis

Reported. Date Dr. Andreessen
+ Dr. Nakieb.

By [Signature]

10/28/70 Visit to UB - some chicks may have riboflavin deficiency

17866-4	-
3	-

caught 60 or 120 birds given in eye?
injection

Babcock's

WAYNE

Department of Avian Diseases

Date 21-X-70 Accession No. 17863

From Walter DeCann via Malcolm Latimer

Address RD 2 Newark, N.Y. 35-331-3639

Breed Babcock (breeders) 6300 No. 5 (30) Age 18 wks

Other Material Babcock Hatchery - Ithaca @ 1 day
200/day - 10/12 started floor straw brooder
12,000 New Pura Pullet Developer
1000/1 wk. 10 wks 10% 20,0125
Lameness - (crowded conditions + rooster in)

Given ESB₃ - Oct 8 - last day (mortality started 10/12)
deceased at 1 day

PM12 - Lt. wht; head crushed; internal organs
negative

PM2 - thin; head & neck traumatized

PM3 - Lt. wht; head traumatized; abscess top of head

PM4 - thin; iritis; hocks enlarged - yellow exudate

PM5 - thin; iritis; abscess top of head

Diagnosis Ocular lympho. cellulosis, injury

Reported. Date Oral tel 11/28/70

By

Blood Samp
#4 & #5

Blood Agar
#4 - RT #4 - Staph
Left #4 - Staph
head #5 - Staph
Abscess

Sensitivity

✓

17867-3	ppt
4	-

Control	+	+	+	+	+	+	+	0	0	0
17867-3	+	+	+	+	+	+	0	0	0	0
4	+	+	+	+	+	+	0	0	0	0

Call
after
culture
read

NIAGARA

Department of Avian Diseases

Date 22-X-70 Accession No. -17867
From Si. Diamond via Mrs. Christensen
Address Ransomville -SY1-4452
Breed broilers No. 4(20) Age 6wks

Other Material Garrison, N.J. @ 1 day
50-7 days floor rice hulls Agway Broiler Starter
400 20 + 3 nitro

Some respiratory symptoms; bloody droppings

Since Sat. pm - treating with Sulfad. drugs at 10/21

PM10 - thin; MARKED ENTERITIS - schizonts

PM20 - thin; ENTERITIS middle 1/3

PM3 - Torticollis Lt. wht; mucous trachea; mucosa
intestine thickened middle 1/3; schizonts

PM4 - Lt. wht; mucous trachea severe air sac
infection; Liver & spleen somewhat enlarged

Diagnosis E. necatrix, Colibacillosis

Reported. Date Oral tel. Mrs. 10/23/70

By

Sh

~~Blood Sample~~
#3 + 1

Blood A
Liver 4 - coli
Spleen 4 - coli

4 + 11. 10/28/70

R. Trazolidone 30mg for 10-14 days
continued w. sulf. for 60 days

Trachea 3 + 4 frozen

Genesee

Department of Avian Diseases

Date 22-X-70 Accession No. 17853

From Jim Christiansen via wife

Address Phelps Road Corfu

Breed Shavers No. 50 Age 5 days

Other Material Kreher @ 1 day
17,000 CAGES Agony bits

PM10 - unabsorbed yolk - full of blood; gizzard empty
PM30 - nasal infection; large unabsorbed yolk; feed in gizzard
PM30 - nasal infection; large unabsorbed yolk; feed in gizzard
PM40 - nasal infection; large unabsorbed yolk; feed in gizzard
PM50 - small; gizzard empty

Diagnosis Amphilatis

Reported. Date Letter 10/30 By Sn

Blood A
Yolk 1 -
2 -
3 -
4 -

BGreen
Yolk 1 - hites +
2 - " +
3 - " +
4 - " +

SRC5
Yolk 1 + 2 -
34 -

Top floor

Pm3 - fair flesh; internal organs negative

Pm4 - fair flesh; internal organs negative

CATTARAUGUS

Department of Avian Diseases

52 17811

Date 22-X-70 Accession No. 17859
 From Floyd Vedder Via C. Barthel
 Address Franklinville
 Breed N & N No. 4 Age 14 wks.

Other Material Weidner

13,000 floor shavings

Bronch new 10/5

GROWER II
NF-180-10/5/70
for 2 wks

check

Bottom

floor Pm1 - fair flesh; slight air sac infection;
 mucosa intestine thickened with white streaks
 anterior 1/2; numerous oocysts E. acervulina

Pm2 fair flesh; slight enteritis with white streaks

Diagnosis

E. acervulina

bottom floor

Negative Top floor

Reported

Date

Summary 10/29

By

In 2

AC

Department of Avian Diseases

SE 17834

Date 22-X-70 Accession No. -17370
From WEIDNER via G Barthel
Address EDEN
Breed N * N No. 4 Age 20 wks

Other Material WEIDNER @ 1 day
High 30,000 CAGES

GROWER II
NE 180-1st
2-3 wks

~~Bottom Floor PM1 - fair flesh; slight air sac infection; mucosa
intestine thickened with white streaks -
anterior 1/2 PM - they are from EA 17869
omit these slight enteritis with white streaks~~

Track Side PM1 - fair flesh; internal organs neg.
PM2 - lame; ht. wht.; dehydrated; internal organs neg.
Wood Side PM1 - fair flesh; internal organs neg.
PM2 - good flesh; ova beginning to develop

Diagnosis Dehydration Neg.

Reported. Date Summary 10/29 By [Signature]

Department of Avian Diseases

Date 23-X-70 Accession No. 17871
 From White Game Farm via Mr. Krause
 Address Basom, N.Y.
 Breed Pheasant No. 50 Age 13 wks APPROX

Other Material

found dead in field today
whole kernel corn & wheat Agway Grower pellet

Pm10 - V. thin; CONSIDERABLE post mortem change

Pm20 - V. thin; Gape worms trachea; foci Liver; abscesses lungs

Pm30 - good flesh; foci liver; Syngamus or capillaria OVA

Pm40 - fair flesh; decomposed; Syngamus or capillaria

Pm50 - fair flesh; decomposed; Syngamus ova-trachea

Diagnosis Syngamus trachea, Aspergillosis

Reported. Date Summary 10/30 By JS

SBGS Blood A. B Green
liver & lung 2D - NSC liver 2D - n/c lung 2D - n/c
liver 3D - No growth lung 2D - Malf. liver 2D - NSC
liver 2D - NSC - some Malf. - Proteus

Pangue - livers 2D - Malf.

1872-3	-
4	-

cc sent to
W. Wegman
Chautauque

Department of Avian Diseases

Date 26-X-70 Accession No. -17872
From William Sandstrom ^{with} via Mr. Stevenson
Address Ashville, N.Y. RD-2 163-8346
Breed Babcock B 305 No. 4 (2D) Age 26 wks
Other Material Babcock - Ithaca - Fitzpatrick @ 20 wks
600/6 wks 8/cages 70% production Purina Pro Lay - mild
20,000 Lameness Bronch. New York .0125 Amp. past 2 wks.

PM1 - wt. ; vagus nerves, liver, spleen & kidney
enlarged ; flaccid ova

PM2 - thin ; vagus nerves, liver, spleen & kidney
enlarged with tumors (ovary also)

PM3 - thin ; vagus nerves enlarged ; lymphoid
tumors liver, spleen & proventriculus enlarged

PM4 - fair flesh ; lame ; ribs soft, sternum pliable,
ovary functioning

Diagnosis Neural ? / Lymph, Osteoporosis

Reported. Date April Summer 7.10/38 By [Signature]

Blood Smear
#3, #4

[Signature]
R/ Oxytetracycline
with particular Ca

Chautauqua

Department of Avian Diseases

Date 26-X-70 Accession No. -17873

From Lynn Luder Via N. Stevenson

Address Forrestville, N.Y.

Breed Babcock B 300 No. 3 (ID) Age 48 Wks

240 Other Material Babcock Ithaca - Miller - Dunkirk @ 2004
28 wks 1200 2/cages 60% Grand, new/vacc Purina Pro Lay Mild
70% on chicks throughout house Started today

PM1 - thin; Liver, spleen & Kidney enlarged
diffuse enteritis anterior 2/3; oocysts; mites

PM2 - Torticollis; U. thin; Vagus nerves enlarged;
Lymphoid tumors liver, spleen & ovary

PM3 - thin; ^{N.F.} mites; Lymphoid tumors Liver, Kidney
ovary

Diagnosis N.F. mites, Hemato-visc Lympho, Int Ceci

Reported. Date Summary 10/28 By Sh

Chautauqua

Department of Avian Diseases

Date 26-X-70 Accession No. -17874
From Lynn Luder via H. Stevenson
Address Torrestville, N.Y.
Breed Kimber 134 No. 1 Age 44 wks

Other Material Marshall's @ 20 wks
⁵⁸ ₆₀ 600 2 CAGE 60-65% new prod. 8mch/dec Purina Pro lay Mils

PM1 - Slight torticollis; thin; vagus nerves,
enlarged.

Diagnosis Neuralymphomatosis
Reported. Date Summary 10/28 By Sn



E

Department of Avian Diseases

Date 26-X-70 Accession No. +17875
From Stephen's Poultry Farm (09r.06152)
Address 4781 Abbott Rd. - Hamburg NH 9-4468
Breed Rock Cornish No. 3 (15) Age 2 wks
Other Material Long Neck Hatching Elizabeth Town,
400 Pennsylvania
Curled Toes Griggs & Ball

PMID - Internal organs negative

good taken on hosts to curled - put in box
given willis

Diagnosis Riboflavin deficiency

Reported. Date

By

Blood A
Yolk - nsc
Liver - nsc

B. Geer
Liver - nsc
Yolk - nsc

SGS
Yolk - no growth
Liver - no growth
Int. - Calc

✓

Department of Avian Diseases

SEE 12871

Date 26-X-70 Accession No. 17873
 From White Game Farm via Raymond Krause
 Address BASOM, N.Y.
 Breed Pheasant Korean No. 2D Age 13 wks APPROX
 Other Material

PM 10 - traumatic injury-head micro
 exam trachea - negative

PM 2 - mucous trachea micro exam negative
 abscess lungs - yellow exudate air sac
~~membrane~~ membrane

Diagnosis Injury (head injury), Aspergillosis
 Reported Date Summary 10/30 By Sh

Stood A

Lung 2D - NSG - some mold
 Liver 2D - NSG

Chautauque

Department of Avian Diseases

Date 27-X-40 Accession No. -17877

From Kasbohm Hatchery via P.A. Baker

Address Fredonia, N.Y.

Breed Honegger No. 3 Age 4 wks 5 days

Other Material Honegger's Forrest City, Ill. @ 1 day
80 / 1 DAY 1 soublast Bruch 8 days Wayne Conc & Corn
4.00 floor New 20%
Amptok .006

pm1 - small ulcer left eye; spleen somewhat enlarged - mottled; abscess lungs

pm2 - fair flesh; internal organs negative

pm3 - good flesh; internal organs negative

Diagnosis Injury (eye) (2) (Neg)

Reported. Date Summary 12/10 By Sh

Chondro
Spleen - moderate
lung - moderate
eye - pseudomona

R. Green
Nagasaki
N.S.P.
pseudomona

S. (26)
L.S. - N.S.P.
eye - pseudomona



17878-1	3+
2	1+
3	2+
4	1+

very fatty serum

R/ 200 grams Furazolidone¹⁰⁰ for 10-14 days
 Water sanitation
 Ventilation

12

Department of Avian Diseases

Date 27-X-70 Accession No. 17878

From Richard Socha via Guy Cupps

Address RD #2 Waterford Pa. 16441

Breed Babcock No. 4 Age 8 mos.

Other Material Prudens Hatchery - Geneva, Ohio @ 20 wks

175/- 3 mos. 85% prod. 1/2 cages 18% new/ucc

Loss of wbt; loose droppings

PM1 - Lt. wbt; completing molt; ova beginning to develop

PM2 - thin; Vagus nerves, liver, spleen, kidney, ovary & proventriculus enlarged

PM3 - thin; Vagus nerves enlarged; lymphoid tumors - intestine & omentum; foamy exudate air sac

PM4 - soiled vent feathers good flesh; quite fat. liver mottled; caseous ova

Diagnosis Neural & Visc Lymph, Hepatitis, PLO, immune

Reported. Date Letter 11/4 By Sn

Blood Samp
1-4

BGB
1 - Positive
2 - Negative
3 - Positive
4 - Positive

Blood A
Liver 4 - Negative
sacs - Negative
Yolk - Negative
Int - Negative
Liver - Negative

Green
Liver 4 - Negative
Yolk 4 - Negative
Yolk 1 - Negative ✓

17879-1	-
2	-

Wyoming

Department of Avian Diseases

Date 27-X-70 Accession No. 17879

From Kenneth Becker S85-7527

Address Johnsburg

Breed Shavers No. 2 Age 23 wks

Other Material Kreher's @ 20 wks

5/100 50% 80% 20 wks Resident mulling
About 5 AGE produc. Kraft + shells named.

Lameness u. few soft shells

Pm1 - ribs soft; sternum pliable; lt. wht
flaccid ova; hard shelled egg in oviduct

Pm2 - thin; ribs soft; sternum pliable; flaccid ova
vagus nerves somewhat enlarged; lymphoid
tumors - proventriculus; sciatic nerves also
enlarged; mucosa intestine thickened; micro
exam negative

Diagnosis Osteoporosis, Neural & Lympho.

Reported. Date Oral By [Signature]

Blood Samp

#1 & 2

Rx Oyster shell as calatigut

✓

181

E

Department of Avian Diseases

SEE 17845

Date 28-X-20 Accession No. -17880
From Weidner Farms Uia G. Barthel
Address N. Collins
Breed H & N No. 2 Age 4/wks
Other Material

(JUDINE)
WESCADINE to H₂O 2lbs NE 180 FT

PM1 - Good flesh, ovary functioning

PM2 - fair flesh; ovary functioning;
old hematocyst liver

Diagnosis (Hepatitis)

Reported. Date Summary 12/4 By [Signature]

LB #4

Department of Avian Diseases

SEE 17846

Date 28-X-70 Accession No. 17881

From Weisner farm U. R. G. Barthel

Address North Collins

Breed H & N No. 2 Age 52 wks + 4 days

Other Material

PM1 fair flesh, pale comb - old hematocyst.
Liver:

PM2 - fair flesh; iritis; ovary functioning

Diagnosis Ocular lympho, (Hepatitis)

Reported. Date Summary 12/1 By [Signature]



PM4 - good flesh hemorrhages leg & pectoral muscle; bone marrow pale; intact liver spleen somewhat enlarged; micro exam - intestine - negative

PM5 - fair flesh; internal organs negative

PM6 - thin; hemorrhages leg & pectoral muscle bone marrow pale; air sac membranes cloudy.

17882-4	-
5	-
6	-

Department of Avian Diseases

Date 28-X-70 Accession No. 17382

From Sinai Dumand 791-4452

Address 1839 Balmer Rd. Ransomville

Breed N. Hampshire Rock x No. 6 (30) Age 4 wks.

25 Other Material Rex Poultry - Ransomville @ 1 Day
500 floor rice hull Agway broiler starter

Subnet in H₂O 3 days 2 lbs. NF 1.80 + 1 gal. cod liver oil

PM10 - fair flesh; feet traumatized - poked; liver & spleen
somewhat enlarged; thick exudate foot pads

PM20 - good flesh; pericarditis, perihepatitis - marked
air sac infection; diffuse enteritis - numerous
oocysts

PM30 - thin; mucous trachea; kidneys pale, full
of urates; diffuse enteritis

Diagnosis Colibacillosis, Resp Inf., Hemorrhagic syndrome

Reported. Date Oct 1st 11/4/70 By SL

Blood
 Liver 1 - Coli
 2 - Coli
 3 - Septic
 4 - Mix - Coli

SACS
Livers - NSG
Liver 4 - NSG

ALLEGANY

Department of Avian Diseases

Date 29-X-70 Accession No. 17883

From Ronald Wilson via G. Barthel

Address Fillmore, N.Y.

Breed H&N No. 6 Age 4 wks.

Other Material Weiner

230 1st wk 20 cages no acc yet Starter
28,000 20 cages no acc yet Starter
20 wks at 180 416 1/T

Pm1 - Small; caseous unabsorbed yolk

Pm2 - Small; internal organs negative

Pm3 - " " " "

Pm4 - Fair flesh; internal organs negative

Pm5 - " " " "

Pm6 - " " " "

Diagnosis Negative

Reported. Date Summary Report 12/3 By SGS

Blood A
Yolk 1 -
1 -

B. Green
Yolk 1 -
1 -

SGS
Yolk 1 -
1 -



opt

17884-1	-
2	-

Wyoming

Department of Avian Diseases

Date 29-X-70 Accession No. 17884

From Walter Makowski via G. Barthel

Address Arcade

Breed H&N No. 2 Age 18 wks

Other Material Weidner

1084 Since 1 day

19,500 / cages Grand new 16 wks

Grower II
no med

once in a while - hocks caught in wire

Pm1 - good flesh; considerable amount of abdominal fat; internal organs negative

Pm2 - good flesh; considerable amount of abdominal fat; internal organs negative

Diagnosis Negative

Reported. Date Summary 12/3 By [Signature]



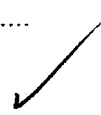

E

WAYNE

Department of Avian Diseases

Date 29-X-70 Accession No. 17388

From Marian Tank via Bill Glor

Address Newark, N.Y.

Breed De Kalb No. 4 ♂ Age 10 wks

Other Material Glor Hatchery

raised on floor on Purina feed

now have been moved to cages Grand New premises > 8 wks

Pm1- small; internal organs negative

Pm2- Lt. wht; Diffuse enteritis anterior $\frac{2}{3}$

micro exam negative

Pm3- fair flesh; internal organs negative

Pm4- good flesh; internal organs negative

Diagnosis Enteritis

Reported. Date Summary 12/10 By SGS

SGS
Int 2-

- Coli

Dist to Hatchery - Sec'y

Rf Fumazolidone 200mg/ton
for 7-10 days

Pm4 - Lt. wht.; diffuse enteritis entire length
micro exam negative

Diagnoses -

1st floor - Neg.

2nd floor - Scurvy, enteritis

CHAUTAUQUA

0128A.

Department of Avian Diseases

17818

Date 29-X-70 Accession No. 17887

From Henry Waldorf via G Barthel

Address Dunkirk, N.Y.

Breed HSD No. 4 Age 2 WKS

Other Material

286

11230

1 stays dry floor

3 wks
ago

GROWER II

BRONCH

New 9 wks

NIDRATURE

AN NF-180

1st floor:

PM1 fair flesh; internal organs negative;
bone marrow good

PM2 fair flesh; internal organs negative; bone
marrow good

2nd floor

PM3 - fair flesh; wings traumatized; diffuse
enteritis posterior 1/2; macro exam negative

Diagnosis

Reported. Date Summary 12/3 By



8/29/80

CHAUTAUQUA

Department of Avian Diseases

17818

Date 29-X-70 Accession No. 17888

From Henry Waldorf via G. Barthel

Address Dunkirk, N.Y.

Breed H & N No. 4 Age 11 wks

Other Material Weisner

13511 floor stays DRY Grower II moderate

Huddling up at night ORONCH new > 8 wks NF-180

1st floor

PM1 - fair flesh; internal organs negative; bone marrow good

PM2 - fair flesh; internal organs negative; bone marrow good

2nd floor

PM3 - lt. wht.; internal organs negative; bone marrow okay

PM4 - lt. wht.; internal organs negative; bone marrow okay

Diagnosis Negatives - butyphers

Reported. Date Summary 12/3 By Sn



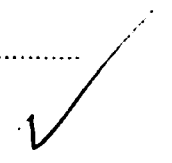

Wyoming

Department of Avian Diseases

Date 29-X-70 Accession No. 17889

From Arthur Merle via Milton Merle

Address Attica, N.Y. 591-1457

Breed Babcock (Test birds) No. 2 Age 25 wks

Other Material Babcock Ithaca @ 1 day
1-5 wks chopped straw bronch

1100 floor New vaca Agway Protein-18%

Drop 8-10% last few days 86% production 1/2 lb NF-180/T

1.59

PM1 - Lt. wht. ; Liver, spleen enlarged with
lymphoid tumors ; mucosa intestine thickened

PM2 - L151 - good flesh ; somewhat dehydrated ;
ovary functioning ; catarrhal enteritis
soft shelled egg in oviduct - pale yolk

Diagnosis Vire Lympho Dehydration, Enteritis

Reported. Date Anal of A. Merle 1/4/70 By Dr. J. N.

Blood Samp

1 + 2

RGB

1 - Neg
2 - Neg.

SEGS

INT 2-
- Coli

R. Turegidone Zoogony/Tri

ppt 17890-3 2+ fatty serum
ppt 4 2+ fatty serum

Starkweather

GENESEE

Department of Avian Diseases

Date 30-X-70

Accession No. 17890

From Larry Bush

via J. Christiansen

Address Oak St. Batavia

Breed Hy Line

No. 4(ad) Age 30 wks

Other Material Wallace Hatchery @ 1 Day

50/wk

2430 floor

53.3%
52.2%
100%

produce. Agway 18 1/2
8 1/2
New

Amprol out of feed since 10/1

PM1D - V. thin; VAGUS NERVES ENLARGED; MARKED
diffuse enteritis - oocysts mixed

PM2D V. thin; VAGUS NERVES ENLARGED; MARKED
Diffuse enteritis

PM3 good flesh; mucosa intestine thickened -
slight enteritis - oocysts few; ovary functioning

PM4 good flesh; ovary functioning; liver yellow
catarrhal enteritis

Diagnosis Neuralymphomatosis, Int Ceci(mus), Fatty liver syndrome

Reported. Date Letter Dec 9 By

Blood Samp
* 3rd

BGB
3- Neg
4- Neg

SES
Int 3rd
Protrus

Sn
E

✓

17891-1	-
2	-
3	-

Chof

Department of Avian Diseases

Date 2-XI-70 Accession No. 17891
From Pat Castricone
Address 9411 Gowanda St. Rd. N. Collins, N.Y.
Breed De Kalb 161 No. 3 Age 19 wks.
Other Material Ray Spong floor till 10 wks
26/5300 cages New Branch 11 wks Purina feed

PM1 - Lt wht; internal organs negative
PM2 - thin; pale beak & shanks; internal organs neg.
PM3 - thin; pale beak & shanks; internal organs neg.

Diagnosis

Negative

Reported.

Date

Summary 12/10
Chal to N. Collins, N.Y.

By

Ln
2

281

E

Department of Avian Diseases

522 17880

Date 3-XI-70 Accession No. 17892
 From Weidner Farms Via G. Barthel
 Address North Collins
 Breed H & N No. (20) Age 42 wks

Other Material

25,000

PM10 - U. thin; liver & kidney enlarged;
lymphoid tumors ovary & lung

PM20 - thin; vagus nerves enlarged; lymphoid
tumors - liver

Diagnosis Neural + Visc Lympho

Reported. Date Summary 12/7 By SN

✓

11/67

Oral tel to Frank Weidner

Rf Terramycin 200grams/ton for 7-10 days

103

E

Department of Avian Diseases

SE 17855

Date 3-XI-70 Accession No. 17893
 From WEIDNER Farms via C. Barthel
 Address North Collins
 Breed H&D No. (20) Age 67 wks 3 days
~~52 wks 18 days~~

Other Material

45,000

PMID - fair flesh; dehydrated; flaccid ova
 lungs congested; vent. traumatized;
 liver somewhat enlarged

PMAD - good flesh; dehydrated; liver somewhat
 enlarged - friable; egg yolk peritonitis

Diagnosis dehydration, Staph inf

Reported. Date Summary 12/4 By Sn

Blood A
 Liver 1 - Staph
 2 - Shigella

Sensitivity
 S - Dihydrostrept
 Nersoxin
 Terramycin

R - Aureomycin
 Erythromycin
 Penicillin
 Furazolidone
 Tylan

✓

104

E

Department of Avian Diseases

505 17881

Date 3-11-20

Accession No. 17894

From WEIDNER Farms

via G. Barthel

Address North Collins

Breed HEN

No. (20) Age 53 wks 3 days

Other Material

45,000

PM1D - Lt. wght; liver mottled - necrotic areas
old hemolocytes

PM2D - Fair flesh; ppt hemorrhages liver;
egg yolk peritonitis; dehydrated

Diagnosis (Hepatitis) presumptive

Reported. Date Summary 12/1

By [Signature]

Placed in
Liver 1 - No granules
2 - " "

1+	4895-1	3+
	2	3+

Department of Avian Diseases

SEE 17844

17895

Date 3-X-70

Accession No.

From John Grzedinski

via G. Barthel

Address North Collins

Breed

HN

No. 2

Age 30+

Other Material

1300

piling feed up production drop

pm1 - fair flesh; ribs soft - sternum pliable
ovary functioning

pm2 - fair flesh; ribs soft - sternum pliable
ovary functioning; tumors pectoral muscle;
ppt hemorrhages liver

Diagnosis

Osteopetrosis, Hepatitis

Reported

Date Summary 12/3

By

Ln

Glenn SAMP

BLR

#1+2

1 - Neg.
2 - Pos.



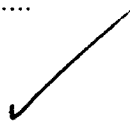

48

E

Department of Avian Diseases

17857

Date 3-XI-70 Accession No. 17896

From Bert Weiner via G. Barthel

Address EDEN, N.Y.

Breed HFN No. 10 Age 36 wks.

Other Material

Bressler
System

heads puffed - no feathers

~~PMID~~ with head traumatized; left eye missing
(injury); partial molt; internal organs negative

Diagnosis Trauma.

Reported. Date Summary 12/3 By [Signature]

✓

1 ⁺	17897-1	3 ⁺
ppt.	2	2 ⁺
	3	2 ⁺
	4	1 ⁺

E

Department of Avian Diseases

Date 4-XI-70 Accession No. 17897

From Ghor Poultry Farm 652-6190

Address Holland, N.Y.

Breed De Kalb 161 No. 4 Age 44 wks

Other Material Ghor Hatchery - Linn Co. W. Va. - Auburn, N.Y.
1950 80% 60% product Bred by new vac Reisdorf Breeder feed

PM1 - fair flesh; air sac membranes cloudy
mucosa intestine thickened

PM2 - lt. wht.; liver somewhat enlarged & mottled
mucosa intestine thickened

PM3 - thin; lymphoid tumors omentum &
proventriculus.

PM4 - thin; tumor heart & lung

Diagnosis Visc Lympho, Hepatitis, (PPLD, myxine)

Reported. Date Summary 12/10 By JS

<u>Blood Samp</u>	<u>BGB</u>	<u>Blood</u>	<u>JS</u>
<u>1 & 2, 3 & 4</u>	<u>1 Contam.</u>	<u>LIVER 1 - NEG</u>	<u>SBGS</u>
	<u>2 Pos.</u>	<u>2 - NEG</u>	<u>Int. 1, 2, 4 -</u>
	<u>4 Neg.</u>	<u>Heart 4 - Neg</u>	<u>NSG</u>
		<u>Lungs 4 - Neg</u>	

Catharagrus

Department of Avian Diseases

~~502~~ 17869

Date 4-XI-70 Accession No. 17898

From Floyd Vedder via G. Barthel

Address Franklinville

Breed H & W No. 4 Age 16 wks +

Other Material Weidner Hatchery

13,000 showings Branch new 10/15 G. R. Ower II
Nidrafur

Top Floor PM1 - good flesh; internal organs negative
PM2 - good flesh; slight enteritis; micro exam neg.

PM3 - fair flesh; slight enteritis; micro exam neg.

PM4 - Lt. wht.; slight enteritis; sciatic nerves enlarged
micro exam neg.

Diagnosis Neuralymphs, Enteritis (not identified)

Reported. Date Summary 12/3 By WJ

ORLEAN

Department of Avian Diseases

Date 4-41-70 Accession No. 17899
From E. C. Stein
Address Kendall, N.Y. 659-8416
Breed Peacock No. 1D Age 4-5 mos
Other Material own hatch

5 big run with dry coupe
raised in basement - has been in box
Scratch feed; egg yolk; Purina F & M -
Sulfanox in water for 1 wk.
wings droop - loss top knot - hump back
loss of wht. - stay as this for 1 wk.
droppings loose & watery

PMID ♀ - Liver & cecal Lesions; histomoniasis
considerable amount of grit in gizzard

Diagnosis Histomoniasis

Reported. Date Orl tel 11/5/70 By Su ✓

Rf drug to prevent Blackhead
Treat with Hepatic
Embryol in Fungicide

MONROE

Department of Avian Diseases

Date 6-XI-70 Accession No. 17900
From Joseph VerHulst 225-7367
Address 967 Long Pond Rd. Rochester N.Y. 14626
Breed Partridge No. 13 (101) Age 4 mo
Other Material L+L Pheasanty - Hegins Pa 17938
14/100 Many sick

PM - Dead birds dehydrated
- slight catarrhal enteritis - mucosa
Ham neg.

Diagnosis Dehydration
Reported. Date Letter 1/20 By Sy
Cult Blood agar liver SACs int.
- HSR several negative NSG

17901-3	-	6	-
5	-	7	-

remaining 3 lids 1/9 - toes no longer curled
 Poated 11/25/70

PM8 - Lt wht.; vagus nerves enlarged

PM9 - fair flesh; internal organs negative

PM10 - fair flesh; internal organs negative

Orleans

Department of Avian Diseases

Date 6 - XI - 70

Accession No.

17901

From Bowman Poultry Farm via Jim Christensen

Address Albion, N.Y.

Breed Babcock B-305 No. 10 2D Age 7 wks

Other Material Babcock, Ithaca @ 1 Day

1/12,000 - very few with lameness - dragging feet.
on floor - shavings + corn cob litter Vacc @ 2 wks for Herpes
14 1/2% Aquary grower - local mix with concentrates
0125 AMProl

PM10 - Fair flesh; lungs congested

PM20 - thin; dehydrated; pericarditis; perihepatitis

PM3 - Lt wht; lame; vagus & sciatic nerves enlarged

PM4 - Lt wht; lame; vagus & sciatic nerves enlarged

PM5 - Fair flesh; toes injured; internal organs - neg

PM6 - Fair flesh; vagus & sciatic nerves enlarged

PM7 - Fair flesh; sciatic nerves enlarged

Diagnosis Riboflavin deficiency, Neutrophils

Reported. Date Letter Dec 9, 1970 By

Flaco Samp

3, 4, 6, 7

OVARY, GURSA, VAGUS + SCIATIC NERVES, SILEN saved in Formalin

Several living chicks
with curled toes

17902-1	ppt.
2	-

Department of Avian Diseases

Date 9 - XI - 70 Accession No. 17902
 From Elton Brown 433 - 5610
 Address 3506 Ewings Rd. Lockport, N.Y.
 Breed H&W No. 3 (12) Age 25 wks
 Other Material Weidner @ 20 wks
26/200 in 5 wks - on floor - some lameness
Thick Laying Mash - were treated with
Bifurcan for 5 days approx 2 wks ago. Eggs prod 80+%

pm-1 V. thn - Liver + kidney enlarged - tumors intestine
pm-2 V. thn - Sciatic nerve enlarged. diffuse
enteritis - Ascarids 5+ Capillaria on
pm-3 D - vitn - Liver spleen + kidney greatly
enlarged.

Diagnosis Neuralgia, Lice, Syngly, Ascarids, Capillaria
 Reported. Date Oral By [Signature]

Blood Sample
122

R/Vit A. ✓

17903-RED	-
White	-
GREEN	-

Wyoming

Department of Avian Diseases

Date 11-XI-70 Accession No. 17903

From Elliot Dodge

Address 2040 CREEK RD. ATHENA, N.Y. 14011 535-7502

Breed Babcock P 300 No. 3 Age 4 wks

Other Material Babcock, Ithaca

18,000

Breathing in wheezing manner only on 2nd floor
more ke's were
vaccinated @ 4 days for Ne & Inf Bronch. - at hatchery

Diagnosis No Diagnosis

Reported. Date Oral By JH

Tel 11/16/70 - Remaining birds OK - no more respiratory trouble

Blood Agar
Red, Green, White

✓

17904-2	-
3	2+
4	-

CATTARAUGUS

Department of Avian Diseases

Date 12-XI-70 Accession No. -17904
From PEARL Williams via Charles Pierce
Address WEST ~~FAIR~~ Valley 942-3214
Breed DE KALB No. 9(12) Age 37 wks

Other Material Glor @ 20 wks
488/ 8560 4/CAGE 75% produc. Purina Pro-Lay 4 lbs. NF-180.

Sprayed w/ Sevin 4 wks AGO flock pale
peaked 76.5% 2 wks AGO (feathers spike)
had mites

PM1 - U. thin; Liver, spleen & Kidney greatly enlarged

PM2 - U. thin; sciatic nerves enlarged

PM3 - thin; vagus nerves, liver, spleen & Kidney enlarged

PM4 - fair flesh; ribs soft, sternum pliable if laid out

Diagnosis Neural + Visc Lympho, Osteoparosis

Reported. Date

By

Blood Samp

Sputum 11/16/70

42, 3, 4

Wyoming

Department of Avian Diseases

Date 12-XI-70 Accession No. 17905
From MRS. Richard Rohs
Address Black House Rd - Warsaw 796-3154
Breed white cross No. 1 D Age 6 mos
Other Material Hales - Batavia @ 10 days
35/70 floor Purina Growing Mash
pale & v. thin; soft shells Arsenical Sulfide in H₂O
won't eat last 2 days

OMID - v. thin; vagus nerves enlarged; tumors
liver, spleen, kidney & intestine; diffuse
enteritis - oocysts E. acervulina

Diagnosis Neural + Visc Lympho, E. acervulina
Reported. Date Dec 16/70 By Sh
Stm

Rf Treat for cocci ✓

Wyoming

Department of Avian Diseases

Date 16-XI-70 Accession No. 17906

From Joseph Ruberto

Address Rt. 78 Bliss, N.Y.

Breed Babcock ^{F-3000 WL} ~~Q 300~~ No. 1 Age 3 wks

Other Material Garrison-Br. D. Getm, N.J. @ 1 day
2/50

loss of appetite; no H₂O - 4 days; ^{Mash} switching
neck & head - stopped laying ^{oyster shells} 3 wks ago

PMO Lt wht; crop enlarged - full of fibrous
material, out of production; no grit in
gizzard; other internal organs apparently
normal

Diagnosis Impacted Crop

Reported. Date Dec

By SJ

Blood Samp

#1

Rf cherry litter
Feed grit.

Department of Avian Diseases

E

Date 16-XI-70 Accession No. 17907
From Irene Anstett
Address 1225 Lambert Drive Alden XF 7-6620
Breed NHR No. 1 Age 6 mos
Other Material Murray Mc Murray Hatchery
25 various breeds floor straw Agway
Sulmet in H₂O - 2 days

Qml good flesh; cankers mouth; caseous
plug trachea; Ascarids 10⁺; flaccid ova

Diagnosis Fowl Pox, Ascarids

Reported.

Date

Chal

By

Sm

✓

	17908-1	2+
	↑ 1 YEAR 2	2+
1+	2 YEARS 1	1+
	↓ 2	1+

NIAGARA

Department of Avian Diseases

36 ~~17902~~

Date 16-XI-70 Accession No. 17908

From Elton Brown

Address 3506 Ewings Rd Lockport 433-5610

Breed H & N No. 4 Age

Other Material Weidner @ 20 wks
1 straw
1 cage Bifuram 1 wk x-tra Vit. A Teal Bros. feed

1 yr old - 1/250 50% prod uc. - Lameness

Pm1 - good flesh; liver somewhat enlarged with
ppt hemorrhages; ascaris - few

Pm2 - fair flesh; molting; slight catarrhal enteritis

2 yrs old - 1/100 40% prod

Pm3 - good flesh; ovary functioning; ascaris - few

Pm4 - good flesh; ovary functioning; mucosa intestine
thickened; ascaris few

Diagnosis Hepatitis, Ascaris, (P. l. immune)

Reported. Date Anal tit. 12/9/70 By Sn

Blood Sample

1-4

860

1 - Pos.
2 - Pos.

Rf 200 ppm Fungicide 10-14 days
Continue w/ high Vit A.

write to

Edwin J. Alf - manager -
can be reached at 854-7400

Buffalo Braves Office
Room 712 Hotel Statler, Buffalo

Genesee

Department of Avian Diseases

Date 16-XI-70 Accession No. 17909
From Darien Lake via Leo Denez (caretaker)
Address 993 Allegany Corfu 599-3346
Breed Swan (Black) No. 20 Age Approx 2 yrs
Other Material purchased 1 mo ago from
Southwick Game Farm - Blackstone, Mass. Agway Cracked whole corn

PM 07 - callouses at joints - muscle loss; th. wght.
internal organs negative; gizzard empty
except for sand & stone

PM 20 - thin → th. wght.; very little pectoral muscle
gizzard empty except for sand & stone

Diagnosis Malnutrition (starvation)

Reported. Date Letter 11/20 By Sn

Blood A SOGS 46hr
Liver - No granules Int 1 - No granules Calc
" " " " Liver 1 - No granules
Liver 2 - No granules Liver 2 - No granules
Gizzard contents Liver #1 frozen Liver & Kidney & Gizzard contents #2

17910-3	-
4	-
5	-

Marshall

Livingston

Department of Avian Diseases

SEE 17684

Date 16-XI-70 Accession No. 17910

From George Foote via father

Address Nunda, N.Y. 4168-5928 or farm-4168-3404

Breed Kimber No. S(20) Age 37 wks

Other Material Marshall's @ 14 wks
500/11,000 10/day 81% 6/cage Cashmaker 18%
Booster F-NF-180 for 2 wks

PM10 - U. thin; liver & kidney greatly enlarged;
tumors ovary & lungs

PM20 - U. thin; liver & kidney enlarged

PM3 - thin; lame; lymphoid tumors - liver, omentum
& Bursa of Fabricius

PM4 - good flesh; ovary functioning

PM5 - good flesh; ovary functioning

Diagnosis Visceral Lymph (Negative)

Reported. Date Dec. 9 - Letter By Sy

Blood Sample
3, 4, 5



Rx Directions: Spray solution with an atomizer onto the pellets & hay until the food ingredients are slightly damp. Approximately 0.5 ml are used per animal daily for 2 wks. - fresh mixture should be prepared daily

Note: Diiodoquinolone is not soluble $\therefore$ mixture must be thoroughly shaken to put this drug into suspension before spraying

Referred by Dr. McClelland.

E

Department of Avian Diseases

Date 16-XI-70 Accession No. 17911
From Mrs. Ann B. Robinson via R.H. Williams
Address 140 Brunswick Blvd Buffalo 885-8218
Breed Chinchilla No. 12 Age 3-6 mos
Other Material own bred -

consulting Vet - Dr. McClelland 852-8276
July '69 - Dermatitis Dec '69 - Spasms
Dec '69 - Eczema breast 11/12/70 - Losing wgt.
owner treating with Griseofulven

PM1 - comatose; Dehydrated; gastritis mucosa
inflamed; watery contents - small intestine
Giardia demonstrated (p. 1211); white
striations heart muscle

Diagnosis Giardiasis

Reported. Date Oct 1st to Bob McClelland By Sen ✓
Blood SGS
Liver - No growth max max Rx - Quinacrine (Atabrine)
Kidney - No growth " " hydrochloride 0.9gm
Heart - No growth " " Diocologuolol 0.9gm
Stomach - Proteus Proteus Int - max (Diocologuin)
Water 100.0ml.

17912-3	2+
4	2+

181

E

Department of Avian Diseases

SEC 17892

17912

Date 17-XI-70

Accession No.

From WEIDNER FARMS

Via Mr Eckert

Address North Collins,

Breed H & N

No. 4 (2D) Age 43 wks 5 days

Other Material

PM1D - thin; ^{lt. wht} ovary functioning; mottled liver
 PM2D - good flesh; molting; internal organs negative
 PM3 - fair flesh; ribs soft, sternum pliable; ovary functioning slight catarrhal enteritis

PM4 - lt. wht; tumors pectoral muscle; ovary functioning mottled liver & spleen; slight catarrhal enteritis

Diagnosis Hepatitis, Staph inf.

Reported.

Date

Summary 12/4

By

In

Blood Samp
#3, 4

BLOOD A

Liver 3

Liver 4

per. 4

 Hemolytic
 Agglut.
 inf. Staph.

ECG

3 - Positive

4 - Positive

17913	#3	2+
	#4	1+

102

Department of Avian Diseases

SEC 17854

Date 17-XI-70 Accession No. 17913
 From WEIDNER FARMS via MR. Eckert
 Address North Collins
 Breed H&N No. 4 (22) Age 83 wks 3 days
 Other Material

PM10 - 4 wks : urates abdominal viscera

cyst right oviduct : Kidneys enlarged

PM20 - good flesh : liver somewhat enlarged

yellow : Kidneys enlarged

PM3 - good flesh ribs soft sternum pliable :

mottled liver : floccid ova : cyst oviduct

PM4 - fair flesh : ribs soft sternum pliable : ovary

functioning : catarrhal enteritis

Diagnosis Visceral gout, Fatty liver, Osteoporosis (CLF)

Reported. Date Summary 12/4 By Sn

Blood Samp
#384

Blood A
Liver 3 - no growth
1 - no growth
fluid 3 - inf. col. sept.

BGE
3 - NK
11 - NK

✓

183

Department of Avian Diseases

SEE 17893

Date 17-XI-70

Accession No. 17914

From WEIDNER FARMS

via Mr. Eckert

Address North Collins

Breed H&N

No. 4(20) Age 69wks 5days

Other Material

PM12 fair flesh; mottled liver; molting

PM22 fair flesh; liver somewhat enlarged, mottled; & friable; flaccid ova

PM3-good flesh; Liver enlarged, mottled & friable; flaccid ova;

PM4-fair flesh; 3 eggs oviduct; fibrous tumor attached to oviduct

Diagnosis Impaction oviduct, Hepatitis

Reported. Date Summary 12/4

By

BGO

Blood Samp
3 & 4

Blood A

LIVER 10 - No growth
20 - no growth
3 - No growth
4 - No growth

3 - Neg
4 - pos.



284

5

Department of Avian Diseases

500 17894

Date 17-XI-70 Accession No. 17915
 From WEIDNER FARMS via Mr. Eckert
 Address North Collins, N.Y.
 Breed #10 No. 4(20) Age 55 wks 3 days
 Other Material

PM12 - fair flesh; mottled liver old hematocysts
 flaccid ova

PM22 - good flesh; Liver enlarged; mottled friable
 peritonitis; Bursa of Fabricius enlarged (lymphoid)
 tumor - kidney long bones thickened

PM3 - Hwht. Pibs soft, sternum pliable; ovary
 functioning

PM4 - good flesh; mottled Liver; flaccid ova

Diagnosis Hepatitis, stup + stup inf

Reported. Date Summary 12/4 By

Blood Samp
 3 & 4

Blood A
 Liver 10 - mlt stup + stup
 20 - Abnormal
 3 - Abnormal
 4 - Abnormal
 Egg 3 - Pas
 4 - Sus

✓

<u>PM8D</u>	Severely debarked; Gizzard empty
<u>PM9D</u>	" " " "
<u>PM10D</u>	" " " "
<u>PM11</u>	Negative
<u>PM12</u>	severely debarked; Gizzard empty
<u>PM13</u>	" " " "
<u>PM14</u>	" " " "
<u>PM15</u>	" " " "
<u>PM16</u>	" " " "
<u>PM17</u>	" " " "
<u>PM18</u>	" " " "
<u>PM19</u>	" " " "
<u>PM20</u>	" " " "

Gloss A
 Livers 16 - stuck
 17 - stuck
 18 - Not stuck
 19 - stuck
 20 - stuck

cc to
Marshall's

CATTARAUGUS

Department of Avian Diseases

Date 17-XI-70 Accession No. 17916

From Birdsfoot Acres via MRS. Nevison

Address HINSDALE, New York

Breed Kimber 137 No. 34 (23D) Age 4 days

Other Material Marshall Bros. hatchery

³⁰⁰ / 7500 SHAVINGS AGWAY Early bird pre-starter
birds appear very droopy (vacc with Herpes T.V.)

PM1D Severely debeked; gizzard empty mottled Liver

PM2D Severely debeked; gizzard empty; mottled Liver

PM3D " " " "

PM4D " " " "

PM5D " " " "

PM6D " " " "

PM7D " " " "

Diagnosis Severe debeking, Septic inf.

Reported. Date Quail tet. letter 12/9 By Sn

E. Green

SEGS

Livers 2 - NSA

Livers 6 - "

Livers 16-20 - "

✓

LIVER 1 Blood
2 Septic
6 Septic
12 Septic

17917-1	2 ⁺
2	ppt
3	1 ⁺

Chor

Wyoming

Department of Avian Diseases

SEE 17636

Date 18-XI-70 Accession No. 17917

From Walter Pao via Bill Chor

Address Warsaw, N.Y.

Breed De Kalb 169 No. 3 Age 47 wks

Other Material Chor Hatchery (6000 - Phyllis Miner - Sandy Creek)

18,000 cages 2% / month - mortality

Reis Dorf Bros 18% Layer Mash New Blotch + Tremors

PM1 - thin; Liver Kidney & proventriculus ENLARGED
tumors intestine

PM2 - thin; Vagus & sciatic nerves enlarged; tumors - Liver
spleen & intestine

PM3 - V. thin; tumors omentum & kidney

Diagnosis Neural & Visc Lympho

Reported. Date Summary 12/10 By Sn

Blood Samp
1-3

✓

2 ⁺	17918-1	1 ⁺
	2	1 ⁺
1 ⁺	3	1 ⁺

Wyoming

Department of Avian Diseases

17862

Date 19-XI-70 Accession No. 17918
From William Wilson via G. Barthel
Address SAUA
Breed HN No. 3 Age 44 wks

Other Material Weidner 72%
8000 CAGES 60% Layer 3D.

production drop last 2 wks

Q1 - good flesh; mottled liver; ovary functioning
catarrhal enteritis

Q2 - fair flesh mottled liver; ovary functioning

Q3 - Lt. wht.; mottled liver; ovary functioning
catarrhal enteritis

Diagnosis Hepatitis, staph inf

Reported. Date

Summary 12/3

By

SA

Blood Samp

1-3

BBR

1 - Contam

2 - Pus

3 - Pus

Blood A.

Liver 1 - Mix staph &

2 - No growth

3 - No growth.

✓

ppt	17919	1T	-
		2T	-
ppt		1D	2+
		2D	2+

CATHARAUGUS

Department of Avian Diseases

17898.
SEE 17869

Date 19-XI-70 Accession No. 17919
From Floyd VEDDER via G. Barthel
Address Franklinville
Breed H & N No. 4 Age 19 wks.

Other Material

13,000 shavings floor
Grando New 10/5 Grower II
last 2 wks Amprol in H₂O

URS/PIRS (banded).

PM1 - fair flesh; internal organs negative

PM2 - fair flesh; internal organs negative

Downstairs

PM1 - fair flesh; internal organs negative

PM2 - good flesh; oviduct beginning to develop; internal organs negative

Diagnosis Negative (Downstairs - 2/22/71)

Reported. Date Summary 12/3 By In

Blood Samp

1T+2T
1D+2D

Gertie Voot
Trudie Powell

Box 90
Bolivar, N.Y.

Ra

Department of Avian Diseases

Date 19-XI-70

Accession No. 17920

From EAST SHARON Poultry Farm VIA Lyle EDWARDS

Address Shinghouse, Pa 814-697-6271

Breed Penobscots No. 4(2D) Age 7 wks.

Other Material MATTERNS Hatchery - Beaver Springs, Pa.
360 floor SHAVINGS Agway Broiler feed
20,000 floor

hides appear blue whitsyns Neoterramycin

Qm1- good flesh; lungs congested

Qm2- good flesh; lungs congested

Qm3- fair flesh; hemorrhages leg muscle &
over ribs; bone marrow somewhat pale

Qm4- good flesh; internal organs negative

Diagnosis

Smothered Hemorrhagic syndrome

Reported.

Date Little Dec 9, 1970 By

Good Samp
#344 → OK
↓
low to clot



Department of Avian Diseases

E

Date 19-XI-70 Accession No. 17921
 From IRENE Anstett
 Address 1225 Lambert Drive Alden
 Breed buff cochin No. Age 7 mos.
 Other Material Murray McMurray Hatchery
26 various breeds ABWAY no med.

PMID-⁸ ~~wt.~~ Cankers mouth plugged larynx
tumors liver, spleen & kidney

opened up Aracona 2 yr. friends own batch
bumblefoot.

Diagnosis Fowl Pox, Vase Lympho, Bumblefoot
 Reported. Date Qial By

0/001A

liver
- mix. d. l. g. / hemolytic

E. Green

liver
- Magnitude

SB65

liver

Trachea frozen

17922-1	-
2	-

Department of Avian Diseases

Date 19-XI-70 Accession No. 17922

From Raymond Staley via wife 741-2610

Address Clarence

Breed Vantress cross No. 2 Age 10 wks 2 days

Other Material Rex Poultry Farm - Ransomville @ 3 days
1-cupped straw
85 floor

Agway Cracked
Loss of wgt. 3-4 wks ago - pale

PM1 - thin; marked diffuse enteritis
entire length; oocysts E. acervulina

PM2 thin; mucosa intestine thickened
with white streaks entire length

Diagnosis E. acervulina

Reported. Date Dec By Sn

Blood Samp
#1 + 2

Rx treat for cocci ✓

Top Floor

Pm1 - Lt. wht.; sternum crooked; internal organs negative.

Pm2 - Lt. wht.; old fractures rt. leg & ribs rt. side
internal organs negative

17923	1D	-
	2D	1+
	1T	-
	2T	1+

B/29A

Chautauqua

Department of Avian Diseases

17887

Date 20-XI-70

Accession No. 17923

From Henry Waldorff

via G. Barthel

Address Dum Kip K, N. Y.

Breed H & N

No. 8 Age 15 wks

Other Material Weidner's

14,000

Downstairs {
PM1 - thin ; pale beak & shanks ; diffuse enteritis
anterior 1/3 ; micro exam negative
PM2 - lt. wht ; tumors pectoral muscle ; kidney
& proventriculus ; mucosa intestine thickened
middle 1/3 - micro exam negative

Diagnosis

Visceral Lymph. ^(D) ~~Downstairs~~

Reported.

Date Summary 12/3

By

^{upstairs}
Injury
[Signature]

Blood Sample

10 11
2D 2T

To P & Look:

PM1 - fair flesh; injury ^{GANGLION?} rt. foot; cecal contents
bloody; oocysts & schizonts E. tenella

PM2 - fair flesh; injury ^{band?} rt. foot; air sac
membranes cloudy; sternal bursitis; spleen
& proventriculus somewhat enlarged; oocysts - ceca

PM3 - fair flesh; injury ^{band?} rt. foot; internal organs
negative - oocysts - ceca; bursa of Fabricius -
mucosa hyperemic

Ppt Ppt	17924 - 1D	1+
	2D	1+
	3D	-
	1T	1+
	2T	2+
	3T	2+

Bldg. B.

Chautauqua

Department of Avian Diseases

17898

Date 20-XI-70

Accession No.

17924

From

Henry Waldorff

via G. Barthel

Address

Dunkirk, N.Y.

Breed

Hen

No.

6

Age

14 wks

Other Material

Weidner

18,000

stays dry
floor

Dumstair

PM1 - Fair flesh; internal organs negative. Bursae mucosa hyperemic

PM2 - thin; Injury? band? rt. foot internal organs neg. Bursae F - U. Small

PM3 - good flesh; internal organs negative

Diagnosis

~~E. tenella, Histomonas~~

Negative

Dumstair

Reported.

Date

Summary 12/3

By

Sh
Z

Good Samp

IT ID
21 20

17925-1	2 ⁺
2	3 ⁺
3	2 ⁺

Wyoming

Department of Avian Diseases

Date 24-XI-70 Accession No. 17925
From Walter Marley via J. Christiansen
Address RD Attica 591-0652
Breed Babcock B 300 No. 3 Age 16 mos

Other Material

45% production 5/cage new
production low
Grand Agway 16%.

PM1 - fair flesh; bare back; molting; liver

Somewhat enlarged; ovary functioning

PM2 - fair flesh; bare back; catarrhal enteritis
ovary functioning

PM3 (yellow) bare back; ovary functioning

12/1/70 Fair flesh; Liver yellow - slightly mottled

Diagnosis Hepatitis (Nutritional deficiency?)

Reported. Date Oral tit.

By RJ

EGG

1 - Pds
2 - Pds

R/ 200gms Fungus for 1 day
Increase histiocytes

Wyoming

Department of Avian Diseases

Date 24-XI-70 Accession No. 17926
From Walter Marley via J. Christiansen
Address RD Attica
Breed Babcock B 300 No. 1 Age 8 1/2 mos.
Other Material
77% produc. 5/cage new Brook Agway 16%
production low

PMI thin; molting; flaccid ova; catarrhal enteritis

Diagnosis

Hepatitis

Reported.

Date

Oral test

By

Ln

Blood Samp
Red

BGB
Red - Pos



Wyoming

Department of Avian Diseases

Date 24-XI-70 Accession No. 17927
From Walter Marley via J. Christensen
Address RD. Attica
Breed Babcock B 300 No. 1 Age 13 mos
Other Material
71% production 5/cage new
production low Branch Agway 16%

PM 1 - U. thin; tumors, pectoral muscles;
air sac membranes thickened with yellow
exudate; kidneys enlarged; long bones
thickened

Diagnosis Hepatitis, U. rise Lymph, Osteopetrosis
Reported. Date Chas. Tet By [Signature]

Blood Sample
Green

66-67
Green-Pas

✓

17928-3	2+
Blue	2+
GREEN	2+

LB #1

Department of Avian Diseases

SEE 17912

Date 25-XI-70 Accession No. 17928
 From Weidner Farm via C. Barthel
 Address North Collins, N.Y.
 Breed H&W No. 5 (20) Age 44 wks & 5 days
 Other Material

on Neomycin
PM1 - fair flesh; out of production; mottled liver
PM2 - thin; liver, spleen, kidney & ovary enlarged
 with lymphoid tumors
PM3 - fair flesh molting ppt hemorrhages
 liver - long bones thickened small caseous
 yolk abdominal cavity
 12/1/70 PM4 - green - fair flesh; ovary functioning; ppt hemorrhages -
 liver
PM5 blue - lt wbt; ovary functioning; ribs soft; sternum pliable
 Diagnosis Visc Lympho, Osteopetrosis, Osteoporosis CLF
 Reported. Date Summary 12/4 By Sn

<u>Blood Samp</u>	<u>Blood R</u>	<u>E. Green</u>	<u>BGG</u>
Gr., Blue, #3	Liver 10 - No Growth	Yolk 3 - No Growth	3 - Neg
	Liver 20 - " "	SECS - No Growth	
	Liver 3 - " "	Yolk 3 - No Growth	
	Heart 3 - " "	Int 3 - Cell	
		Lt H 3 - No Growth	

17929-Red	ppt
#5	3r

LB* 2

Department of Avian Diseases

SEE 17913

Date 25-XI-70 Accession No. 17929
 From Weidner Farms via G. Barthel
 Address North Collins, N.Y.
 Breed H&N No. 4 (20) Age 85 wks & 2 days
 Other Material

Pm10 - Lt. wht.; per. hepatitis; egg yolk peritonitis

Pm20 - thin; lymphoid tumors omentum

Pm3 - fair flesh; molting; ova developing; mottled liver

Pm4 - res. - 12/1/70 - fair flesh; ovary functioning
 beaded ribs; sternum pliable

Diagnosis Colibacillosis, Visc Lymph, Osteoporosis

Reported. Date Summary 12/4 By HBG

Blood A coli
 Liver 1 - no growth
 peritonium 1 - Coli +
 Liver 2 - NSG
 Liver 3 - NO GROWTH
 Heart 3 - " "

Blood Smp
 #3 - Red
SEGS
 1st #3 - no granules

BGG
 #3 - Neg
 Red4 - Neg

LB #3

Department of Avian Diseases

See 17914

Date 25-XI-70

Accession No.

17930

From Weidner Farms

via C. Barthel

Address North Collins, N.Y.

Breed

H & N

No. 4 (20) Age 7 wks + 5 days

Other Material

PM10 - Dehydrated. Fair flesh; mottled liver with hemorrhagic streaks; ovary functioning
 PM20 - good flesh; quite fat; liver yellow; old hematocysts - hemorrhage from liver; ovary functioning

2/1/70 / PM3 - fair flesh; ppt hemorrhages liver; ovary developing

PM4 - fair flesh; old hematocysts few ppt hemorrhages; ovary functioning

Diagnosis

Dehydration, Fatty liver

Reported. Date

Summary 12/4

By

In

Blood A

Liver 1 - No Growth
 Heart 1 - " "
 Liver 2 - " "
 Heart 2 - " "

BGB

3 - Neg.
 4 - Neg.

18th 4

Department of Avian Diseases

SEE 17915

Date 25-XI-20 Accession No. 17931
 From Weidner Farms via G. Barthel
 Address North Collins, N.Y.
 Breed H&D No. 4 (20) Age 5 wks + 4 days
 Other Material

on Neomycin
PM 10 - good flesh; quite fat; liver mottled
 (but not yellow); long bones thickened
PM 20 dehydrated fair flesh rt leg caught
 in wire; ovary functioning
PM 3 - 12/10 - thin; liver somewhat enlarged lymphoid
 follicles; spleen, kidney & ovary enlarged
PM 4 12/10 - good flesh; liver yellow - quite fat;
 ovary functioning

Diagnosis Osteopetrosis, Injury (caught in wire), Hepatitis
Viral Lympho, Fatty liver
 Reported. Date Summary 12/4 By R. J.

Blood A

Liver 1 - No Growth
 Heart 1 " "
 Liver 2 " "
 Heart 2 " "

EGG

3 - Neg.
 4 - Pos.

PM 12D
4732 - naval infection; unabsorbed yolk; hocks enlarged - Injury?

PM 12D
4732 - NAVAL infection; large floccid unabsorbed yolk

PM 12D
4732 - Naval infection unabsorbed yolk enlarged hocks

PM 10D
4442 - naval infection; unabsorbed yolk

PM 11D
442 - naval infection; unabsorbed yolk; enlarged hocks

PM 12D - Naval infection; unabsorbed yolk; enlarged hock focus liver

PM 13D - Enlarged hocks; unabsorbed yolk

PM 14D - unabsorbed yolk

PM 15D - urates viscera; kidneys enlarged

PM 16D - urates heart - yolk bloody

PM 17D → 23D - bloody yolks

PM 24D - 26D - urates viscera

PM 22D - 30D - bloody yolk 34D → 46D

PM 31D - urates viscera 47D → 50D

PM 33D - 442 - Enlarged hock, unabsorbed yolk

PM 5D - 50D - unabsorbed yolk 442 4732 4622

PM 6D - hemorrhage heart 62D - naval 63D - unabsorbed yolk

Blood A

Yolks 6 coli
Liver 6 Coli + Proteus
Yolks 12 - No Growth
13 few coli
14 few coli
15 coli
16 No growth

B. Green

7 NSG
Proteus +
No Growth
"
"
"

PM 63D → 66D - 6122

Wayne

Department of Avian Diseases

Date 25-XI-70 Accession No. 17932
 From Marion Tank via Rich Ghor
 Address Newark, N.Y.
 Breed De Kalb 161 Breeders No. 63D Age 2 Day
 Other Material De Kalb York Hatchery - York Pa
14,200 55¢ Dead or weak on arrival
Vacc for Marek's at hatchery

malis-banded Delivered @ arrival & dubbed

PM134442 - navel infection; unabsorbed yolk

PM224732 - navel infection; large flaccid unabsorbed yolk

PM3D4732 - navel infection; unabsorbed yolk

PM4D4622 - navel infection; unabsorbed yolk

PM5D4622 - navel infection; unabsorbed yolk

PM64732 - navel infection; unabsorbed yolk

liver-liver

Diagnosis Amphalitis, Nephritis (traumatic?)

Reported. Date Chal to Ller Tel. 12/7 By SL

Blood AGAR

YOLKS 1 - Coli
 2 " + Proteus
 3 Coli + Proteus
 4 Staph
 5 Staph

B. Green

Coli
 proteus +
 proteus +
 ?
 NSG

Summary 12/10
 565
 Yolks 175 - Proteus
 Yolk 6 - Proteus
 Yolks 1716 - Proteus



PM5 - small; thin pale beak & shanks; diffuse enteritis -
very few oocysts

PM6 - small; pale beak & shanks; diffuse enteritis -
very few oocysts

PM7 - small; pale beak & shanks; diffuse enteritis;
very few oocysts

PM8 - Lt. wht.; unabsorbed yolk; diffuse enteritis;
micro exam negative

PM9 - fair flesh; slight catarrhal enteritis

PM10 - good flesh; slight catarrhal enteritis

Chautaugus

Department of Avian Diseases

Date 25-XI-70 Accession No. -17933
From Kastholm Hatchery via R.A. Baker
Address Fredonia, NY 679-2531
Breed Honeeggars No. 10 (30) Age Pulks

Other Material
210/ 4-5/day
1/4000

Wayne Chick Mixer
Sulfam in 20 11/20 → 11/21 0135 Ampel

PM10 - small; thin; considerable post mortem change

PM20 - Small; thin; considerable post mortem change;
lungs congested

PM30 - Small; thin; considerable post mortem change;
lungs congested - smothered

PM4 - small; pale beak & shank; diffuse enteritis
very few oocytes

Diagnosis Enteritis (unidentified) Smithy
Reported. Date Summary Dec. 9 By JB

B. Greed
Yolk 8 - Coli

SBGS 4-7 - Coli
Yolk 8 - Coli shunt

Department of Avian Diseases

Date 30-XI-70 Accession No. 17934

From Paul Metz GL 7-9596

Address South Wales, N.Y.

Breed White Turkey ♀ No. 1 Age 6 mos.?

Other Material Ryan Hatchery - Calicum, N.Y.
2/100

LEG WEAKNESS

Good
pmi - flesh; rt wing traumatized; lame;

Diagnosis Injury - Trauma -

Reported. Date Dec 6/7/70 in lab. By Ln

Blood SAMP
G. Green
Yolk - Nil - centrifuge

Blood Agar
H. neck - No growth
Left neck - No growth
Liver - No growth

3/65
Yolk - NSB

PM5D - Dehydrated; good flesh, spleen somewhat enlarged; peritonitis is very functioning

PM6D - fair flesh, spleen somewhat enlarged & mottled; Kidneys enlarged flaccid ova

Sensitivity - Ship - All antibiotics OK

Amox
Doxycycline
Ampicillin
New
Van
Tetracycline
Tylenol
Furazolidone

Typed by Dr. Bruner as possible
Strep. teralis 12/1/70

E

Department of Avian Diseases

Date 30-XI-70 Accession No. 17935
From Harry Klotzbach via J. Christiansen
Address Babcock, N.Y.
Breed Babcock No. 6 D Age 14 mos.

Other Material Babcock @ 1 Day
4-5 day - past 2-3 wk. 20/ cage Bronch 8%
5800 New / vacc. prod. own mix

PM10 - dehydrated; thin; mottled liver; irregular
shaped areas of necrosis; lesions heart myocarditis
PM20 - good flesh; dehydrated; liver somewhat enlarged - mottled
flaccid ova kidneys enlarged; urates & some hemorrhage
chalky white pancreas
PM30 - good flesh; dehydrated; slightly mottled liver;
kidneys enlarged - urates; crop lining rough
PM40 - H. wht.; dehydrated; mottled liver; flaccid ova
kidneys enlarged

Diagnosis Dehydration, Strep & Strep Inf.

Reported. Date Dec 1 & 2 1970

By HN

Blood R

LIVER 1D - strep
2D - strep
3D - strep
4D - Mix strep & staph

heart 1D - strep
2D - strep
3D - strep
4D - Mix

Blood A

LIVERS - King glands
6 - strep
Heart - King glands + strep
6 - strep + strep

GBR

S - Neg.
6 - Neg.

17936-1	2'
2	2'
P ₁₄ B	2'

Genesee

Department of Avian Diseases

Date 30-XI-70 Accession No. 17936
From Mrs. ANNA Will via J. Christiansen
Address Ham. Rd. - Oakfield 948-6662
Breed Kimber 137 No. 3 Age 20 mos

Other Material Marshall's @ 20 wks
2/20 DAY S/cages - 30% Bronch / Vacc 10% NF 180
2400 / cages grad New / Vacc 16%
NF-180 for 20 days

prod. Drop 11/23
1 wk ago cages fell into pit)

PM1 - good flesh pale comb liver yellow

mottled with ppt hemorrhages ovary
functioning - few flaccid ova; spleen enlarged

PM2 - good flesh; ovary functioning; mucous trachea
air sac membranes clear on #1 and #2 and #3

12/1 PM3 - neck molt; ovary functioning; ribs soft - sternum
pliable

Diagnosis Hepatitis, Osteoporosis, Resp Inf. (11/20 min)

Reported. Date Oral tel 1/14/71 By Sn

Blood Samp
2, pink
C
irum frozen
ochia #2 frozen

Blood a
Liver 1 - Hepatitis
Spleen 1 - no growth
Liver 2 - no growth

BGB
1 - Neg
2 - pos.

OK still flesh.
Treat with
200 gram Tetracycline

Pm6 good flesh; severely debarked; internal organs neg.

Pm7 fair flesh; severely debarked, toes injured; internal organs neg

Pm8 - Lt. wht. severely debarked; toes injured; internal organs neg.

Pm9 - Lt. wht. severely debarked; internal organs neg

Pm10 Fair flesh; severely debarked; internal organs negative

Wyoming

Babcock
2nd Floor

Department of Avian Diseases

12903

Date 1-XII-70 Accession No. 17937

From Elliot DODGE

Address 2040 Creek RD. Afton 535-7502

Breed Babcock B 300 No. 10 Age 6 wks

Other Material Babcock Hatchery - Ithaca @ 1 day Marek's vacc

14 1/2 DAY - Last 10 days 22

18,000 CAGES new 4 wks AGWAY Grower no med.

PM1 - good flesh; severely debeked; internal organs neg.

PM2 - good flesh; toes injured - caught in equipment.

internal organs negative

PM3 - fair flesh; toes injured; internal organs neg.

PM4 - thin; severely debeked; dehydrated; internal organs negative; hocks enlarged

PM5 - thin; severely debeked; dehydrated; hocks enlarged; internal organs negative

Diagnosis Staphylococci arthritis, severe debeking

Reported. Date 12/11/70 By S. J.

BLOOD AGAR

hocks: r14 Staph
l14 Staph
r5 Staph
Left 5 Staph



Department of Avian Diseases

Date 2-XII-70 Accession No. 17938
 From Merle S. Clark 627-2610
649-9779
 Address 374 Buffalo St Hamburg
 Breed Finch (zebra) No. 2D Age 3 or 4 mos
 Other Material purchased in California 2 wks ago

PMID grey - dehydrated, loss of weight

PMID white - head traumatized subcutaneous hemorrhage cestode - ova

Diagnosis Dehydration, Taeniasis

Reported. Date Qual tel to Mrs Clark By fn

Blood A

Liver 1 Coli
heart 1 Coli
Liver 2 Coli
Heart 2 Coli
Lungs 2 Coli

G Green

Mus
my
col
col
my

SEGS

INT 1 - NSG
INT 2 - NSG
LH 1 - NSG
LAL 2 - NSG



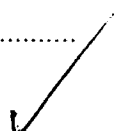

E

Diagnosis Nutritional - Riboflavin Deficiency
Reported. Date oral By Dr. R. M. M. R. M. M.

ord. 17940-3 rpt.
4 -

Chautauqua

Department of Avian Diseases

SEE 17872

Date 4-XII-70

Accession No. 17940

From William Sandstrom

via H. Stewerson

Address RD-2 Ashville, N.Y.

763-8346

Breed Babcock

Q 305

No. 4(20)

Age 31 wks

Other Material Babcock Ithaca @ 20 wks - Fitzpatrick

1381-11 wks 19/DAY

84%

20,400

Last 2 wks

8/CAGE

prod

Purina Pro-Lay mild

Some lameness

new vac

Shell-Pac

2% blood spots, checks

PM1 - good flesh; ovary functioning; few follicles
ova; peritonitis

PM 2D - U. thin; vagus nerves enlarged; lymphoid
tumors - liver, spleen, kidney, ovary & omentum

PM3 - thin; egg yolk peritonitis

PM4 - U. thin; liver spleen, kidney & proventriculus
enlarged

Diagnosis Neural & Visc Lympho, Colibacilliosis, Staph inf

Reported. Date (oral tel 12/9/70)

By

Blood Samp

Blood

ECG

#384

Liver 1 - Coli

Coli

peritonium - Coli.

Liver 3 - magnum

= magnum

Heart 3 - Mix - Staph & Coli Staph

Staph inf
20086-1/10 for 7-10 days

PM 6 thin severely debeaked; femoral tibial joint enlarged;
caseous exudate

PM 7 thin, severely debeaked; dehydrated
Toe picking? - scabs webs of feet.

PM 8 ~~B305~~ thin; severely debeaked; rt. hock enlarged;
Sternal bursitis

PM 9 ~~B305~~ thin; sternal bursitis enlarged coxal
femoral joint.

PM 10 ~~B305~~ - fair flesh; internal organs neg.

Blood A

1H #4 - deep
2H #4 - Negative
RT 5 - deep
LT 5 - deep
LT 6 - deep
Coxal 9 - deep
RT 8 - deep
LT 8 - deep

Sensitivity #5 LT - R - Aureomycin
S - Oxytetracycline
- Neomycin 400 mg
Penicillin
Furazolidone
Cebamox & Tylenol.

Pen 2

Wyoming

Department of Avian Diseases

17836

Date 7-XII-70 Accession No. 17942

From Apple Hill Farm via R. Eustace

Address Castile, N.Y. 493-2398

Breed Babcock No. 3 Age 84 wks.

Other Material Babcock @ 20 wks.

900 floor stays dry - Bronch new Agway corn town grain

PM1 - thin; vagus nerves enlarged;

PM2 - fair flesh; completing molt; short boned
ad hemorrhages liver slight diffuse enteritis

PMicro exam neg.

PM3 - iritis fair flesh ovary functioning
ascaris - few

Diagnosis Neural + Ocular Lymphomatosis, Hepatitis, Intestines

Reported. Date Dec 12/9/70 By An

Blood
Heart 1 - Hemolysis reds
Liver 2 - No granules
Heart 3 - Hemolysis reds
Liver 3 - No granules
Heart 3 - No granules

StD
2 - Neg.
3 - pos.

R 3/4 A
Freeze-dried 200 mg
10-14 days

Sensitivity

R - Penamycin

S - Aureomycin

Erythromycin

Neomycin + mix

Penicillin

Tylan

Albomix

Furazone

Wyoming

Pow 3

Department of Avian Diseases

17837

Date 7-VII-70

Accession No.

17943

From (ROGER Eustace) (APPLE Hill Farm

Address Castile, N.Y.

Ny 3-2378

Breed Babcock

R 300

No. 3

Age 32wk 3days

Other Material Babcock @ 20wk

Poult. Steffins - grower

988 Floor shavings

Agway Corn & grain

PM1 - thin; lymphoid tumors liver, spleen & Kidney
& intestine; ascarids - few

PM2 - thin; iritis; lymphoid tumors Kidney; ascarids 5+

PM3 - V. thin; lymphoid tumors liver, spleen, Kidney
diffuse enteritis; mixed oocysts; Ascarids 5+

Diagnosis Ascarids, Int. Cocci, Ocular & Visc. Lymph., Listeriosis

Reported. Date Oral tel 12/9/70

By

R/ JLA

- Will also get Fungus done

5 blood A
Liver 1 - No growth
Heart 1 - No growth
Heart 2 - No growth
Liver 3 - Hemolytic rods
Heart 3 - No growth

Cattaraugus

Department of Avian Diseases

Date 8-XII-70 Accession No. 17944
From John Childs
Address Portville, N.Y. 933-8202
Breed Kimber 137 No. 310 Age 4 wks 2 days
Other Material Marshall Bros - Ithaca coops
26/4500 last 3 days NC H₂O Branch @ 2 wks AGWAY Pacemaker 0.0125 Ampred
blood in ceca in H₂O - 2 days
PM1D - fair flesh; cecal contents bloody - oocysts

PM2D - fair flesh; cecal contents bloody

PM3D - fair flesh; cecal contents bloody

Diagnosis E. tenella

Reported. Date Dr. John Childs
12/8/70

By SW

Continue treatment for coccidiosis
Thru 1/2 strength for another 4 days
+ 0.0125% in feed until after

Pms fair flesh; internal organs negative, oviduct
beginning to develop

Pm6 fair flesh; internal organs negative-oviduct
beginning to develop

Chantargua

Bldg @
2nd floor

Department of Avian Diseases

SEE 17924

Date 9-XII-70 Accession No. 17945

From Henry Walldorf

Address Temple Rd Dunkirk

Breed HN No. 6(2D) Age 17 wks

Other Material WEIDNER'S @ 1 Day

36 Past wk. SAWDUST Bronch New 12 wks

2,000 1 floor Grower II

Lameness Amprol in H₂O 2 wks 11/21

PM1D - thin; vagus nerves liver spleen & kidney enlarged; lymphoid tissue - lungs

PM2D Lt wht; vagus nerves, liver, spleen, kidney & proventriculus enlarged

PM3 - thin; torticollis; air sac membranes cloudy with yellow exudate

PM4 - Lt wht; vagus nerves enlarged; mucosa intestine thickened

Diagnosis Neurolympho, Resp Inf.

Reported. Date summary report 1/8 By Sy

B #1

Department of Avian Diseases

SE 17928

Date 15-XII-70 Accession No. 17947
From Veisner Farms W.D. ?
Address North Collins, N.Y.
Breed H&N No. 4 (2D) Age 48 wks
Other Material

IMID good flesh flaccid ova white foci-liver
caseous core lt oviduct
PM2 good flesh quite fat; ruptured liver;
internal hemorrhage; ovary functioning
PM3 - 4 wks; ovary functioning
PM4 - good flesh; quite fat; ova developing
few flaccid ova; long bones thickened
ppt hemorrhages liver

Diagnosis Salpingitis, Bacteraemia, Osteopetrosis

Reported. Date Summary 1/8 By JS

Blood Agar

LIVER 1D - No growth

2D - Strep + Bacilli
viduct 1D - Strep + Bacilli
3 - Strep + Bacilli
VERS 4 - Strep + Bacilli

SOGS

LIVER 1D + 2D - No growth
LIVER 3-4 - No growth

B60

3 - NEG.
4 - NEG.



LB #2

Department of Avian Diseases

17929

Date 15-XII-79 Accession No. 17948
 From WEIDNER FARMS
 Address North Collins
 Breed HN No. 4 (2D) Age 88wks
 Other Material

PM1D - fair flesh; egg yolk peritonitis; thickened long bones
 PM2D good flesh; dehydrated; kidneys somewhat enlarged; long bones thickened
 PM3 - good flesh; ovary functioning
 PM4 - good flesh; ovary functioning; few ppt hemorrhages - liver

Diagnosis Bacillosis, strep + staph inf, Osteopetrosis

Reported. Date Summary 1/8 By Sn

Blood A

LIVER 1D - Brown bacilli
 2D - strep
 3 - Abnormals
 4 - staph

SEBS

Liver 1D 2D - Nagawatts
 Liver 3 + 4 - Proteus

By

BGG

3 - Neg
 4 - Neg.

✓

LB #3

Department of Avian Diseases

Date 15-XII-70 Accession No. 17949
 From WEIDNER FARMS
 Address North Collins
 Breed H&N No. (2D) Age 74 wks 4 days
 Other Material

PMO - st. wght; irregular shaped areas of necrosis -
 liver; spleen somewhat enlarged with foci;
 flaccid ova

PMO - thin; sore feet - pads cracked; long bones
 thickened; bare back

PM9 - good flesh; ovary functioning
PM4 - good flesh; ovary functioning

Diagnosis

Strep + Staph inf Osteopetrosis

Reported.

Date

Summary 1/8

By

Dr

202A
UCK 1D - Strep
2D - Staph
3 - Neg growth
4 - Neg growth

SEGS
Livers 1-2D - Neg growth
Livers 3+4 - Neg growth

5GB
3 - Sus
4 - Neg



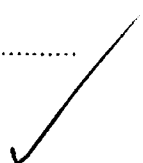

LB #4

Department of Avian Diseases

Date 15-XII-70 Accession No. 17950
 From WEIDNER FARMS
 Address NORTH COLLINS, N.Y.
 Breed 4#10 No. 4 (2D) Age 59 wks. 3 days

Other Material

P
PM10 - thin dehydrated; kidneys enlarged
 with urates.
PM15 - good flesh; quite fat; kidneys
 enlarged; urates - viscera; ovary functioning
 long bones thickened
PM3 - good flesh, ovary functioning; few flaccid
 ova; old hematocysts liver
PM4 - molting; fair flesh; mottled liver

Diagnosis Dehydration, disc. heart, strep & staph. inf. Osteopetrosis
 Reported. Date Summary 1/8 By dy

Good A
100% ID - staph
2D - no growths
1 - no growths
1 - staph

SBGS
Livers 1 & 2D - no growths
Livers 3 & 4 - no growths

BBG
3 - Neg
4 - Neg



Flood A
Yolk 1 Coli
2 Few bluffs +
3 bluffs
4 bluffs
5 bluffs

B. Green
Coli
No granite
?
No granite
?

Chautauque

Department of Avian Diseases

Date 15-XII-70 Accession No. 17951
 From WEIDNER FARMS L. Ross
 Address Silver Creek
 Breed H&N No. 5D Age 2 wks

Other Material

All chicks - gizzard empty
PM1D - unabsorbed yolk; considerable pmc
PM2D - Naval infection; unabsorbed yolk;
 Liver pale; blood in crop & gizzard
PM3D - NAVAL infection; unabsorbed yolk
PM4D - Naval infection; unabsorbed yolk;
 Liver pale; blood in crop & gizzard
PM5D - NAVAL infection; unabsorbed yolk

Diagnosis Amphulitis, Staph inf
 Reported. Date Summary 1/8 By SL

Blood A

Livers 2 - mic
 3 - mit
 4 - my
 5 - my

B Green
 ali
 ali
 ali
 NSB

SEGS
 Livers -
 Yolks - livers



Department of Avian Diseases

E

17788

Date 15-XII-70 Accession No. 17952
 From Alvin O'Dell via W. Weyland
 Address RD 2 - Akron, N.Y. LH2-2383
 Breed Babcock B 305 No. 3 Age 20 wks.
 Other Material Babcock Ithaca @ 20 wks - G. Smith
 962 cages Bronch new / MacAgway
 H. wht.

PM1 - thin; internal organs neg. except for small
 unabsorbed caseous yolk in abdominal cavity

PM2 - H. wht.; ova beginning to develop

PM3 - fair flesh; ovary functioning

Diagnosis Immature

Reported.

Date

Letter Jan. 8

By

Sh

Good Samp

#1, 2, 3

SEGS

Yolk ± no growths

✓

⁺

17953-1	2 ⁺
2	2 ⁺
3	2 ⁺
4	2 ⁺

MONROE

Department of Avian Diseases

Date 16-XII-70 Accession No. 17953
 From Summit Ridge via J. Christensen
 Address Hilton
 Breed H#N No. 4 Age 11 mos

Other Material Weidner @ 20 wks (Wilson-Fillmore)
2.7% / 3 mos 10 days New 8/cage Agway 16%
25.00 BRONCHIS 4/165 WT-100 -12 1/4 12/11
70% - 80% Pox 20 wks
PROD - peeked

Qm1 - good flesh; ovary functioning; ppt hemorrhages liver
Qm2 - Lt. wht. molting
Qm3 - thin; vagus nerves enlarged; tumors - liver,
 Spleen & intestine
Qm4 - good flesh; few small ova developing
 ppt hemorrhages liver; long bones thickened

Diagnosis Neural + Visc Lympho, Osteopetrosis, Hepatitis
 Reported. Date Summary 1/8 By SN
B60

1 - Pos.
2 - Pos.
3 - Pos.
4 - Pos.

R. Zoogram Furezilday

17954- GREEN 3+

YELLOW	2+
1	2+
2	2+

was
F. Weidner
farm
changed Oct 10

CATTARAUGUS

Department of Avian Diseases

17919

Date 17-XII-70 Accession No. 17954

From MR. HOWARD Converse

Address FRANKLINVILLE 676-5690

Breed HEN No. 4 Age 23wks

Other Material Weidner @ Day

199 Tot on Sawdust New Branch 1/5
7000 bottom floor

Some Respiratory trouble

PM1 - Lt. wht. ; internal organs negative

PM2 - good flesh ; internal organs negative ;

Ova beginning to develop

Diagnosis Immature

Reported. Date Summary 2/15/71 By Sn

Blood SAMT

1, 2, yellow green

liver, spleen, kidney, ovary & heart & mucosa
intestine thickened - micro exam negative

179.55-4	ppt.
5	-

RECEIVED
anyway
how

MONROE

Department of Avian Diseases

Date 16-XII-70 Accession No. 17955

From Summit Ridge via J. Christiansen

Address Lifton

Breed H&N No. 5(30) Age 25 wks

Other Material WEIDNER
5% 1 wk 78% 24/CAGE Deonch
12893 PROD. new Post-20 wks. ABWAY 18%
mortality

PM12 - U thin: tumors liver, spleen, kidney, ovary,
proventriculus & intestine

PM22 - U thin: sciatic nerves enlarged: tumors
liver, spleen, kidney, intestine & heart

PM30 - U thin: Liver & Kidneys enlarged

PM41 - U thin: Liver spleen & kidney enlarged:
tumors ovary & heart

PM5 - U thin: vagus nerves enlarged: tumors -

Diagnosis Neural & Visc Lympho

Reported. Date Summary 1/8 By Ln

Cult Blood agar Hearts
1 - No growth
2 - No growth
3 - Few hemolytic giant bacilli?
4 - No growth
5 - No growth

11956	-	-
2	-	-
3	-	-

Department of Avian Diseases

Date 17-III-70 Accession No. 17956

From Ray Benz 649-6258

Address Abbott Rd Hamburg

Breed Shaver 288 No. 30 Age 21 wks

Other Material Kreher @ 20 wks

500 floor 1002/day New Bronchial Agway cone + grain own

Some still coughing (4 wks ago wacc) No mds

Pm1 - Fair flesh; VAGUS NERVES ENLARGED &

Sciatic nerves; ova beginning to develop

Micro exam - few oocysts

Pm2 - Lt wht; vagus nerves enlarged; ova

beginning to develop

Pm3 - Lt wht; vagus nerves enlarged

lymphoid tumors liver ovary omentum

& Intestine, ascites

Diagnosis Neural & Visc Lympho

Reported. Date Eval tit. By Sn

Food Samp
12,3

Chautauqua

Department of Avian Diseases

17951

Date 18-XII-70 Accession No. 17957
From Harry Ross via G. Parthe
Address Silver Creek
Breed H & D No. 6 (3.D) Age 3 wks

Other Material

71/4200

Flour

vacc
for Mareks

PM12 - Small, dehydrated

PM23 - decomposed

PM3D - Fair flesh; lungs congested

PM4 - good flesh; internal organs negative

PM5 - fair flesh; internal organs negative

PM6 - fair flesh; internal organs negative

Diagnosis

Dehydrated, Smothered

(W.G.)

Reported.

Date

January 1/8

By

[Signature]

✓

Chantaguz

B 8/28
JOP

Department of Avian Diseases

17945

Date 18-XII-70 Accession No. 17958

From Henry Walldorff via G. Barthel

Address Temple Rd Dunkirk

Breed #1 No. 4 Age 19 wks

Other Material Weidner's @ 1 day

Zoo sawdust floor Bronch new > 12 wks

PM1 - thin; vagus nerves enlarged; tumors liver & ovary

cecal contents bloody; numerous oocysts

PM2 - U. thin; lymphoid tumors liver spleen

& proventriculus mucosa intestine thickened

marked enteritis middle 1/3 oocysts & schizonts

cecal mucosa rough & bloody

PM3 - thin; severe necrotic enteritis anterior 1/4

oocysts & schizonts

PM4 good flesh; internal organs negative

Diagnosis E. tenella, E. brunetti, Neum. & Lymph

Reported. Date Summary 1/8 By J. J.

Rx treat for cocci ✓

Allegany

Department of Avian Diseases

Date 21-XII-78 Accession No. 17959
From James Fitzpatrick via Loughlin
Address Whitesville
Breed Babcock 305 No. 5 Age 7 wks.

Other Material Babcock Thoma @ 1 day
1.5% 36,000 floor Shavings from New 4 wks Purina Chick Starlena
marex's oacc 20-0125

general check

PM1 - fair flesh; internal organs negative

PM2 - fair flesh; internal organs negative

PM3 - fair flesh; slight enteritis - few white streaks
oo cysts E. acerulina

PM4 - fair flesh; internal organs negative

PM5 - fair flesh; internal organs negative

Diagnosis E. acerulina, (Negative)

Reported. Date Letter Jan 8 By Sh



Black Tape
2nd floor
E 300

Wyoming

Department of Avian Diseases

17941

Date 21-XII-70 Accession No. 17960

From Elliott DODGE

Address 2040 CREEK RD. ITHACA, N.Y. 535-7502

Breed Babcock E 305 No. 5 Age 9 wks
10 wks

Other Material Babcock - Ithaca @ 1 day

31,500 Bronch, VACC
New 4 days 4 wks

40% Lanes culled or now okay Since 12/18

PM1 banded - thin; ENLARGED hocks; spleen somewhat enlarged

PM2 - thin; severely debeked; hock enlarged

PM3 - thin - hock & foot pad enlarged; caseous exudate

PM4 - thin; severely debeked

PM5 - thin; severely debeked; hock enlarged

spleen somewhat enlarged

Diagnosis Staph arthritis, severe debeking

Reported. Date Oral By [Signature]

- 3/1000 A - Hocks
1 - Staph
2 - No growth
3 - No growth
5 - Staph

Green

E

Department of Avian Diseases

SEE 17895

Date 22-XII-70 Accession No. 17961

From John Grzedinski via G. Barthel

Address North Collins

Breed 4/10 No. 2 Age 55 wks

Other Material WEIDNER @ 20 wks
alms 1/2 9,200 3/4 CAGES 65% PROD. LAYER D

PM1 - fair flesh; molting; fibrous tumor
thoracic inlet & omentum

Dist 12/30 PM2 - fair flesh; completing molt; ova
beginning to develop

Diagnosis Molting, Tumor (not classified - probably fibrous)

Reported. Date Summary 1/8 By Sn

Blood Samp
182

Cut SBCS liver - HSC
yolk HSC



CATHARAUGUS

Department of Avian Diseases

Date 22-XII-70 Accession No. 17962

From WALTER MAKOWSKI via G. Barthel

Address FREEDOM, N.Y.

Breed H&N No. 6D Age 4 days

Other Material WEIDNER

100
10,500 CAGES VACC-MAREK'S STARTER
NF-180-416/T

PM12 NAVAL infection unabsorbed yolk; feed in gizz
PM22 NAVAL infection unabsorbed yolk; feed in gizzard
PM32 GIZZARD Empty; Dehydrated
PM42 Dehydrated; gizzard empty
PM52 Dehydrated; gizzard empty
PM62 Dehydrated; gizzard empty

Diagnosis Amphelitis, Staph inf.

Reported. Date Summary 1/8 By Ln

700 D A
IK 1 staph
2 staph
CR 1 staph
2 staph

B Green
staph
1
1

5065
Yolks - also
Livers - also



E

#1 white
LE

Department of Avian Diseases

17947

Date 22-XII-70 Accession No. 17963
From WEIDNER FARMS VIA G. Barthel
Address North Collins
Breed H/N No. 4 (2D) Age 49 wks
Other Material

PM1D- fair flesh; flaccid ova; mottled liver;
old hematocysts

PM2D- fair flesh; peritonitis; perihepatitis;
flaccid ova

PM3- fair flesh; sternum cracked; ovary
functioning

PM4- fair flesh; ovary functioning

Det.
12/30

Diagnosis Colibacillosis, Hepatitis

Reported. Date Summary 1/5 By Ln

Blood A
LIVER 1D ~~2D~~ degranulo
2D ~~11/10/70~~ calo

✓

103-1000

E

Department of Avian Diseases

17949

Date 22-XII-70 Accession No. 17964
From WEIDNER FARMS via G. Barthel
Address North Collins, N.Y.
Breed HN No. 4 (22) Age 75 wks 4 days
Other Material

PM10 - good flesh; mottled friable liver;
Kidneys somewhat enlarged
PM20 - fair flesh; mottled liver; heart enlarged

Dest 28-II-71 PM3 - molting
PM4 - molting

Diagnosis

Strep inf.

Reported. Date

Summary

By

SL

Blood A

Liver ID - Strep
20 - no growth

LB #4 yellow

E

Department of Avian Diseases

17950

Date 22-XII-70 Accession No. 17965
From WEIDNER FARMS via C. Carthel
Address North Collins
Breed H & N No. 4 (2D) Age 60 wks 3 days
Other Material

PM10 fair flesh; liver somewhat enlarged
necrotic foci & friable; old hematocysts
PM2 fair flesh; necrotic area liver; kidneys enlarged
PM3 DEST. 15-I-71 - molting; old hematocysts liver

Diagnosis Steph inf Hepatitis
Reported. Date Summary 1/8 By Sh
Blood H
Liver 1D - Hepatitis
2D - Steph

E

Department of Avian Diseases

Date 22-XII-70 Accession No. 17966

From Morris M Pfennig 741-2600

Address 8270 CLARENCE C. RD E. Amherst, N.Y.

Breed Golden Cross No. 212 Age 36 wks

Other Material Garrison hatchery

15 - 1st yr 125 - floor dry dry GLF Laying Mash

PM1 U thin ; colic granuloma intestine
diffuse enteritis ; ascarids ; capillaria
& oocysts E. acerulina

PM2 - U thin ; crop mucosa rough - micro exam
negative ; mucosa intestine thickened with
white streaks - entire length - numerous oocysts

Diagnosis E. acerulina, Ascarid, Capillaria, Colic granuloma

Reported. Date Dec By Len

@ back Samp
#2

Rf Amersal sal.
Vit A. or Breeder Mash.

Int #2 - Terminal

CATTARAUGUS

Department of Avian Diseases

Date 23 - XII - 70 Accession No. 17967
From John Childs See 17944
Address Portville, N.Y.
Breed Kimber 137 No. 3D Age 6 wks 3 days
Other Material MARSHALL BROS ITHACA
4/500 New H₂O Quay Recorder
Brooch 2 wks

PM-1 D - Good flesh - head crushed - internal organs neg
PM-2 D - Thin diffuse enteritis - micro exam neg
cecal contents watery - micro exam neg
PM-3 - Destroyed - Fair flesh internal organs neg

Diagnosis Enteritis not identified

Reported. Date Oral tel

By SG

Department of Avian Diseases

Date 23 - XII - 70

Accession No. 17968

From Weidner Hatchery

via George Barthel

Address

Breed

No. 12 (6D) Age 1 day

Other Material

PM-D - Navel inf - large unabsorbed yolk " "
Some enlargement hocks. "

PM. Live 1 Cornetase - navel inf large unabsorbed yolk
2. Spriddle leg - hock enlarged.
3 " " navel inf - large unabsorbed yolk
4 " " hock somewhat enlarged

Diagnosis Omphalitis, Staph inf -

Reported. Date Summary 1/8 By

Cult. joints - Hemolytic Staph.
Black eggs yolk - D - 1 Staph
2 Hem Staph
3 Staph
4 Hem Staph

L yolk, 1 Staph
2 Staph
3 Staph

Cult SPS - n/sa

E

17969-3	-
4	-
5	-
6	1+

Steuben

Department of Avian Diseases

Date 23-XI-70 Accession No. 17969

From Bernard Jones by Glor

Address Cohocton, N.Y.

Breed DE KALB No. 6 (5) Age 20 wks

Other Material GLOR HATCHERY

12,000 5/CAGES new dust #150 20 days PURINA Pullet DEVELOPER

Black/white
AE Tremors quills

PM12 - Good flesh; Ovary functioning; lungs partially congested

PM20 - fair flesh; lungs congested

PM3 - fair flesh; internal organs negative

PM4 - Lt wht; severely debilitated; feet discolored
hocks enlarged - fluid; mottled liver

PM5 ♂ - fair flesh; internal organs negative

PM6 ♂ - Lt wht severely debilitated

Diagnosis Severe debility

Reported. Date Summary 1/8 By SG

Cult #4 live Negative
hack Negative

Ontario

Department of Avian Diseases

Date 23-XII-70 Accession No. 17970
From Leonard Struck by Star
Address Phelps, N.Y.
Breed DE KALB No. D Age 24 wks

Other Material

14,000

Brand, 4 wks, 7 days
new, 14 wks
AE-tremors, 9 wks

PURINA PRO-LAY

Q.M.I.D. - Fair Flesh; dehydrated

Diagnosis

Dehydration

Reported.

Date

Summary

1/8

By

Star

✓

Wyoming

Department of Avian Diseases

Date 28-XII-70 Accession No. 17971

From Joseph Ruberta

Address P.O. Box 78 Bliss, Wyo 14024

Breed SCW F-300B No. 2(1) Age 9 mos.

Other Material GARRISON Hatchery - Bridgeton, N.J. @ 1 day
live - stopped laying 2-3 wks ago - inactive in feed or water
comb shriveled 5/50
feathers blew up PURINA

PM 10 - V. thin - liver enlarged w/ lymphoid tumors

PM 2 Thin - vent feathers soiled - yellow-green.
liver, spleen & kidney enlarged - w/ lymphoid tumors

Diagnosis Visc. Lympho.

Reported. Date Oral By Suz

Blood Samp
#2



WL on Farm /12

1 1/2 yr.

opt 17972 | 1⁺ |

Genesee

Department of Avian Diseases

Date 29-XII-70 Accession No. 17972
From ED. WARNER
Address 3105 Townline Rd. - Cortu, N.Y.
Breed New Hampshire Red No. _____ Age 1 1/2 - 2 yrs
Other Material D. Perrin - S. Wales - purchased in Aug.
35 floor shavings 12-14 DAY AGWAY Laying Mash
head back - chest out 3 dropper fulls Sulmet
not eating ; several others looking mopey

PM1 Torticollis lt. wht; mucous trachea;
air sac membranes cloudy; conjunctivitis
ascarids s⁺; lice

Diagnosis Lice, Ascarids, Resp Inf
Reported. Date _____ By Sh

Blood Sample
1

Blood A.
Left hock - abnorm.

TRACHEA FROZEN

Culls -

1st floor

0305

3

3

0

1

0

2nd floor

0300

3

2

3

4

4

5

4

Wyoming

Department of Avian Diseases

17960

Date 29-XII-70 Accession No. 17973

From Elliott DODGE

Address 2040 CREEK RD. ATTICA 535-7502

Breed Babcock No. 5 Age 10 1/2 wks

Other Material

3/500 cages Branch 4 days
Lameness (overall flock - good) New 4 wks AGWAY CAGE GROW
MARK'S

1st floor

PM1 - thin rt. hock enlarged

thin; left hock enlarged

2nd floor

PM1 - thin left hock enlarged

PM2 - thin; rt. hock enlarged rt foot swollen

PM3 - fair flesh saddle leg; spleen & proventriculus

somewhat enlarged; sciatic nerves enlarged

Diagnosis Staph arthritis, Neutrophils

Reported. Date Oral tit 12/30/70 By Sn

3/00D A

KS 1 - No growth
2 - No growth
1 - No growth
2 - " " " " " "
3 - No growth

Livers 1 - No growth
2 - No growth
1 - No growth
2 - No growth
3 - No growth

Formalin → NERVES, Liver, spleen, provent., kidney, ovary

PM6D - U. thin; ascites; lymphoid tumors liver, spleen & ovary; proventriculus enlarged

PM7D dest.; U. thin; vagus nerves enlarged; ovary & proventriculus enlarged

PM8 - U. thin; vagus nerves enlarged; liver, kidney & ovary enlarged;

PM9 - fair flesh; internal organs negative, ova beginning to develop

PM10 - Lt. wht.; Liver & kidney enlarged

30

17974 - 8	-
9	3+
10	-

WAS
EDGAR AMES

KREIER

Allegany

Department of Avian Diseases

Date 29-XII-70 Accession No. -17974
From Jim Rickertson via J. Christiansen
Address Fillmore, N.Y.
Breed Babcock B305 No. 10(70) Age 22 wks
Other Material EGGS - Babcock - Ithaca ^{5-7 wks} Grayer
^{4 D. Kieher} OWN hatch
24 DAY / Last week 16,000 20% PRODUCE CAGES ^{Branch 2 wks} new 17 wks AGWAY 18%
sneezing a little some lameness ^{100g NF-180 12/28 done}
PM1D - dest very thin vagus nerves enlarged
Liver, spleen, ovary & proventriculus enlarged
PM2D - very thin vagus nerves enlarged ovary & proventriculus
enlarged
PM3D - lt. wht. Liver spleen kidney & proventriculus
enlarged
PM4D - lt. wht. vagus & sciatic nerves enlarged
PM5D - lt. wht. vagus nerves enlarged
Diagnosis Neurolympho + luse Lympho,
Reported. Date Summary 3-15-71 By Ln

Blood Samp
8, 9, 10

Marshall

CATHARAUGUS

Department of Avian Diseases

17967

Date 4-1-71 Accession No. 17975

From John Childs

Address Portville

Breed Kimber No. 4 Age 7 wks 3 days

Other Material Marshall Bros. Hatchery

90

4500

PM1 - Lt. wht. ; mucosa intestine somewhat thickened

PM2 - thin ; mucosa intestine thickened ;
micro exam

PM3 - thin Diffuse enteritis ; micro exam neg.

PM4 - thin marked Diffuse catarrhal enteritis
micro exam negative

Diagnosis Enteritis (not identified)

Reported. Date Oral test By

SGGS
Int 2,3,4 = NSG

✓
R/ Neomycin
or Farnazolidine

PM3 - thin; lame; vagus & sciatic nerves enlarged;
mucosa intestine thickened - ~~E. acc~~

17976-1	2+
2	2+
3	2+

E

Department of Avian Diseases

Date 4-I-71 Accession No. 17976
 From Clem Riefler 649-4323
 Address 3834 Eckhardt - Hamburg
 Breed H&N No. 3 Age 30 wks
 Other Material Weidner @ 20 wks
43/10/12 wks STRAW >6% Richardson All mash
200 Floor may produc. No med.

PM1 - Lt. wht. ; foci Liver ; spleen Kidney &
 proventriculus enlarged ; nodules heart ;
 mucosa intestine thickened ; Diffuse enteritis
 cecal contents blood tinged Int - few oocysts E. acervulina
 ceca - numerous oocysts E. tenella

PM2 Lt. wht. ; nasal discharge ; slight airsac
 infection ; foci Liver ; spleen Kidney &
 proventriculus enlarged ; mucosa intestine
 thickened Diffuse enteritis ; E. acervulina

Diagnosis Neural & Visc Lymph., E. tenella, E. acervulina, Resp. Inf. (H&N)

Reported. Date _____ By Sn

3/100 Samp
= 1, 2, 3

3/100 A.

LIVER 1 - Macrocytes
 2 - Microcytes
Heart 1 - mf - Hemorrhage &
clot

SEGS

Livers - NSG

R. P. Humphrey

✓

Department of Avian Diseases

E

Date 5-~~21~~ I-71 Accession No. 17977
 From HARRY Klotzbach via J. Christiansen
 Address BASOM, N.Y.

Breed - No. 4D Age 20 wks

Other Material Arbor Acres @ 1 Day - cage grown
20/3 days 8/CAGE New Branch 2.0000 Agway Supp. + corn
17700

PM1D - V. thin, liver spleen Kidney & ovary
enlarged

PM2D - V. thin; liver, spleen, Kidney & ovary
enlarged

PM3D - thin; Liver, spleen, Kidney & ovary
enlarged

PM4D - Lt. wht; vagus nerves, Liver, spleen
& Kidney enlarged

Diagnosis Neural & Visc Lympho

Reported. Date

one to Christiansen 1/5/71

By

[Signature]

Blood A

- heart 1 - No growth
- 2 - Mt. Staphylococcus
- 3 -
- 4 -

mucous intestine thickened; diffuse enteritis
few oocysts

PM4 - Lt. wht.; vagus nerves, liver & kidney enlarged.
ascarids so⁺

PM5 - thin; VAGUS NERVES ENLARGED; tumor-Ovary

PM6 - H. wht.; liver spleen kidney ovary &
proventriculus enlarged, tumors-intestine
diffuse enteritis; few oocysts

PM7 fair flesh vagus nerves liver spleen &
proventriculus enlarged mucous intestine
thickened with few oocysts & few ascarids

ppt

17978-2	-
3	-
4	-
5	-
6	-
7	-

sensitivity - sensitive to

Quercus	Tylen
Erythra	Furone
Albany	Pharm
Pensill	ulbom
Terran	

old
BARN

E

Department of Avian Diseases

Date 6-I-71 Accession No. 17978

From Kreher Poultry Farm via don.

Address Clarence, N.Y.

Breed Babcock B 310 No. 7 (12) Age 25 wks

Other Material own hatch - eggs from Babcock
35- last 2 wks floor straw Agway 18%
14,500 - morbid 3500 dopey looking thin new vac 60% production

PM1 - 1 thin; Vagus nerves enlarged; tumors
liver kidney; proventriculus & heart
few ascarids

PM2 - 1 thin; mucous intestine thickened
with white streaks anterior 1/2 - numerous oocytes

PM3 - thin; vagus nerves enlarged tumors
pectoral muscle; spleen & proventriculus enlarged →
Diagnosis Neural + Visc Lympho, E. peritonitis, Ascarids, Leishmania, Hepatitis

Reported. Date Summary 3-15-71 By Sn

Blood Samp Blood A H 5 - Neg results
#2, 3, 4 Heart 1 - Hemofly & fly #6 - " "
2 - Hemofly & fly #7 - " "
3 - Magnified
4 - Magnified
266 5 - Neg 6 - Neg 7 - Bas.
R. Amant. ✓ Vet A. Hypomyces 1/13/70
Tel. to Henry 14 200g vms Favosclerid Jan 10 1971

ALLEGANY

Department of Avian Diseases

SEE 17883

Date 7-I-71 Accession No. 17979

From Ron Wilson via G. Barthel

Address Fillmore

Breed H & N No. 4 Age 13 wks

Other Material WEIDNER

408 Tot.

28,000 10 CAGES new 8 wks Branch 1 new Grouper II no med

(2 unmarked - upstairs - higher mortality)

TS (PM1 - fair flesh; scab on toe & web; internal organs - negative)

(PM2 - fair flesh; internal organs negative)

(PM3 - fair flesh; spleen somewhat enlarged; slight catarrhal enteritis; micro exam negative)

(PM4 - fair flesh; slight enteritis; micro exam - neg)

Diagnosis Negative (Injury foot (bux))

Reported. Date Summary 1/8 By TH



Wyoming

Department of Avian Diseases

Date 7-I-71 Accession No. 17980
From Charles Rowley via G. Barthel
Address Castile
Breed H & N No. 2 Age 6 wks

Other Material WEIDNER @ 1 day
550 1st wk mostly 7 SHAVINGS moreks and Grouper I inidratu
5200 floor

General check

Pm1 - fair flesh; internal organs negative

Pm2 - fair flesh; internal organs negative

Diagnosis Negative

Reported. Date Summary 1/8 By Hz

PMS - thin; vagus & sciatic nerves enlarged;

Pm6 - thin; vagus & sciatic nerves enlarged; lymphoid tumors liver; mucosa intestine thickened
few oocysts white streaks
E. acerulina

7981-4	-
5	-
6	-

Department of Avian Diseases

Date 7-I-71 Accession No. 17981

From ANNA Will via S. Christiansen

Address Ham Rd Oakfield - 948-6662

Breed Kimber No. 6 (SD) Age 27 wks

Other Material Marshall's @ 20 wks was Mrs. Miller ^{Red Creek}

76 1260 5 CAGES Bronco New 1000 AGWAY 16%

65% Produce - Some respiratory sounds

PM10 - Very thin; lymphoid tumors - ovary

PM20 - Very thin; lymphoid tumors liver

Spleen greatly enlarged

PM30 - Very thin; lymphoid tumors liver, spleen,

Kidney & ovary

PM40 - Very thin; lymphoid tumors liver, spleen,

Kidney & omentum & intestine

Diagnosis Neural & Visc Lymph, Listeriosis, Exacerbation

Reported. Date Oral tel 1/14/71 By Sy

Blood Sample

H, S, L

Blood A

H-10 - Hemolytic
H-20 - Hemolytic
L-20 -
H-30 -

Blood A

H-4 - Hemolytic
H-5 - Hemolytic
H-6 - Hemolytic

R/Tetracycline
200 mg
for 7 days

Dr. Furukawa

Polonium

1+

17982 4A-1	-
2	-

AA

E

Department of Avian Diseases

Date 8-I-71 Accession No. 17982
 From Bert Weiner via G. Barthel
 Address EDEN, N.Y.
 Breed HEB No. 2 Age 3 weeks
 Other Material Werner Hatchery
4-6 days - 3 wks 85% Bressler prod. Breeder E. mos.
5800

PM1 - Good flesh; ovary functioning
 Slight catarrhal enteritis - apmucosa-
thickened.

PM2 - fair flesh; ovary functioning
 1st eye injured eye lid thickened

Diagnosis Moultitis (mycosis), Injury, Hepatitis
 Reported. Date Summary 1-28 By Ln

Blood Samp
#1, 2

86B
1 - Pos.
2 - Sus.

5865
#1, 2 - N/S

Blood AGAR
Drop 1 - Yeast

46

E

Department of Avian Diseases

Date 8-I-71 Accession No. 17983
 From Bert Weiner via G. Barthel
 Address EDEN, N.Y.
 Breed N&N No. 2 Age 5 wks
 Other Material Weiner Hatching
4600 73% PROD. Bressler Breeder E.

PM1 - good flesh - mottled liver; flaccid
ova

PM2 - good flesh; ovary functioning

Diagnosis No diagnosis

Reported. Date Summary 1-28 By SN

Blood Samp
#1, 2

5000
Int 1+2 -
1 MS G

B60
1 - Neg.
2 - Sus.

✓

Pullorum

PPT	17984-3	—
1+	4	—
	5	—

Department of Avian Diseases

Date 11 - I - 71 Accession No. 17984
 From Robert L. Anderson via Jack McClung
 Address Pavilion, N.Y. brother-in-law
 Breed Kennel 139 No. 5 (20) Age 10 wks
 Other Material Marshall's Hatchery - Ithaca, N.Y.
/19,000 Vaccinated @ 1 day for Marek's (not blood) - also
vaccinated for Bronchitis in H₂O.

CAGES

PM-1. V. thin. rt. hock enlarged - Tumor ovary
 PM-2. V. thin. Dehydrated
 PM-3. - Same - thin - Vagus nerves enlarged
 PM-4. - Thin - hocks enlarged
 PM-5 - V. thin. Rt hock enlarged - large tumor kidney

Diagnosis Neuralgia Lymphoma, Staphylococcal

Reported. Date letter 3/1/71 By [Signature]

Cult blood agar. joints 1 Staph
4 Staph
5 No growth

Nerves #3 + Kidney tumor #5
in formalin.

Department of Avian Diseases

I

Date 11-1-71 Accession No. 17985
 From John Fenton via John C
 Address Main Rd Corfu
 Breed Kimber No. 2 Age 32 wks
 Other Material @ 20 wks
850 60% 20% off CAGES
Produced

PM-1 - Fair flesh - mucous trachea, air sac membranes cloudy - ovary functioning - oviduct ova.

PM-2 Thin - tumor pectoral muscle - severe air sac inf - caseous exudate -

Diagnosis Hepatitis, Visc Lympho, Respir
 Reported. Date Oct 1 to Christian By Dr

Cult - Blood agar - Bacterial fluid, 1. 100% BCB 1. Positive
 2. 100% BCB 2. Positive

Trachea

Pullorum

1 ⁺	17986-1	2 ⁺
PAH	2	2 ⁺

Genesee

Department of Avian Diseases

II

Date 12-I-71 Accession No. 17986
From John Fentoni via Jim C
Address Main St. Cortu, N.Y.
Breed Kimber No. 2 Age 10mo
Other Material @ 20wks
850 50% prod. CAGES

PM-1 Good flesh - ovary functioning, slight thickening
air sac membranes

PM-2 Good flesh - ovary functioning, slight thickening
air sac membranes

Diagnosis Hepatitis

Reported. Date Anal to Christensen By SL

BGB

1- Positive
2- Positive

By 230 of 1000 Fries, 10-14 days ✓

Puller

1+	17987-1	2+
7+	2	2+
7+	3	3+
1+	4	2+

Department of Avian Diseases

Date 1-I-71 Accession No. 17987
 From John Fentoni via John
 Address Main St Corfu
 Breed Kimber No. 4 Age 20 mo.
 Other Material @ 20 wks
200 CAGES 40% down 20% - prod

PM-1 - Fair flesh - completing molt - mucous trachea
 ova beginning to develop. Truncus intestine
 PM-2 Fair flesh - mucous trachea, ovary functioning
 Hematoxylin liver, sl clouding air sac membrane
 PM-3 Fair flesh - iritis - ovary functioning
 slight clouding air sac membranes
 PM-4 Fair flesh - molting - mucous trachea
 Diagnosis Hepatitis, Resp inf.
 Reported. Date oral & Christianse By SL

666

- 1 - SUSPICIOUS
- 2 - POSITIVE
- 3 - POSITIVE
- 4 - POSITIVE



Brooder Barn

MONROE

Department of Avian Diseases

SEE 17955

Date 11-21-21 Accession No. 17988

From Summit Ridge via J. Christiansen

Address Hilton, N.Y. - Hamilton 964-3358

Breed H & N No. 2 Age 29 wks

Other Material Weidner @ 20 wks (Pox vac) GROWN IN CAGES

2800 70% produce - low @ 24 wks 1 CAGES 10 days - Terramycin ended Jan. 7.

PM1 - Lt. wbt. iritis; liver, spleen, Kidney, ovary & proventriculus enlarged with lymphoid tumors

PM2 - fair flesh; ova developing

Diagnosis Ocular + Visc. Lympho.

Reported. Date 1/14/71 By [Signature]

Blood Sample

BGG

+ 1 & 2
white green

1 - ~~P~~ Suspicious
2 - Suspicious

Pullorum

1+	17989-1	-
	2	-
PR.	3	-

old Barn
2nd floor

MONROE

Department of Avian Diseases

Date 11-I-71 Accession No. 17989

From Summit Ridge via J. Christiansen

Address Hilton

Breed H & N No. 3 Age 10 mos.

Other Material Weiner @ 30 wks Aug 20 21 1970
6/10 days 24/CAGE 75% Rawley
3600 prod. (Grewer)

PM1 - fair flesh; mahogany colored liver; ovary
functioning; ascarids - 5

PM2 - good flesh; molting; air sac membranes -
cloudy

PM3 - good flesh; ovary functioning; mottled
liver; ascarids 5+

Diagnosis Ascariasis, Hepatitis

Reported. Date Oral tel 1/14/71 By SL

Blood Samp
#1, 2, 3

B.G.
1 - Positive
2 - Positive
3 - Negative

Rx 500mg Furazolidone

LB[#] 1 green-18A

Department of Avian Diseases

568 17963

Date 12-T-71 Accession No. 17990
From Weiner Farms via G Barthel
Address North Collins
Breed H & D No. 4 (2D) Age 52 wks
Other Material

PMID - fair flesh; mottled liver; flaccid ova;
peritonitis

PMAD - fair flesh; old necrotic areas - liver;
some adhesions liver to abdominal wall;
lungs partially congest

Diagnosis Steph inf; (Hepatitis)

Reported. Date Summary 1-28 By H₃

Blood A

LIVERS 1D -

2D -

Steph
Steph



LB # 2.

Department of Avian Diseases

512 17948

Date..... 12-I-71..... Accession No..... 17991
From WEIDNER Farms..... via G. Barthel
Address North Collins.....
Breed H&N..... No. 4(2D) Age 92 wks
Other Material.....

PM1D - good flesh; liver enlarged - yellow;
large hematocyst; large amount abdominal fat;
ovary functioning.

PM2D - good flesh; liver enlarged - yellow; large
hematocyst; large amount abdominal fat;
ovary functioning; long bones thickened.

PM3 - Fair flesh; completing molt; ovary
functioning.

PM4 - good flesh; toxic ova; peritonitis.

Diagnosis Fatty liver syndrome, Staph inf.

Reported. Date Summary 1-28 By [Signature]

Flood A
livers 10 Staph
20 - normal slits
3 - large
4 - large

Dean Smith
3 # 10

✓

LB #3 ink - large battery

E

Department of Avian Diseases

SEE 17964

Date.....12-I-71.....Accession No.....17992
From.....WEIDNER Farms.....via B. Barthel
Address.....North Collins.....
Breed.....H&N.....No. 2/(2D) Age 78 wks 4 days
Other Material.....

Pm10 - fracture ^{lt. wht.} rite tibia; dehydrated; urates.
viscera

Pm20 - lt. wht.; silky feathers; liver enlarged

Pm3 - 2/18/71 Molted

Diagnosis Injury (Fracture), Vis. Gout, Vis. Lymph

Reported. Date Summary 1-28 By SN

~~Blood Done~~
Liver 10 Magnified
20 Magnified

✓ ②

LB # 4 white - large battery

E

Department of Avian Diseases

LEE 17965

Date 12-I-71 Accession No. 17993
From WEIDNER Farms via G. Barthel
Address North Collins
Breed H&N No. 4(20) Age 63wks 3days
Other Material Weidner Hatchery

PM10 - Dehydrated; lt. wht.; long bones
thickened

PM10^{est} fair flesh; mottled liver; ovary
functioning; left leg caught in wire

PM3 - Dest. 15-I-71 - molting

Diagnosis Osteoporosis, Injury

Reported. Date Summary 1-28

By

In

Flood AGAR

LIVER 1D No growth
2D No growth

✓

E

4A

Department of Avian Diseases

SEE 17982

Date 12-I-71 Accession No. 17994
 From Bert Weidner U. G. Barthel
 Address EDEN, N.Y.
 Breed H & N No. 4D Age 36wks & 4 days
 Other Material WEIDNER Hatchery
4-6 DAY 85%
5800 PRODUC. Bressler Breeder E.

PM1D - U. thin; Liver spleen Kidney enlarged
 tumors ovary & lungs

PM2D U. thin vagus nerves liver spleen
 Kidney ovary & proventriculus enlarged

PM3D Fair flesh; pickout; ovary functioning

PM4D - Fair flesh; pickout; ovary functioning
 Long bones thickened

Diagnosis Neural & Visc Lympho, Pickout

Reported. Date Summary 1-28 By fn

- PM6 - U. thin severely debeked; catarrhal enteritis
- PM7 - U. thin; severely debeked; catarrhal enteritis; gizzard empty
- PM8 - U. thin; severely debeked; gizzard empty
- PM9 - U. thin; severely debeked; foot pad enlarged - yellow caseous exudate; gizzard empty
- PM10 - thin; severely debeked; gizzard empty
- PM11 - thin; small unabsorbed yolk; diffuse catarrhal enteritis
- PM12 - thin; foamy exudate thoracic air sac membrane - small tumor - proventriculus
- B300 → PM13 - lame; lt. wht.; vagus nerves enlarged & sciatic nerves proventriculus enlarged
- PM14 - U. thin; proventriculus & sciatic nerves enlarged

Bellocum

1+	17995-5	-
	6	-
	7	-
	13	-
	14	-

Wyoming

Department of Avian Diseases

17973

Date 12-2-71 Accession No. 17995

From Elliot DODGE

Address 2040 Creek Rd. Attica 535-7502

Breed Babcock → ^{Q 300} Q 305 No. 14 (4D) Age 13 wks.

Other Material Babcock @ 1 day

^{18 - Today} 3,500 Bronch 4 days 4 wks AGWNY CAGE Grow no med.
1st floor - 9D 9 culls (1st 50 H) - return side

PM12 - U. thin; severely Debeaked caseous unabsorbed yolk abdominal cavity; slight air sac infection

PM20 - A thin; hocks enlarged + yellow exudate;

PM20 - thin; severely debeaked foamy exudate thoracic air sac membranes

PM40 - U. thin; severely Debeaked

PM5 - H. w. h. ; Liver & spleen somewhat enlarged

Diagnosis Emaciation, severe debeaking, Neutrophils, Staphylococcus

Reported. Date Dec By

1000 Samp 5 → 7 3214 SAGE Yolk 12 - NSC Int. 5-7 - NSC

Blood A Liver 5 - Hemolytic defect.

Proventriculus, v. sac & sciatic nerves #13; Liver spleen, Kidney ovaries, sciatic nerves, Proventriculus #12

E

Department of Avian Diseases

Date 13-I-71 Accession No. 17996
From Lavern Buckley
Address Lenox Rd Collins S32-2028
Breed Babcock B 300 No. 3 Age 70 wks
Other Material Babcock @ 1 Day flour grown
65% production 21/cage Agway Conc-18%
Peaked @ 92% - Soft shelled eggs 20 lbs line

PM1 ^{isitis} good flesh; glands - esophagus enlarged
ppt. hemorrhages liver; flaccid ova;
catarrhal enteritis

PM2 - molting; fair flesh; catarrhal enteritis

PM3 - molting; fair flesh; ppt. hemorrhages - liver;
lymphoid tumor - kidney; catarrhal enteritis

Diagnosis Antemineris A. Ocular & Visc Lymph. Hepatitis

Reported. Date

Paul tel 1/21/71

By

[Signature]

Food Samp

1 → 3

RGB

- 1 - Positive
- 2 - Negative
- 3 - Negative

R/ check Antemineris

CATTARAUGUS

Department of Avian Diseases

SEE 17962

Date 14-I-71 Accession No. 17997

From Walter Makowski via C. Parthel

Address Freedom, N.Y.

Breed H&N No. 6(22) Age 3 wks 4 wks (marked)

Other Material Weimer Hatchery

1732/21,873 cases marks Starter

lameness - caught in wire - overall good

PM1 ^{3 wks} Dest. - perosis; internal organs negative

PM2 ^{3 wks} Dest. - internal organs negative (subcutaneous edema-head)

PM3 ^{3 wks} - internal organs negative

PM4 ^{4 wks} - internal organs negative

PM5 ^{4 wks} - internal organs negative

PM6 - internal organs negative

Diagnosis ^{(i) 3 wks} Perosis

Reported. Date Summary 1-28 By Sn

ALLEGANY

Department of Avian Diseases

17929

Date 12-1-71 Accession No. 17998

From Ronald Wilson via G Barthel

Address Fillmore, N.Y.

Breed HND No. 27 Age 14 wks

Other Material Weidner Hatchery

28,000 10/cage Bronch 8 wks new 13 wks Grover II
2165 NF-180

PMID - dehydrated ; thin ; considerable post mortem change

GM20 - dehydrated ; thin ; internal organs negative perosis ; caught in wire

Diagnosis Perosis, Dehydration

Reported. Date Summary 1-28 By Sn



E

Department of Avian Diseases

Date 11-I-71 Accession No. 17999From via Dr. V.L. Boldt

Address

Breed PIGEON ♂ No. 1D Age

Other Material

PM - subcutaneous hemorrhage neck
region : micro exam intestine → negative

Diagnosis InjuryReported. Date Dr. V.L. Boldt By Sm

E/OD AGAR
LIVER -
HEART -

SBGS
L & H -
INT. -

Department of Avian Diseases

Date 15-I-71 Accession No. 18000
From JOSEPH DiPizio 684-6547
Address 266 N. Bryant St. Depew
Breed Rabbits No. Age

Other Material raised
20-30 day (Depew feed garden) Rabbit Pellets
pure olive oil put in ears.

mites demonstrated

Diagnosis Ear mites - Psoroptes cuniculi

Reported. Date Anal. By Sn

OK - Only preparation with
pesticide - from veterinarian

B300 - 1st Floor

PM7 - Lt. wht.; hocks ENLARGED; STERNAL bursitis; lymphoid enlargement; proventriculus; spleen somewhat enlarged

PM8 - thin; hocks enlarged; erosion gizzard at junction of proventriculus

PM9 - thin; hocks enlarged

B305 - 1st Floor

PM10 - thin; INTERNAL ORGANS NEGATIVE

PM11 - thin; INTERNAL ORGANS NEGATIVE

PM12 - thin; INTERNAL ORGANS NEGATIVE

PM13 - thin; INTERNAL ORGANS NEGATIVE

PM14 - thin; hemorrhage muscles - left leg (bruise)
INTERNAL ORGANS NEGATIVE

TAPE - 1st Floor
 3 NARROW - B 300
 5 WIDE B 305
 6 NoTAPe B 300
 2nd floor

Wyoming

Department of Avian Diseases

17995

Date 18-I-71 Accession No. 18001

From Elliot DODGE

Address 2040 CREEK RD. ATTICA, N.Y. 535-7502

Breed Babcock B 300 No. 14 Age 14wk.

Other Material Babcock @ 1 DAY
 550 1wk. (60 culls) Bronch, base
 31,500 CAGES New 1 month. NEWAY CAGE GROW
 no med.

2nd 1000

- PM1 - thin; hocks enlarged; sternal bursitis
- PM2 - thin; hocks enlarged; sternal bursitis
- PM3 - thin; hocks enlarged
- PM4 - thin; hocks enlarged
- PM5 - thin; Left hock enlarged
- PM6 - thin; left hock enlarged; sternal bursitis

* - Most birds severely debarked

Diagnosis Staph infection, viral lymphog. injury

Reported. Date Oral By

blood A
 2nd floor B 300
 socks - 1 - Staph
 2 - Staph
 3 - No growths
 4 - No growths
 LIVERS - 1 - Staph
 2 - Staph
 3 - No growths
 4 - No growths
 7 - Staph - hemolytic
 8 - Staph
 9 - Staph

LIVERS 10 No growth
 11 Staph - hemolytic
 12 Staph - hemolytic
 13 No growths
 14 No growths
 Best Tel to Noel Cochrane
 200 grams Fungicide
 for 7-10 days ✓

LB #1

Department of Avian Diseases

17990

Date 20 - I - 71 Accession No. 18002
 From WEIDNER FARMS via C. Barthel
 Address North Collins
 Breed H&N No. 4(20) Age 53 wks

Other Material WEIDNER Hatchery

Production drop last 3 days

PM1 - lt wht; mottled liver; flaccid ova

PM2 - good flesh; liver enlarged; old hemoblasts
& fresh hematomas; ovary functioning ^{Long bones} _{thickened}

PM3 - pale comb; fair flesh; ovary functioning

PM4 - fair flesh; tumors pectoral muscle;
ovary functioning - few flaccid ova

Diagnosis Vire lympho, Staph inf, Hepatitis

Reported. Date Summary 1/28 By Dr.

Stomach
 Liver 1 - blech
 Heart 1 - blech
 Liver 2 - Few Hemolytic
 Heart 2 - Few Hemolytic

Liver 3 - No growth
 4 - No growth

EGG
 #3 - Pos.
 #4 - Pos.

✓

LB 72

E

Department of Avian Diseases

1799B

Date 20-T-71 Accession No. 80081
 From WEIDNER Via C. Barthel
 Address N Collins, N.Y.
 Breed HAN No. 4(2D) Age 64wks 4days

Other Material Weidner Hatchery

Production DROP last 3 days NIPINATED NOW

PM1 - thin dehydrated lymphoid tumors
 omentum

PM2 - 1st wht. ribs soft sternum pliable;
 necrotic areas liver; spleen enlarged &
 mottled

PM3 - 1st wht. mottled liver; ovary functioning

PM4 - fair flesh; ovary functioning; cecal
 enteritis

Diagnosis Visc lympho, Osteoporosis, step setting up

Reported. Date Summary 1/28 By Dr. 286R

Good Samp 3+4

Blood A
 Liver 1D
 Heart 2D
 Liver 2D
 Heart 2D
 small blood
 small
 Nipinates
 nigrauts

LIVER 3 step
 4 step -

3 - NEG.
 4 - NEG.

Department of Avian Diseases

Date 20-I-71 Accession No. 18004
 From John ROGERS 693-8791
 Address 2303 TOWNLINE RD. N. TONAWANDA
 Breed Starcross Shauers No. SD Age 6 mos
~~Maerren Sex Link~~ 14 mos

Other Material Kreher's @ 20 wks
~~to~~ 550 SAWDUST 50% Thiel's Mash

floor produce was bifurcated 100 keel
Some lameness NE-180 2 lbs/T

PM1 dest - U. thin; vagus nerves enlarged; tumors
ovary & proventriculus; slight diffuse enteritis

PM2 dest - U. thin; liver, spleen, kidney & proventriculus
enlarged; lymphoid tumors

PM3 D U. thin; lymphoid tumors ovary & omentum

PM4 D Lt. wgt; liver & spleen enlarged; flaccid

ova Proventriculus enlarged
PM5 D - U. thin; vagus nerves, spleen, ovary &

Diagnosis Neural + Visc Lymph

Reported. Date Oral By Sn

Department of Avian Diseases

Date 20-I-71 Accession No. 18005

From John Rogers 693-8591

Address 7303 Townline Rd. N. Tonawanda

Breed Warren Sex Link No. 2D Age 6-14 mos

Other Material Kreher's @ 20% K's

35 600 floor sawdust 60% product Thiel's Mash
Bronch 2 lbs/T - NF-180
New UACC

PM10 - N. thin; lymphoid tumors - liver, intestine
& proventriculus; slight diffuse enteritis
oocysts E. acerulina

PM2D - N. thin; vagus & sciatic nerves
enlarged; diffuse enteritis - capillaria
worm demonstrated

Diagnosis Neural & Visc Lympho, E. acerulina Capillaria

Reported. Date Oral By [Signature]

R/ Extra V.A.

Department of Avian Diseases

Date 25-I-71 Accession No. 18006
From HOWARD LIEDER NT 3-3309
Address 201 PEPPERMINT RD - LANCASTER
Breed Rabbit No. 1 Age
Other Material

Caseous exudate - ears
mites (dead) demonstrated

Diagnosis Ear mites - *Oropsites caniculi*
Reported. Date oral By Ln

Department of Avian Diseases

Date 25-T-71 Accession No. 18007

From Mrs Daniel Baswarth

Address 4789 Seneca St. W. Seneca 674-2137

Breed Silver spangled Hamburg No. 2 Age 1½ yrs

Other Material

125 - mixed breeds -

♂ - Comb + wattles black - necrotic - frozen
lice

♀ - Scaled legs - lice

Diagnosis Lice, Knemidocoptes mutans, Frozen comb, wattle

Reported. Date Real By Sn

By Trent
lice
+ scaled legs ✓

PMS - thin; VAGUS & SCIATIC NERVES ENLARGED
MICRO EXAM - INTESTINE NEGATIVE

B Bldg
Top

Chautauque

Department of Avian Diseases

SEE 17958

Date 29-I-71 Accession No. 18008
From HENRY WALDORF via G. Barthel
Address Temple Rd Dunkirk
Breed H & N No. 5(2D) Age 25 Wks
Other Material WEIDNER'S @ 1 Day
1400 ^{high} SAWDUST GROWER II
4 floor

PM1D - VERY thin; VAGUS NERVES, LIVER, SPLEEN
KIDNEY, OVARY & PROVENTRICULUS ENLARGED

PM2D - thin, LIVER, SPLEEN & KIDNEY GREATLY ENLARGED

PM3 - VERY thin; VAGUS NERVES; SPLEEN, KIDNEY
OVARY & PROVENTRICULUS ENLARGED; tumors
LIVER & intestine

PM4 - V. thin; VAGUS NERVES & PROVENTRICULUS ENLARGED;
tumors intestine; oocysts mixed

Diagnosis Neural + Visc Lympho, Int Cocci mixed

Reported. Date Summary 2/15/71 By LS ✓

Rx Treat for Cocci Ampul
& Continue Cocci treated for 3 wks
after moulting

LB 1

E

Department of Avian Diseases

14990

Date 2-II-71 Accession No. 18009
 From WEIDNER FARMS VIA GEORGE BARTHEL
 Address NORTH COLLINS, NEW YORK
 Breed HEN No. 2D Age 55wks
 Other Material

mid flesh; Ribs soft - Terramycin-fed
 sternum pliable;
OVARY functioning

PM2D Lt wgt; Liver & Kidney somewhat
 enlarged; small tumors - liver

Diagnosis Osteoporosis (CLF), Visc Lympho, Staph inf.

Reported. Date

Summary 2/15/71

By

Sn
2

Blood A

Liver 1 - no growth
 Heart 1 - no growth
 Liver 2 - staph
 Heart 2 - staph



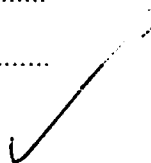

E

B²

Department of Avian Diseases

17991

Date 2-II-71 Accession No. 18010
From WEIDNER FARMS VIA G. BARTHEL
Address NORTH COLLINS, N.Y.
Breed H & N No. 2D Age 95 wks
Other Material

LB1-DEST - fair flesh; Kidneys enlarged - full
of urates; urates covering viscera

LB2D good flesh; Ovary functioning
tumors omentum

Diagnosis Tumor (not classified) Visceral gout, Septic inf, Externosis

Reported. Date Summary 2/15/71 By Sn

Blood A

LIVER 1 - no growth
HEART 1 - mild Septic & Hemolytic
LIVER 2 - no growth
HEART 2 - no growth



LB 3

Department of Avian Diseases

17992

Date 2-II-71

Accession No. 18011

From WEIDNER FARMS

VIA G. BARTHEL

Address North Collins

Breed H & N

No. 2 D Age 83wks 4da

Other Material

NF-180

PMID fair flesh; hematoma right hock-rupture
 LIVER somewhat enlarged; flaccid ova
 Long bones thickened

PM2D - good flesh; large amount of abdominal
 fat; Liver yellow w/ ruptured hemato-cysts;
 Ovary functioning

Diagnosis Hematoma, Osteopetrosis, Fatty liver syndrome

Reported. Date Summary 3/4/71 By

BLOOD AGAR

LIVER 1 - no growth
 HEART 1 - " "
 LIVER 2 - no growth
 HEART 2 - " "

LB #A

Department of Avian Diseases

SEE 17993

Date..... 2-II-71..... Accession No. 18012
From..... WEIDNER FARMS..... VIA G. BARTHEL
Address..... North Collins, N.Y.
Breed..... HEN..... No. 2D..... Age 67 wks 3 days
Other Material.....

NF-180

PM1 Dest - VERY thin; KIDNEYS ENLARGED; tumors
omentum

PM2D - fair flesh; hemato cyst liver; molting

Diagnosis Tumor (not classified) Staph inf.

Reported. Date Summary 2/15/71 By

Blood AGAR

LIVER 1 - No growth

HEART 1 - " "

LIVER 2 - No growth

HEART 2 - Staph

PM5dest thin; dehydrated; mucosa rough anterior $\frac{2}{3}$
micro exam negative

PM6dest thin; diffuse enteritis

PM7dest thin; diffuse enteritis

Stauben

Department of Avian Diseases

Date 2-II-71 Accession No. 18013

From John Hartford (Bernard Jones) via Rich Ghor

Address Ulster, Pa. (Cohocton)

Breed De Kalb 161 No. 7D Age 10 wks

Other Material Ghor Hatchery (Hartford Grower)

4000 13 0 AGES bronch Neurop Hu Purina med now

OVER ALL Flock GOOD (800 pile up)

PM1 fair flesh; heads crushed; internal organs negative

PM2 fair flesh; heads crushed; internal organs negative

PM3 dest - Lt wht; pale beak & shanks; d. ffuse enteritis micro exam

PM4 dest - thin pale beak & shanks enteritis mucousa rough middle 1/3; micro exam

Diagnosis Injury, Enteritis (not identified)

Reported. Date Summary 3-5-71 By SR

anal to Hls Dec 7 2/11/71

S BGS
Int 3,4,5
N.S.G.

✓

Allegany

Department of Avian Diseases

17998

Date 3-II-71 Accession No. 18014

From Ronald Wilson VIA C. Barthel

Address FILLMORE, N.Y.

Breed H & N No. 4D³⁸ Age 17 wks

Other Material WEIDNER HATCHERY

28,000 Brook, 8 wks GROWER II new 13 wks 17 wks next load

respiratory trouble - bottom floor worse

Top 8/8 PM1 dest. fair flesh (air sacs clear) post mortem
change - Int.

PM2 dest. fair flesh (air sacs clear) post mortem
change - Int.

PM3 ♂ dest. fair flesh (air sacs clear) internal
organs

PM4 ♀ dest. - fair flesh (air sac membranes clear)

Diagnosis No diagnosis

Reported. Date Summary 2/15/71 By [Signature]



CATHARAGUS

Department of Avian Diseases

17997

Date 3-II-71 Accession No. 18015
 From Walter Makowski via G. Parthel
 Address Freedom
 Breed H & N No. 2 D[♀] Age 7 wks⁺
 Other Material Weidner Hatchery
21,000 CAGES time to new varc next wk Grower I
Check marks

Im10[♂] fair flesh; internal organs negative

Im20[♀] Lt. wht.; toes hyperemic (injured or frozen)

Diagnosis

No Diagnosis

Reported.

Date

Summary 2/15

By



Wyoming

Department of Avian Diseases

17980

Date 4-II-71 Accession No. 18016

From Charles Rowley via G. B.

Address Castile

Breed H & N No. 30 Age 11 wks

Other Material WEIDNER
5200 floor shavings Bronch New puts Grower I signature
MARKS

PM10 - lt. wht.; pale beak & shanks; air sac
membranes thickened; micro exam negative
PM20 - fair flesh; lungs congested
PM30 - fair flesh; internal organs negative

Diagnosis Resp Inf.

Reported. Date Summary 2/15 By Ln

Wyoming

Department of Avian Diseases

Date 4-II-71 Accession No. 18017
From Donald Longhini via G. Barthel
Address Warsaw, N.Y.
Breed H&N No. 2D Age 60 or 30 wks?
Other Material WEIDNER HATCHERY
high - more in younger 13,000 CAGES LAYER C next feed
NIACIN

PMID V. thin; air sac membranes cloudy
liver, spleen & kidney enlarged

PM20 - good flesh; 7 soft shelled eggs -
peritonitis; vent traumatized

Diagnosis Visc Lymphs, Internal layer (Peritonitis)
Reported. Date Summary 2/15 By Sn

Blood A.
Liver 2 - slough & coli
Heart 2 - few coli



tumors intestine diffuse enteritis

PM4D - thin vagus nerves liver kidney & ovary
enlarged: tumors omentum & heart

PM5D - Lt wht.; liver spleen & proventriculus enlarged
diffuse enteritis

PM6D - U. thin; tumors gizzard intestine & lungs

PM7D - thin; tumors - heart & lung

PM8 - Lt wht.; vagus nerves enlarged; left leg
caught in wire

PM9 - thin; VAGUS nerves enlarged; left leg
caught in wire

18018-8	1*
9	-

Allegany

Department of Avian Diseases

Date 4-II-71 Accession No. 18018
 From ALFRED AG Tech Via MR Blake
 Address Alfred, New York
 Breed Babcock B 300 No. 9 (6D) Age 20 wks

Other Material Babcock @ 1 Day grown on 100% floor
2500 old 1.1 liter shavings cases (6 wks) AGWAY N. CASHMAKER
quite a few - leg paralysis 25-30 2 wks Bronch 3x - H₂O
new 16 wks

PM1D - Lt wht; vagus nerves enlarged; liver, spleen, kidney & ovary enlarged

PM2D - thin; vagus nerves; liver, spleen & proventriculus enlarged; tumors intestine Diffuse enteritis few oocysts; tumors leg muscle

PM3D - Lt wht; vagus nerves, liver, spleen, kidney, ovary & proventriculus enlarged; nodules - heart

Diagnosis Neural & Visc Lymphs; Int Cocci (mixed); Listeria inf

Reported. Date Cult 4/5/71

By SL

Blood Samp
#8 & #9

Blood A

#- 1D - lymph & hemolytic
2D - No growth
3D - " "
4D - " "
5D - " "
6D - hemolytic

Staph & Hemolytic
8 - No growth
9 - No growth

RT Tetracycline 200 mg
1 ton for 1-2 wks

Wyoming

Department of Avian Diseases

Date 4-II-71 Accession No. 18019
From Robert Suttell
Address JAVA VILLAGE 457-3873
Breed Peacock ♂ No. Age 4yrs
Other Material MILLER-SPRINGVILLE @ 3yrs
4 - 1 from straw pens whole corn & wheat
Purina Laying mash

Amid ♂ Some loss of weight; marked
diffuse catarrhal enteritis; mince
exam - negative crop mucosa rough

Diagnosis Mycosis

Reported. Date Oral to Mrs. Suttell - tel.

By

Blood A

Heart - No growth
Liver - No growth

SEGS

Rectum - NSG

Crop - NSG

SAB

Crop - yeast cells
Zut - yeast cells



1 not marked - Twisted neck - 10% 34-2 wks
marked - bottom 66-2 wks

Chautauqua

Department of Avian Diseases

Date S-II-71 Accession No. 18020

From Leo Roman via G. Barthel

Address Dunkirk

Breed #10 No. 40 Age 2 wks

Other Material Weidner Hatchery

100 15,000 + 8% SAWDUST floor max's @ 1 day Starter vibratur

PM1D Twisted neck; thymus glands hyperemic
(possible injury); internal organs negative

PM2D Small; dehydrated; liver enlarged
with hemorrhages - caseous unabsorbed yolk

PM3D Small; dehydrated; unabsorbed yolk

PM4D Small; dehydrated; unabsorbed yolk

Diagnosis Dehydration

Reported. Date Summary 2/15 By [Signature]

Elaoda
LIVERED -
YOLKED -

SBGS
LIVER - hist
YOLK - hist



CATTARAUGUS

Department of Avian Diseases

SEE 17957

Date 5-II-71 Accession No. 18021

From Larry Ross via G. Parthel

Address ~~Warrington~~ Perrysburg

Breed ~~H/N~~ No. 30 Age 10 wks

Other Material Weidner Hatchery

400 + 8% Floor SAWSAST Branch New York City

Brower Industries

PM10 - Lungs partially congested
PM20 - Fair flesh; internal organs negative
PM30 - Small; dehydrated; intestinal obstruction at junction with ceca

Diagnosis ⁽¹⁾ Intestinal obstruction

Reported. Date Summary 2/15 By 

Blood A
Heart 1 - No growth
2 - " "
3 - " "

Qm6 - U. thin Vagus Nerves enlarged; tumors - liver

Qm7 - thin; Vagus Nerves enlarged, tumors - liver & spleen

Qm8 - U. thin; Vagus Nerves enlarged, tumors - liver, spleen
Kidney, ovary, proventriculus, lungs & heart

Qm9 - fair flesh; back traumatized; flaccid ova;

18022-5	-
6	-
7	-
8	-
9	-

18

Department of Avian Diseases

18022

Date 8-II-71 Accession No. 18022
 From HARRY Klotzbach via Jim ChristianSEN
 Address RD 1 BASOM, N.Y.
 Breed BABCOCK No. 9(4D) Age 29 wks. 3 days

Other Material BABCOCK @ 1 DAY
 153 7700 8 CAGES Branch New UACC AGWAY LAY MIX home grown

80%+ produc. // Some respiratory trouble

PM1D - U. thin; Liver; spleen & kidney enlarged;

PM2D - U. thin VAGUS NERVES, Liver, spleen & kidney ENLARGED.

PM3D - U. thin; VAGUS NERVES ENLARGED.

PM4D - U. thin; VAGUS NERVES ENLARGED; large tumor Liver.

Pms Lt wht VAGUS NERVES ENLARGED; Lymphoid Tumors lungs & kidney; AIR SAC membranes cloudy

Diagnosis Neural + Visc Lymph

Reported. Date Summary 3-1-71 By Ln

Blood Samp
15 → 9

Blood A
HEART 5- Nagumth
6- " "
7- " "
8- " "
9- " "

PM6D - U. thin; LIVER & KIDNEY ENLARGED

PM7 - U. thin; Tumors - liver, spleen, ovary, omentum
& Bursa of Fabricius

PM8 - U. thin; Liver enlarged; lymphoid tumors

PM9 - U. thin; Liver enlarged lymphoid tumors
spleen & kidney

PM10 - U. thin Liver enlarged tumors Liver,
Spleen, Kidney & ovary

PM11D - U. thin; tumors Liver, spleen, & omentum

1*

12023-7	-
8	-
9	-
10	-

Department of Avian Diseases

Date 8-11-71 Accession No. 18023

From HARRY Klotzbach VIA JIM CHRISTIANSEN

Address RD 1 - BASOM, N.Y.

Breed Arbor Acres No. 11 (60) Age 24 wks 3 day

Other Material Arbor Acres @ 1 day
414/11 8/CAGES Branch new UACC Agway Laymix own grain
7700

Production good; slight resp; Lameness

PMID - Uthin; LIVER, spleen, kidney & ovary
ENLARGED

PM2D - Uthin; Liver, spleen & kidney enlarged

PM3D - fair flesh; ovary functioning; peritonitis;

PM4D - thin; LIVER, spleen & kidney ENLARGED;
flaccid ova

PM5D - fair flesh; LIVER & spleen ENLARGED - tumor kidney;
flaccid ova

Diagnosis Visc Lympho, Peritonitis

Reported. Date Summary 3-1-71 By Ln

Blood Samp
#7 → 10

Blood A
Heart 3 - coli
4 - no growth
5 - " "
6 - " "

Blood A
Hearts 7 - no growth
8 - no growth
9 - no growth
10 - no growth
11 - no growth

PM9D - unabsorbed yolk gizzard empty

PM10D - Dehydrated; gizzard empty

PM11D - Dehydrated; gizzard empty

PM12D - Dehydrated; gizzard empty

PM13D - Dehydrated; gizzard empty

PM14D - Dehydrated; gizzard empty

PM15 - thin; unabsorbed yolk; gizzard empty

PM16 - thin; gizzard empty

PM17→33 - toes injured

PM34→36 - Dehydrated

PM37→39 - thin; caseous unabsorbed yolk

B. Green

Yolk 33 -

NSC

38 -

NSC

39 -

NSC

cc-
W. Weydman

E

Department of Avian Diseases

Date 8-II-71 Accession No. 18024
From HARRY Klotzbach via Jim Christensen
Address RD 1 - BASOM
Breed Babcock 8305 No. 44 (37) Age 2 wks 3 days
Other Material Babcock Ithaca @ 1 day
³⁶₁₉ <sup>3/6 ^{125 today}
15,900 20 CAGES marek's AGWAY CAGE Chick
no med.</sup>

uneven - high mortality

- PM1D - INTERNAL organs negative toes injured
PM2D - INTERNAL organs negative
PM3D - INTERNAL organs negative
PM4D - TOES INJURED; internal organs negative
PM5D - TOES INJURED; internal organs negative
PM6D - TOES INJURED; internal organs negative
PM7D - dehydrated; gizzard empty
PM8D - caseous unabsorbed yolk; gizzard empty

Diagnosis Injury, dehydration

Reported. Date Summary 3-1-71 By SL

Green

YOLKS - 8D coli
9D coli +
15 coli +

SBGS

YOLKS 8D + 9D - NSG
YOLK 15 - NSG
YOLKS 37 + 39 - NSG

✓

17 ppt	18025 Pink	-
	White	-
	Yellow	-

* ALL OPHARDT'S birds ARE
revacc. every 4 mos IN L.A.

Rowell

Department of Avian Diseases

MONROE

Date 8-11-71 Accession No. 18025
From VERN Ophardt VIA J. CHRISTIANSEN
Address Lawrence Rd. Brockport
Breed SLAVERS No. 3 Age 38 wks 3 days

Other Material Kreher @ 20 wks ? GROWER
3% 1800 20/CAGES BRONCH NEW VACC ABWAY 18%
1/29 - 48%
2/5 - 65% - PROD. DROP

PM1 (white) fair flesh; neck molt; ovary functioning;
few flaccid ova

PM2 (YEL) good flesh; ovary functioning; catarrhal
enteritis;

PM3 (pink) fair flesh; ovary functioning; catarrhal
enteritis

Diagnosis Hepatitis

Reported. Date Summary 3/1/71 By SN

Bloods and

3
Pink, white,
yellow

20

1 - NEG.
2 - Ps.
3 - NEG.

8065
INT 1-3-
NSG

R/Furazolidone ✓

Pullorum

pplo

pp+	18026 Pink	1+	slightly fatty
1+	white	1+	" "
	GREEN	3+	
1+	RED	2+	" "

Row II

MONROE

Department of Avian Diseases

Date 8-II-71 Accession No. 18026
 From Verm Ophardt via J. Christiansen
 Address Lawrence Rd
 Breed Shavers No. 4 Age 1 yr. 8 mos

Other Material Kreher's @ 20 wks
 1/2 mo. 8/44 29 CAGES Bronch New UNCLAGWAY 18%
 1/22 45%
 2/17 15% PROD Drop

PM1 (pink) - good flesh; ribs soft, sternum pliable;
 ovary functioning; fibrous tumor - oviduct
PM2 (green) - good flesh; bare back; ova developing
 catarrhal enteritis
PM3 (white) - good flesh; ovary functioning; air sac
 membranes cloudy
PM4 (red) - good flesh; ovary functioning; few
 flaccid ova; catarrhal enteritis

Diagnosis Osteoporosis, Hepatitis, Resp Inf (HCO minimum)

Reported. Date Summary 3/1/71 By JS

Blood Sample
pink, green
ed, white
w clotting

BGG
 1 - NEG.
 2 - NEG.
 3 - Pos.
 4 - NEG.

SBGS
Int 124
- NSG

R/Furey lidow

✓

18027-Pink	-
YELLOW	-

Photo

Monroe

Department of Avian Diseases

Date 8-II-71 Accession No. 18027
From Vern Ophardt via J. Christiansen
Address LAWRENCE RD
Breed Babcock 300 No. 3 Age 16 mos ^{23 wks}

Other Material Babcock Ithaca @ 20 wks
^{1%} 1000 ^{73%} PRODUC ^{20/CAGE} Storch, New York ^{UAEC} AGWAY ^{18%}

GENERAL CHECK

fm (DIED IN BOX) - thin; tumors LIVER, spleen

Diagnosis Visc Lymphoma

Reported. Date Summary 3/1/71 By SL

Blood Samp
2+3

blood A
Heart 10 - mit High

✓

PM4 - Lt. wht.; hemorrhages pectoral muscle;
bone marrow ok

PM5 - Small; hemorrhages leg & pectoral
muscle; bone marrow pink; Diffuse
enteritis - micro exam negative

18028-3	--
4	-
5	-

CATTARAUGUS

Department of Avian Diseases

17916

Date 9-II-71 Accession No. 18028

From Birdfoot Acres (Ben Newison) VIA J. CHRISTIANSEN

Address Hinsdale, N.Y.

Breed Kimber 137 No. 5(2D) Age 8 wks

Other Material Marshall Bros. @ 1 Day

67 - 9 past wk. NO Vacc
4500 Bronch 2 wks
MARKS

Agway - AmProL+
Neomycin in H₂O - 60 days
ended 2/4

PM1D Lt. wht.; lungs congested; considerable post mortem change; feed in crop & gizzard

PM2D - Small; hemorrhage sternal bursa; hematomas liver; heart somewhat enlarged; considerable post mortem change intestine

PM3 - Lt wht.; diffuse enteritis; few hemorrhages pectoral muscle; bone marrow - okay micro exam negative

Diagnosis Hemorrhagic

Reported. Date Oral tel By Ln

Blood Samp
#3, 4, 5

SGGS
Int 3, 4, 5 -
NSG

Rf Molasses if necessary

& intestines; diffuse enteritis - few oocysts.

PM6 - Lt. wht.; ovary functioning, organs apparently normal

PM7 - Lt. wht.; VAGUS NERVES ENLARGED Tumors LIVER
SPLEEN, OVARY, proventriculus and intestine
Slight diffuse enteritis anterior 1/4; few oocysts

PM8 - thin; tumors liver, proventriculus & intestine
mucosa thickened; numerous oocysts E. acervulina

PM9 - thin; Air sac membranes cloudy; salpingitis

PM10 - thin; VAGUS NERVES ENLARGED; MUCOSA INTESTINE
thickened; oocysts mixed

18029-S	-
6	ppt
7	-
8	-
9	-
10	-

LIVINGSTON

Department of Avian Diseases

Date 9-II-71 Accession No. 18029

From Robert Pickard with UTA L Van Etten

Address Dannsville, N.Y. 987-5697

Breed Kimbers 134 No. Age 23 wks

Other Material Marshall's Hatchery - Ithaca @ 20 wks

252 14, 14.0 25% 34 4 / CAGE New 15 days 14 wks Purina Pro Lay 15% NF-180 @ 20 wks

Color isn't bright; some down; pick feed over

PM1D - thin; tumors liver, spleen, kidney, ovary, lungs & intestine

PM2D - thin; peritonitis

PM3D - U thin; kidney & proventriculus enlarged; tumors - lungs

PM4D - U thin; VAGUS NERVES ENLARGED; tumors - liver spleen kidney & lungs

PM5 - U thin; tumors LIVER, SPLEEN, PROVENTRICULUS

Diagnosis Normal + Visc Lymphs, Int Ceca (gross), Peritonitis + Salfingitis

Reported. Date Letter 1-III-71 By Sn

Good Sand 5, 6, 7, 8, 9, 10

Blood A
Heart 2D - Coli
Poult 2D - Coli
Heart 3D - No growth
4D - Coli
5 - No growth

#6 - No growth
7 - no growth
8 - no growth
9 - no growth
RV Treat for Coccid
Double Vnt A.
Increase vitamin to 15%.

Wyoming

Department of Avian Diseases

18016

Date 12-II-71

Accession No. 18030

From Charles Rowley

via G Barthel

Address Castile, N.Y.

Breed W & N

No. 21

Age 12 wks

Other Material WEIDNER

8/15/71 LUK

\$200

SHADINGS

FLOOR

Branch

New

markets

Bar

GROWER I

2165 NF-180

Since Monday 2/8

signature

PM1D - Thin; left leg injured - hock & toes;
gizzard empty

PM2D - Thin; lungs congested; enteritis posterior
1/2; micro exam negative

Diagnosis

Injury, smothered

Reported

Date

Summary 2/15

By

Ln

✓

#3 & 4 - Scabs → Face Traumatized

18031-1	—
2	—
3	—
4	—

Department of Avian Diseases

Date 12-II-71 Accession No. 18031

From Lawrence Beyer Old Lakeshore Rd W. Weyman

Address IRVING, N.Y.

Breed Babcock B 300 No. 4 Age 22 wks

Other Material Babcock Ithaca @ 20 wks Trumansburg, N.Y.

450 4 cages 45% Branch New York Riesdorf 17% Kraft formula no med.

PM1 - Lt. wht.; hocks enlarged; fluid exudate; hemorrhages; leg muscle; tumors pectoral muscle; liver, spleen, kidney & proventriculus enlarged; mucosa intestine thickened; micro exam neg

PM2 - thin; VAGUS NERVES ENLARGED; tumors liver & omentum

PM3 - U. thin; VAGUS NERVES ENLARGED; tumors OVARY

PM4 - U. thin; VAGUS NERVES ENLARGED; tumors OVARY & PROVENTRICULUS

Diagnosis Neural + visc. Lympho, Trauma (injury)

Reported. Date Letter 3-1-71 By Lu

Blood Sand
1 → 4
Blood A.
Hocks 1 - No growth
B - " "
Hearts 1 - No growth
2 - " "
3 - " "

LB 3

Department of Avian Diseases

18011

Date 16-II-71 Accession No. 18032
 From WEIDNER FARMS via G. Barthel
 Address North Collins, N.Y.
 Breed HEN No. 2D Age 85 wks

Other Material

Production drop every week

PMID - fair flesh; mottled liver; flaccid ova

PMID fair flesh; internal hemorrhage; caseous ova

Diagnosis

Stup inf. Internal hemorrhage

Reported

Date

Summary 3/2/71 By Szy

Yolk 2 - coli.

Blood A

Liver 1 - atrop
Heart 1 - no grossly
Liver 2 - " "
Heart 2 - " "

284

Department of Avian Diseases

18012

Date 16-II-71 Accession No. 18033
 From WEIDNER Farms WIA G. Barthel
 Address North Collins
 Breed A & N No. Age 69 wks & 3 days
 Other Material

Production Drop

PM1D - Lt. wt. : lymphoid tumors liver, spleen
Kidney, heart & omentum : enlarged " & "

PM2D - fair flesh : flaccid ova : peritonitis :

Diagnosis Visc Lymph Peritonitis

Reported. Date Summary 3-2-71 By Sy

Gross A
LIVER 1 - Nagrowth
HEART 1 - Nagrowth
LIVER 2 - Nagrowth
HEART 2 - Nagrowth

✓

CATHARANGUS

Department of Avian Diseases

18013-

Date 16-II-41 Accession No. 18034
From WATER MAKOWSKI via G. Barthel
Address Freedom
Breed A&N No. 2D Age 9 wks
Other Material WEIDNER Hatchery @ 1 day
21,000 CAGES new UACC GROWERS
Same lameness

PM10 - Lt. wht.; internal organs negative;
gizzard empty

PM20 Test - Lt. wht.; internal organs negative

Diagnosis

Negative

Reported. Date

Summary 3-2-41

By

[Signature]

Blood A

Heart 1 - No growth

2 - No growth

✓

Wyoming

Department of Avian Diseases

Date 16-II-71 Accession No. 18035
From Donald Longhini via G. Barthel
Address Warsaw, N.Y.
Breed W & N No. 20 Age 63 weeks
Other Material WELDER Hatchery
12-16 DAY 63%
13,000 CNGES prod. LAYER II
drop 5% production hatched two ago

PM10 thin; Liver enlarged; lymphoid
tumors Bursa of Fabricius, ovary, omentum
& Kidney

PM20 thin; liver, spleen & Kidney enlarged
tumors liver intestine lungs & heart

Diagnosis Visc Lympho Staphylococci
Reported. Date Summary 3-2-71 By TH
E

3 boxes A
Heart 1 - Staph
Liver 1 - no granules
Liver 2 - no granules
Heart 2 - no granules



Wyoming

Department of Avian Diseases

Date 16-11-70 Accession No. 18036
From William Wilson W.A. C. Barthel
Address North TOWN, N.Y.
Breed H&N No. 20 Age 59 wks
Other Material WEINER HATCHERY
11-11/70 54%
10,400 CAGES PROD. LAYER II

PMID - Dehydrated; fair flesh; ovary
functioning with flaccid ova

PMAD - fair flesh; flaccid ova

Diagnosis

Dehydration

Reported.

Date

Summary 3-2-71

By

Sh
2

3 bod A

heart 1 - no growth

heart 1 - " "

heart 2 - " "

heart 3 - " "

mp4 - thin ; pericarditis ; Perihepatitis ;
egg yolk Peritonitis ; miles ;
adhesions - intestines

18037-3	-
7	-

GENESSEE

Department of Avian Diseases

16639 - June 1968 Fowl Cholera

Date 16-II-71 Accession No. 18037
 From Ellsworth Norton Sr. via J. Christensen
 Address Elba, N.Y. 60% PROS 757-2238
 Breed Babcock B300 No. 4(20) Age 20 1/2 mos
 Other Material Babcock Ithaca @ 2 weeks
 6-8/68 DAY - last cul. 60% PROS own
680 - floor Agway comst grain

Pm10 - fair flesh; perihepatitis; ovary functioning
with flaccid ova; peritonitis; ascaris 10⁺

Pm20 - fair flesh; liver friable small foci
ovary functioning; egg yolk peritonitis
Ascaris 10⁺

Pm3 - good flesh; greenish red liver ovary
functioning; egg yolk peritonitis; Ascaris 20⁺
mites

Diagnosis N. F. mites; Ascarids; Pasteurellosis (Fowl Cholera)

Reported. Date Letter 3/1/71 By SL

Blood Samp
304

Blood
Liver 1 - Pasteurella
Heart 1 - Pasteurella
Peritoneum 1 - Pasteurella
Liver 2 - Pasteurella
Heart 2 - Pasteurella
Peritoneum 2 -

Liver 3
Heart 3
Perit 3
Liver 4
Heart 4 - Pasteurella
Perit 4 - Pasteurella

R - Past mites
Turkey ✓

cc Kreher's

GENESEE

Department of Avian Diseases

Date 16-II-71 Accession No. 718028
 From JOE LUPLOW U/a J. Christensen
 Address PEARL ST. BATAVIA
 Breed ARBOR ACRES No. 5(35) Age 9 wks 1 day
 Other Material Arbor Acres @ 1 day
~~27-7 DAYS~~ STAYS DRY + BIRD 16 days Agway Grower AMPROL OWS
~~9500~~ FLOOR SHAVINGS
Cull, pale, droopy birds

PM10 - fair flesh; mottled liver & spleen; Pacci

Liver; enteritis posterior 1/4 ulcers ceca

PM20 - thin; enteritis posterior 1/4

PM30 - thin; ulcers ceca

PM4 - thin; marked diffuse enteritis entire length

PM5 - thin; marked diffuse enteritis entire length

Diagnosis Ulcerative enteritis

Reported. Date Letter 3/1/71 By [Signature]

B. Green
Heart, Nagswatts
Liver " "

BGB
#1 - Nagswatts
Liver - Mif-Nagwatts
SGBS
#1 - NSB
Int 4 & 5 - NSB

SAB
Ints - NSB
Nagwatts
1/2 Turamycin
or Fungicide
or Neomycin

CATTARAUGUS

Department of Avian Diseases

See 17785

Date 18-II-71 Accession No. 18039
From Ronald Findlay via Bill Thompson for Findlay
Address RD1 Freedom, N.Y. 567-8613 or 567-8670
Breed Balboach 305 No. 2 (ID) Age 43 weeks
Other Material grown by J. Christensen
2463 / 16,800 Egg prod. 71.2% Purina feed

PM-10 - Thin - Vagus, liver, spleen, kidney, ovary +
proventriculus enlarged - w/ lymphoid tumors

PM-2 - Pale comb, fair flesh - liver somewhat enlarged & mottled,
slight catarrhal enteritis - air sacs clear
ovary functioning

Diagnosis Neural & Visc Lympho, Hepatitis

Reported. Date Letter 3/1/71 By [Signature]

BBB
2 - Positive

✓

CATTARAUGUS

Department of Avian Diseases

See 18034

Date 18-II-71

Accession No. 18040

From Walter Makowski

via George Barthel

Address Freedom, N.Y.

Breed H+N.

No. 2

Age 9 wks+

Other Material

Destroyed 24-II-71

PM1 - thin; curled toes; hocks enlarged
with yellow exudate

PM2. Lt. wht.; nervous symptoms; slight
tremor-head; thymus gland hyperemic

Diagnosis

Sty¹ arthritis

Reported. Date

Summary 3-2-71 By

Sen
E

Blood Agar

Hocks - Rt 1 - Staph

Left 1 - Staph



CATTARAUGUS

Department of Avian Diseases

Date 19-II-71 Accession No. 18041

From Larry Ross VIA G. Barthel

Address VERRYS VARTS burg

Breed H & N No. 20 Age 12 wks

Other Material WEIDNER Hatcher? @ 1 day

3 DAY H200 floor SAWDUST Bronch New 8 wks Crocker I. niorate Marek

Little respiratory symptoms

PM10 - Thin; soiled vent feathers; Diffuse

enteritis; micro exam negative

PM20 - Thin; soiled vent feathers; Diffuse

enteritis; micro exam negative

Diagnosis Enteritis (not identified)

Reported. Date Summary 3-2-71 By LS

Blood A

Heart 1 - no growths
2 - no growths

SOGS
Int 1 & 2 -



Chautauqua

Department of Avian Diseases

Date 19-II-71 Accession No. -18042

From Leo Roman via G. Parthel

Address Dunkirk, N.Y.

Breed H&N No. 20 Age 4wks

Other Material Weidner Hatcher

15,000 Floor BAWDUST MARKS VACC STARTER NIDRATUR

PMID - fair flesh; trampled; lungs partially congested

~~PMID~~

PMID - fair flesh; lungs congested

Diagnosis

Smothered

Reported.

Date

Summary 3-2-71 By

[Signature]

✓

- PM5D - F flesh; liver, spleen, ovary, proventriculus & kidney enlarged;
- PM6D - thin; Vagus nerves enlarged; tumors pectoral muscle & liver, spleen, kidney & heart & intestine
- PM7D - Lt. wht.; Vagus nerves, Liver, spleen, kidney & ovary enlarged; tumors - heart
- PM8D - U. thin; dehydrated, Vagus nerves enlarged
- PM9D - U. thin; Vagus nerves enlarged, tumors heart
- PM10D - U. thin; dehydrated; tumors lungs
- PM11D - U. thin; liver, spleen & kidney enlarged; tumors heart
- PM12 - Lt wht.; Vagus nerves enlarged
- PM13 - U. thin; Vagus nerves enlarged; tumors liver & spleen & intestine
- PM14 - U. thin; Vagus nerves enlarged; tumors ovary, heart & diffuse enteritis with wh. streaks omentum. numerous oocysts
- PM15 - U. thin; tumors liver & heart; sciatic nerves enlarged
- PM16 - U. thin; Vagus nerves enlarged; lymphoid tumors liver. Cecal contents bloody mucosa hyperemic; micro exam neg.
- PM17 - U. thin; Vagus nerves enlarged; tumors intestine;
- PM18 - U. thin; Vagus nerves enlarged; tumors spleen, ovary, proventriculus & intestine. Diffuse enteritis oocysts
- PM19 - U. thin Vagus nerves enlarged
- PM20 - thin sciatic nerves enlarged tumors proventriculus, ovary & heart

18049-12	-
13	-
14	-
15	-
16	-
17	-

Hearts 17 - Nagasaki
 18 - " "
 19 - " "
 20 - " "

Blood Sample
 #12, 15, 16, 17

ALLEGANY

Department of Avian Diseases

SEE 18018

Date 19-II-71

Accession No. 18043

From ALFRED STATE COLLEGE

U/A J. NERMAN
G. BLAKELOCK

Address ALFRED, N.Y.

Breed Babcock 8 300 No. 20 (110) Age 22 wks 3 days

Other Material Babcock 11000 @ 1 day

134 / 19 days

2360

Agway minuteman (24)
2/10 → 2/18
Agway Sentinel (14)
2/19 → JUNE

PM1D - 0 thin; VAGUS nerves enlarged; liver spleen
Kidney & ovary enlarged Tumors - heart

PM2D - 0 thin; VAGUS nerves enlarged; Tumors liver
spleen Kidney ovary & proventriculus intestine

PM3D - 0 thin; VAGUS nerves enlarged; Tumors liver
spleen proventriculus & heart

PM4D - f flesh; liver spleen Kidney & ovary enlarged;
tumors heart

Diagnosis Neural & Visc Lymphoma, Dist Cocci (mixed)

Reported. Date April 22/71

By

31003

HEARTS 1D - No growth
2D - " "
3D - " "
4D - " "
5D - Coli

HEARTS 6D - No growth
7D - No growth
8D - No growth
9D - No growth
10D - No growth
11D - No growth

HEARTS 12 - No growth
13 - " "
14 - " "
15 - " "
16 - " "

Coli + Histomonas



Wyoming

Department of Avian Diseases

Date 22-II-71 Accession No. 18014

From DAVID SNYDER

Address Clinton St. Cowlesville 591-0231

Breed heavy white No. 10 Age

Other Material

8-10/1wk
15 8-10/day down to egg every other day; no cage Agway laying mash whole corn
dopey

PMO fair flesh; caseous exudate trachea;
air sac membranes cloudy; flaccid ova
ascaris

Diagnosis Ascaris, Fowl Pox

Reported. Date By

Flood A

liver - no growth
heart - no growth

Trachea Frozen



Wyoming

Department of Avian Diseases

Date 22-II-71 Accession No. 18045
From DAVID SPYDER
Address Clinton St. Cowlesville
Breed Pheasant No. 1 Age 1st yr broods
Other Material

1/5 CAGES AGWAY Turkey Game
heads swell up a mouth & whole Corn
open Terramycin info

1.0 cc subcutaneous Tylocine
0.5 cc each sinus

DIED 24-II-71 - fair flesh sinusitis
caseous exudate larynx

Diagnosis Fowl Pox

Reported. Date By Sn

Trachea Frozen