

Wyoming

Department of Avian Diseases

Date 22-II-71 Accession No. 18046
From DAVID SNYDER
Address Clinton St Cowlesville 591-0231
Breed PEACOCK ♀ No. 1 Age Last year

Other Material

4/10 loose on dirt floor - AWAY Turkey & GAME BIRD
GASPING (2) Terramycin in H₂O

3 3/4 lbs - 3.0cc 1:20 DNP

(Capillaria ova - intestine)

3-III-71 - crop → CAPILLARIA WORM DEMONSTRATED

PMID 23-II-71 - fair flesh mucous lower

end of trachea; abscesses lungs;

crop mucous thickened; capillaria ova -

crop; Syngamus trachea ova - lungs

Diagnosis Syngamus trachea, Capillaria, Aspergillosis

Reported. Date

By

SM

SAB
lung abscess - mold

SBGS

lungs - NSG

Slide made - negative lower end trachea frozen

PM6[♂] - good flesh; slight catarrhal enteritis
few white streaks oocysts

PM7[♂] - fair flesh; slight catarrhal enteritis

Chautauqua

Department of Avian Diseases

Date 23-II-71 Accession No. 18047

From KASBOHM VIA R.A. BAKER

Address FREDONIA, New York

Breed Arbor Acres No. 7 Age 8 wks

Other Material Arbor Acres Williamstown MASS @ Day
50/4090 Sawdust Bone New 10 days 008 AmProk
Wayne CONC & Corn

General Check

PM1[♀] - pale beak & shanks; thin; catarrhal enteritis
oocysts

PM2[♂] - thin; diffuse catarrhal enteritis micro
exam negative

PM3[♂] - fair flesh; internal organs negative

PM4[♀] - thin; marked diffuse enteritis; ulcers ceca

PM5[♀] - thin; marked diffuse enteritis; micro
exam negative

Diagnosis E. acervulina, ulcerative enteritis

Reported. Date Summary 3/2/71 By Sy
Σ

✓

1+	8048-1	-
	2	-
	3	-
	Yellow	-
	Pink	-

K-3

Chaetura

Department of Avian Diseases

Date 23-II-71 Accession No. 18048

From Kasbohm Poultry VIA R.A. BAKER

Address FREDONIA, New York

Breed Honegger No. 5 Age 22 wks

Other Material Honegger - Forest City, Ill.

2/DAY - 12 DAYS

1840

1 SAWDUST

Bionch

New

10 days Wayne Cone

no med

0.125 Amprol

bloody droppings

PM1 - ulcers cornea; conjunctivitis; lt. wht; immature

PM2 - fair flesh; oviduct beginning to develop

PM3 - ulcers cornea - conjunctivitis; lt. wht; immature; few oocysts

PM4 - Yellow fair flesh; mucosa intestine thickened micro exam negative

PM5 - P.K. fair flesh; immature

Diagnosis Keratoconjunctivitis, Immature

Reported. Date Summary 3/2/71 By [Signature]

Blood Samp

#1 - 75 (Yellow Pink)

R/AIR

Department of Avian Diseases

Date 23-II-71 Accession No. 18049

From LeRoy Rockwood via J. Christiansen

Address RT 11 EDEN, N.Y. 992-4501

Breed BABCOCK B 300 No. 2 Age 33 wks

Other Material BABCOCK ITHACA @ 20 wks
~~170~~ 1000 5 CAGES BRONCH NEW VACC AGWAY 18%
LOOSE black droppings Slight DEEP 80% produc.

PM1 - fair flesh; neck molt; ovary functioning
intestinal contents fluid; mottled liver

PM2 - fair flesh; neck molt bare back
intestinal contents fluid; ovary functioning

Diagnosis No Diagnosis

Reported. Date Qual letter Mrs 3/24/71 By Ln

BLOOD SAMPL
#1 & 2

BGB
1- Negative
2- Negative

SBGS
Int 1+2 - NSC

Rf check feed water
for mineral

Mrs Rockwood - Analyzed - excessive amt of patt in feed - improved after molt

tumors kidney & lungs; ascarids 5⁺
Pms - thin; tumors liver, proventriculus, spleen &
 heart; ascarids - few

1 ⁺	1850-3	3 ⁺
Ppt	4	3 ⁺
	5	-

Orleans

Department of Avian Diseases

Date 23-II Accession No. 18050
From DAVID CRANDALL VIA J. Christiansen
Address Middleport, N.Y. RES-7309
Breed DE KALB No. 5 (2D) Age 28 wks
Other Material GLOR Hatchery @ 20 wks
3/wk 900 1 straw Bronch 65% home
FLOOR New UNAC prod. Agway cone + GROWN GRAIN

Some respiratory

PM1D - U. thin; tumor intestine causing obstruction

PM2D - U. thin; mucous - trachea; liver, spleen & kidney
enlarged - lymphoid tumors; marked air sac
infection - yellow exudate

PM3 - U. wht; ovary functioning; slight air sac
infection; ascarids 10⁺

PM4 - U. thin; cracked sternum air sac membranes
cloudy caseous exudate adjacent to left lung -

Diagnosis Ascari, Virus Lympho, Resp Inf (P. D. immune)

Reported. Date Letter 3-25-71 By JS

Blood SAMP Blood A
3, 4, 5 Hearts 2 - mic. stuff
3 - Wagnell
4 - no growth
5 - mic. stuff

Slides mucous #2 & trachea #2 - results were negative
Trachea 3, 4, 5 frozen

BR8

Department of Avian Diseases

Date 24-II-71 Accession No. 18051
 From Bert WEIDNER VIA G. BARTHEL
 Address EDEN, New York
 Breed Breeders AND No. 2D Age 58 wks
 Other Material WEIDNER Hatchery
4-7 days 62.7%
4696 351 ♂ produc. Breeder II

PMID- Fair flesh liver mottled & friable
 Flaccid ova; Kidneys somewhat enlarged

PMAD- Fair flesh; large hematoma right
 lobe liver; spleen mottled; kidney
 Somewhat-enlarged

Diagnosis Sheep rif Hematoma-liver

Reported. Date Summary 3-2-71 By Sh

Blood A
 Liver 1 - Sheep
 2 - Magnum's

BGG
 Livers 1 Sheep
 2

BGG
 1 - NEGATIVE
 2 - NEGATIVE

SEBS
NSG
Rf Fungicide

BR⁹

Department of Avian Diseases

Date 24-II-71 Accession No. 18052
 From WEIDNER (Perf) via G. Barthe
 Address EDEN, N.Y.
 Breed BREDOIS N&N No. 3D Age 43 wks

Other Material WEIDNER
 12 rooster lost - 19 days ^{STD} ~~12~~ 9 days ^{79%} production
blowouts Breeder II

PM10 - Lt. wht. liver friable mottled necrotic
 foci; spleen somewhat enlarged with foci
 lungs partially congested; hydro pericardium

PM2D - fair flesh; liver mottled & friable; Kidneys
 somewhat enlarged

PM3D - fair flesh pericarditis, perihepatitis,
 ovary functioning

Diagnosis Strep & Staph infection, Colibacillosis
 Reported. Date Summary 3-2-71 By SGG

Blood A
 Liver 0 - Strep
 Lung 0 - Staph
 Heart 0 - Staph
 Liver 2 - Staph
 3 - Cli

SGG
 Liver 1 - Staph
 2 - mag
 3 - Cli

SGG
 #1 - NEC.
 2 - NEC.
 3 - Contam.

SGG
 0 - NSA
 0 - Cotus
 R. Fungus-like

E

✓

Department of Avian Diseases

Date 25-II-71 Accession No. 18054

From Robert Beitz 662-41737

Address 5454 Big Trees Rd. Orchard Park

Breed White Rock - RI Red No. 1D Age 1yr +

Other Material own mixture

5 past wks. straw 50%

So floor Richardson Milling High

droopy before death

PM10-10 thin; obstruction at junction of
gizzard and intestine + fibrous mass

Diagnosis Lice Impaction gizzard

Reported. Date oral By Dr

Rx - Gait
Test for lice

Pm7 - U. thin tumors liver & Kidney

ppt.	18055	3	—
		4	ppt
		5	—
		6	—
		7	—

Department of Avian Diseases

Date 26-II-71 Accession No. 18055
 From Milton Gmsenough via Ron Forness
 Address RD. CAIDERSPORT, Pa.
 Breed Kimber No. 7(2D) Age 39 wks. 2 days
 Other Material Marshall Bros @ 20 wks - ANDERSON
 1% week 19,300 CAGES prod. Purina Pro-Lay
Some lameness

PM10 - Uthin: lymphoid tumors liver, kidney, ovary & omentum

PM20 - Uthin: liver, spleen & kidney enlarged

PM3 - Uthin: tumors intestine & omentum; salpingitis

PM4 - Uthin: tumors liver, kidney & Bursa of Fabricius

PM5 - Uthin: tumors kidney ovary omentum & Bursa of Fabricius

PM6 - H. wht.: large tumor (rt lobe) liver

Diagnosis Visceral Lymph, Salpingitis

Reported. Date Letter 3/24/71 By Sh

Blood Sample
4 → 7

Blood A Blood A
 Heart 1 - Macguth Hearts 4 - Macguth
 2 - Macguth 5 - Macguth
 3 - Macguth 6 - Macguth
 oviduct 3 - Macguth 7 - Macguth

Department of Avian Diseases

Date 26-II-71 Accession No. 18056

From Richards Glen

Address Hollands, N.Y.

Breed DE KALB 161 No. 6 p.p.p.p.p. Age

Other Material own

Bottom 7 trays - delayed hatch

#1 → 6 p.p.p.p.p. - all organs essentially negative

Diagnosis No diagnosis - (Faulty incubation)

Reported. Date Summary 3-15-71 By Sn

Blood A
Yolks 1 - cont - soft
2 - " " "
3 - " " "
4 - " " "
5 - " " "
6 - " " "

B. Greens
1 - cont - soft
2 - " " "
3 - " " "
4 - " " "
5 - " " "
6 - " " "

SOGS
Yolks 1+3 - NSC
4 → 6 - NSC



JEWLEN

Department of Avian Diseases

18013

Date 1-III-71 Accession No. 18057

From BERNARD JONES via R. Glor

Address Cohasset

Breed Breeders De Kalb 161 No. 7 (2D) Age 13 wks

Other Material De Kalb - York, Pa TANK - GROWER (13 wks)
5-6/week 13,000 CAGES new branch 7 days 9 wks Purina Pullet Developer
marks - 100

PM10 - D. thin; gizzard empty; other organs neg

PM20 - D. thin; internal

PM3 - thin; internal organs negative

PM4 - f. fleshy; sternal bursitis; Diffuse enteritis
micro exam negative

PM5 H. int. Sternal bursitis; slight diffuse enteritis

PM6 fair fleshy; internal organs negative; Tail feather picked

PM7 f. flesh; dehydrated

Diagnosis Enteritis (not identified), Dehydration

Reported. Date Summary 3/15/71 By Sn

SEGS
Wt 3.9 - 1/156

Blood A
Heart 3 - no growth
4 - no growth
5 - no growth
6 - no growth
7 - no growth

✓

18058-2	—
3	—
4	—
5	—
6	—
7	—

Department of Avian Diseases

Date 2-III-71 Accession No. 18058

From Don Kreher via J. Christensen

Address Amherst, N.Y.

Breed SHAMERS No. 7(10) Age 2 wks Sex ♂

Other Material Owl Kill Farms @ 1 day

25-2 wks 14,000 straw stays dry 6 wks new 12 wks max's Agway Grower 0.125 Amprol

Lameness - leg weakness

PM1 - thin; white streaks pectoral muscle

PM2 - Lt. wht; rt hock enlarged

PM3 - Lt wht; fracture - shank - injury

PM4 - fair flesh; slight head tremor; internal organs negative

PM5 - Lt. wht; slight head tremor; internal organs neg.

PM6 - fair flesh; left hock enlarged with thick exudate

PM7 - Lt. wht.; internal organs negative

Diagnosis No Diagnosis

Reported. Date Summary 3-15-71 By Sn

Blood Sample hock 2 - no growth hock 6 - no growth

#2 → #4

Brains & Gizzards #4 & 5 → formalin

PM4 Thin, vagus nerves, Liver, spleen &
Kidney enlarged

PM5 fair flesh peritonitis, perihepatitis, lymphoid
tumors liver & spleen ovary functioning

Kreher

McGarry

Department of Avian Diseases

17974

Date ~~2~~ 2-III-71 Accession No. 18059
 From Jim RICKERTSON CIA J. Christiansen
 Address River Rd. Houghton, N.Y.
 Breed Babcock No. 5.D Age 29 wks

Other Material Babcock Ithaca @ 1 day Grower
 70/day 16,000 3/CAGE 87% Branch New/Var Newway 18% Batavia
 PROD. Newway 18%

PM1D - U thin; Vagus nerves, liver, spleen, Kidney
 & proventriculus enlarged

PM2D - U thin; VAGUS nerves, liver & proventriculus
 enlarged

PM3D - U thin; VAGUS Nerves, liver, spleen &
 Kidney enlarged; tumors ovary; caseous
 exudate - air sac membrane

Diagnosis Neural + Visc Lympho.

Reported. Date Summary 3-15-71 By In

Blood AGAR
 heart 1 Col
 2 No growth
 3 " "
 4 " "
 5 " "

Liver 5 - No growth
 Spleen 5 - No growth
 Lung 5 - Sterile

✓

	18060-1	mold
1+	2	2+
	3	3+
	4	2+

Glor

Department of Avian Diseases

Date 3-III-71 Accession No. 18060
 From Glor Hatchery via Bill Glor
 Address Lewis Rd Holland, N.Y.
 Breed DE KALB 161 Breeders No. 4(10) Age 16 mo
 Other Material DE KALB - York, Pa.
5500 Partial 60%
floor slats 48% PRODUCE DROP REISDORF

PM1 - fair flesh molting; heart enlarged; lungs congested
 Diffuse catarrhal enteritis;
PM2 - fair flesh; molting; slight catarrhal enteritis
PM3 - fair flesh; air sac membranes thickened; ovary functioning; catarrhal enteritis
PM4 - thin; skin over right leg thickened; femoral
 muscle ~~thick~~ enlarged tumors?
 - Xanthomatosis

Diagnosis Hepatitis, Xanthomatosis, (PPLO immune)

Reported. Date Summary 3-15-71 By SN

Blood Samp
 #1 → 4
 Blood A
 Hearts 2- mif
 3- Necrosis
 4- infarcts
 1- mif

BGP
 1- NEG.
 2- NEG.
 3- NEG.
 4- Pos.

SBAS
 1-4 - ali
 NSC
 Rf. Farazilme ✓

pectoral muscle; Spleen & proventriculus
enlarged; slight enteritis

PMS - Lt. wht. liver spleen & proventriculus
enlarged; nervous symptoms
mucosa intestine thickened

18061-5	-
---------	---

GENESEE

Department of Avian Diseases

Date 3-III-71 Accession No. 18061
From Larry Bush OAK ST. VIA J. CHRISTIANSEN
Address BATAVIA
Breed HyLINES No. 5 (4D) Age 18 wks & 4 days
Other Material Wallace Hatchery - Doylestown
518 this wk - 40 birds shavings Bronch new 11/7 2/3 Agway All Mesh G .025
7200 Floor max's vac. Amprol FOUNDER
Some lameness

PM1D - thin, vagus nerves, liver, spleen &
proventriculus enlarged; caseous exudate air
sac membrane tumors intestine; light
enteritis oocysts

PM2D-U thin, vagus nerves enlarged

PM3D-U thin, vagus nerves enlarged

PM4D-U thin, vagus nerves enlarged

PM4D-U thin, vagus nerves enlarged, tumors →

Diagnosis Neural & Visc Lymph, Resp Infection

Reported. Date Letter 3-25-71 By Sn

Blood Sample

#5

#4D ID submitted 9-III-71

Naval infection; pericarditis; perihepatitis
caseous unabsorbed yolk

ID submitted 10-III-71

#5D [♂] - good flesh; lungs congested - smothered
Σ

3/10

Blood A

Liver 4D - Coli
Yolk 4D - Coli + proteins
Liver 5D - Fungi + Coli
Lungs 5D - flagellants

3-8-71

Blood A

2/10 { Liver 2 - Coli
heart 2 - Coli
3/10 { Yolk 2 - Coli + proteins
1 { Liver 3 - Fungi + Coli
heart 3 - Fungi + Coli
3/10 { Yolk 3 - Coli

SBGS

Liver 4D - Coli
Yolk 4D - Coli + proteins
L.H. 4SD - flagellants
Coli

B. Green

Liver 4 - Coli
Yolk 4 - Coli
Lungs 5 - Fungi + Coli
Lungs 5 - flagellants

SBGS

L.H. 2 -
Yolk 2 -
L.H. 3 -
Yolk 3 -

E.

Department of Avian Diseases

Date 4-III-71 Accession No. 18062
 From Joseph MYERS
 Address 1922 Sweet Rd. 652-2122
 Breed America white Cornish Creed (Singed Foot) X-RIRED No. 1D + 2D Age 4 days
 Other Material PARKS Poultry Farm Altoona, Pa.
104 FLOOR no vacc Agway Chick Starter med.

PMID ♂ unabsorbed yolk : urates over
viscera

2D submitted on 8-III-71 - 8 days

PMAD - Navel infection : liver somewhat enlarged :
lungs congested : large caseous unabsorbed yolk

PMAD - Navel infection large caseous
unabsorbed yolk

Diagnosis Amphulitis

3/4/71 Reported. Date letter 3/11/71

By Ln

Blood A

LIVER #1 - Cali
HEART - Cali
Yolk - Coliforms

B. Green

Liver 1 - Cali
Heart - no growth
Yolk - Coliforms

SBGS

2+H-1 - also
Yolk-1 - also

Meat scrap cultured - SAGS - NSC
B/Green - Few Colonies - H. salmonella.
Blood Agar - no growth - no growth.

BR-9

Department of Avian Diseases

SEE 18052

Date 5-11-71 Accession No. 18063
From Bert WEIDNER VIA G. Barthel
Address EDEN, N.Y.
Breed H & N Breeders No. 3D Age 44 wks 2 days
Other Material WEIDNER

PM 1D - Pickout; liver ^{ovary fine.} yellow considerable fat
PM 2D - Pickout; good flesh; ovary fine.

PM 3D - Lt wht; over skin below vent
covered with urates; dehydrated

Diagnosis Pickout (Trauma), dehydration

Reported. Date Summary 3-15-71 By LS

Blood A

liver 3 - no growth
heart 3 - no growth.

PMSD - v. thin; lymphoid tumors liver

Pm6 - fair flesh; flaccid ova; air sac
membranes cloudy

18064-6	2+
---------	----

cc Key Pullets
EDWARD HARTNETT
General manager

J. J. JEFFERSON

Bolt barn

Department of Avian Diseases

Date 8 - III - 71 Accession No. 18064

From Key Pullets via R. Glor

Address Mannsville

Breed De Kalb No. 6 (SD) Age 37 wks

2% Other Material Key Pullet Glor Hatchery & Rubenzahl
30,000 cases Bronchovacc New & Uacc Agway Case Layer
57-60% should be 80% Fitter

PM10 - thin; vagus nerves enlarged; kidneys
enlarged; air sac membranes thickened

PM20 - thin; liver, spleen kidney & ovary
enlarged;

PM30 - U. thin; lymphoid tumors liver kidney
& ovary enlarged; tumors omentum

PM40 - U. thin; urates heart; air sac membranes
thickened; salpingitis; kidneys enlarged

Diagnosis. Neural & Visc. Lymph. Visc. Dist., salpingitis, (P. l. communis)
(letter) 3-18-71

Reported. Date Summary 3-15-71 By J. J. Jefferson

Blood A

heart 10 - few drops
20 - no growth
30 - no growth
40 - no growth

SD - no growth
L - no growth

B6B
#6 - NEGATIVE

18065-2	2+
3	2+

JEFFERSON

65

Department of Avian Diseases

Date 8-11-71 Accession No. 18065

From Key Bullets via R. Ghor

Address Wommsville

Breed No. 2(10) Age 1 yr 11 wks

Other Material Ghor & Rubenzahl

25,000 Turina Pro-hay mild feed

Production 10% under

PM1 - 0. thin; fat pad swollen - abscess; liver enlarged & mottled

PM2 - thin; lungs partially congested;

lymphoid tumors - kidney

PM3 - fair flesh; mottled liver; ovary functioning
fibrous exudate air sac membranes
(peritonitis)

Diagnosis Hepatitis, Bumblefoot (Staph), Visc Lympho (PLV, unknown)

Reported Date 3-18-71 By

Summary 3-15-71

Blood Sample

#2 & #3

Blood AGAR

Per. 3 - Fungus

Blood A

foot 1 - Staph
liver 1 - Fungus
heart 2 - No growth
heart 3 - No growth

BGG

1 - NEG.
2 - Pos.
3 - Pos.

N Fungus
Water contamination

18066-2	-
3	-

Chautauque

Department of Avian Diseases

Date 9-11-71 Accession No. 18066
From Howard Parmalee via Brimmet C.E.S. Agency
DUNKIRK 366-7091 679-1533 FREDONIA, N.Y.
Address ~~Fredonia~~
Breed Kimbers No. 3 (10) Age 27 wks Sex ♂

Other Material Marshall Bros. @ 20 wks (died then)

53

77% PEAK

1218

✓ produce

CAGES

PM1 - thin; liver, kidney, ovary & Bursa
of Fabricius enlarged; tumors spleen &
omentum

PM2 - thin; liver, spleen, kidney, ovary &
proventriculus enlarged

PM3 - thin; liver, spleen, kidney, ovary & proventriculus
enlarged; air sac membranes cloudy with
yellow exudate; diffuse enteritis anterior 1/2;
micro exam negative

Diagnosis Visc Lymph

Reported. Date 10/13/71 Letter 3/18/71 By Ln

Blood Samp

#2 & #3

EGG

2 - Neg

3 - Contam

Pm5 - Lt. wht. ; back traumatized (hysteria)
internal organs negative

Pm6 - Lt. wht. ; back traumatized (hysteria)
internal organs negative

opt

18067-3	-
4	2+
5	-
6	1+

Chautauqua

Department of Avian Diseases

Date 9-III-71 Accession No. 18067

From Howard Parmelee

Address Brigham Rd Dunkirk, N.Y. 3667091

Breed Kimbers No. 6 (20) Age 37 wks 4 days

Other Material Marshall Bros. @ 20 wks
203/1818 Colony 68% or now 48%
CAGES PRODUC. peak

bareback & those that die are thin (Fed Booster Bits in Jan.)

PM10 - 0. thin; liver, kidney & Bursa of Fabricius
enlarged; tumors omentum

PM20 - 0. thin; large tumor Bursa of Fabricius;
tumors omentum

PM3 - thin; tumors pectoral muscle, intestine & Bursa
of Fabricius & omentum & proventriculus

PM4 - 1. thin; liver, & kidneys enlarged; tumors
omentum & salpingitis

Diagnosis V. vis Lympho, Hepatitis, Hysteria

Reported. Date Chl tel 3/11/71 letter 3/18/71 By [Signature]

Blood Sample
#3 → 6

BCE
3 - NEG.
4 - NEG.
5 - Pos.
6 - Pos.

Rx 200 gms Furazolidone
7 to 10 days
200 grams Nicotinic - 7 days

Chautaugus

1-2

Department of Avian Diseases

SEE 18047

Date 9-III-71 Accession No. 18068

From Mr. A. Kasbohm

Address Fredonia, N.Y. 679-7531

Breed Arbor Acres No. 5 Age 10 wks.

Other Material Arbor Acres - Corn.
2/DAY LAST WEEK 1125 sawdust floor New 10 days Whyne contact own
Furox - 8 days Sulfz

birds are droopy micro exam neg

PM1 - Lt. wht. : marked enteritis ulcers - anterior 1/2 micro exam neg

PM2 - Lt. wht. : enteritis with ulcers - entire length micro exam neg

PM3 - Lt. wht. : marked enteritis with ulcers

anterior 2/3 : micro exam neg

PM4 - Lt. wht. enteritis with ulcers - posterior 1/2 micro exam neg

PM5 ♂ fair flesh : slight diffuse enteritis

Diagnosis Ulcerative enteritis

Reported. Date letter 3-18-71 By S. Z.

18069-1	-
2	-

E-1

Chautaugus

Department of Avian Diseases

Date 9-III-71 Accession No. 18069From Mr. A. KasbohmAddress Fredonia, N.Y. 679-4531Breed Arbor Acres No. 2 Age 9 mos.

Other Material Arbor Acres @ 1 day
~~1/2 day~~ 3500 1 floor 87% down to 80% pros
Some pickout 87% down to 80% pros
Wynne conc + corn

PM1 - thin, mucosa intestine thickened with
 ulcers entire length & oocysts mixed

PM2 - fair flesh catarrhal enteritis; ascarids &
 mucosa exam negative

Diagnosis Ascarids, ulcerative enteritis, inf. caeci mixed

Reported. Date letter 3-18-71 By [Signature]

Blood Smear
#1 & 2

BGG
1 - Sus.
2 - Pos.

Blood AGAR
HEART 1 - this slough + hemolytic long red.
2 - no growth

5

Department of Avian Diseases

Date 10-III-70 Accession No. 18070

From William Ponessa 683-6705

Address 169 Belmont St. Lancaster

Breed Call Duck No. 10 Age 2 Last Y.R.

Other Material own hatch Scratch feed

2H fenced outside

Amid ♀ flesh: internal hemorrhage - right
lobe of liver ruptured

Diagnosis Internal hemorrhage (injury)

Reported. Date Oral to Mrs Tel. By SL

Blood NGAR

LIVER 1 - no growth
Heart 1 - no growth

SRGS
INT 1/15/80



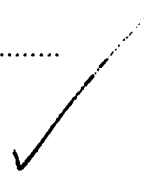

Pm7 - U. thin; Vagus nerves liver, spleen &
Proventriculus enlarged

Pm8 - U. thin; Vagus nerves enlarged

ALLEGANY

Department of Avian Diseases

18018

Date 10-III-71 Accession No. 18071

From Alfred State via G. Blacklock

Address Alfred, N.Y.

Breed Babcock B 300 No. 8(20) Age 25 wks

Other Material Babcock Hatchery @ 1 Day
300 Since 3/1, 3/1, 80%+
2360 Tot 72 lost since PROD. Floor

PM12 - U. thin; Vagus nerves enlarged

PM20 - Lt. wht; Vagus nerves, Kidney, & ovary
enlarged; tumors omentum

PM3 - U. thin; Vagus nerves & proventriculus enlarged;

PM4 - Lt. wht; Vagus nerves; tumors pectoral
muscle; liver spleen & proventriculus enlarged

PM5 - U. thin; Vagus nerves enlarged; diffuse
enteritis; oocysts mixed; ascariids 10+

PM6 - Lt. wht; Vagus nerves enlarged; ascariids 10+

Diagnosis Neural & dist. Lympho; Ascariids, Int. Cavi

Reported. Date Letter 3-18-71 By Ln

R/ Vtff. ✓

Spleen & Kidney enlarged with tumors

PM6 - U. thin; Vagus Nerves & Ovary ENLARGED
Tumors intestine

PM7 - U. thin; Vagus Nerves enlarged

ALLEGANY

Department of Avian Diseases

18618

Date 10-III-41 Accession No. -18072
From ALFRED Ag Tech WIA G. BLAKELOCK
Address ALFRED N.Y.
Breed Rabcock B 300 No. 7 (40) Age 25 wks
Other Material Rabcock Ithaca @ 1 day

CAGES

PM10 - Thin; VAGUS NERVES, liver, spleen &
Kidney enlarged

PM20 - 0. thin; VAGUS NERVES, Liver spleen,
Kidney & proventriculus enlarged; tumors
Ovary & omentum

PM30 - 0. thin; VAGUS NERVES enlarged; tumors
liver, spleen Kidney ovary & proventriculus

PM40 - 0. thin; tumors pectoral muscle

PM5 - Lt. wht; vagus nerves enlarged

Diagnosis

Neural & Viral Lymph

Reported.

Date letter 3-18-41

By

Ln
E

Water sample - No Collins

Cloudy

No bacterial growth on blood agar - direct
or after enrichment in nutrient broth.

LB 1

E

Department of Avian Diseases

Date 10-III-71 Accession No. 18073
 From WEIDNER FARMS via G. Barthel
 Address NORTH COLLINS, N.Y.
 Breed H&N No. 2D Age 59 weeks
 Other Material

PM1D - good flesh; fat liver enlarged -
 yellow; old hematomas; rupture; blood
 in abdominal cavity; ovary functioning

PM2D fair flesh dehydrated urates-viscera
 kidneys enlarged; full of urates

Diagnosis Fatty liver syndrome, Visc. Saut, Dehydration

Reported. Date Summary 3-15-71 By Ly

Blood AGAR
 LIVER 1 - No growth
 HEART 1 - No growth
 LIVER 2 - No growth
 HEART 2 - Few strips + hemolytic strip

LB #3

E

Department of Avian Diseases

Date 10-III-71 Accession No. 18074
 From Weidner Farms VIA G. Barthel
 Address North Collins, N.Y.
 Breed HAN No. 20 Age 85 wks
 Other Material

PM10 - good flesh; quite fat; liver
 enlarged - yellow; large hematoma; long
 bones thickened

PM20 - good flesh; liver enlarged - yellow
 large hematoma - rupture

Diagnosis Fatty liver, osteopetrosis,

Reported. Date Summary 3-18-71 By Sh

Blood A

liver 1 - no growth
 heart 1 - no growth
 liver 2 - no growth
 heart 2 - no growth



LB #A

E

Department of Avian Diseases

Date 10-III-71 Accession No. 18075
From Weidner Farms VIA G. Barthel
Address North Collins, N.Y.
Breed H&N No. 20 Age 70 wks.
Other Material

Im10 - good flesh, quite fat, ovary
functioning; internal hemorrhage - kidney,
long bones thickened

Im20 - fair flesh; ovary functioning; peritonitis;
Salpingitis

Diagnosis Fatty liver, osteopetrosis, salpingitis, staph inf. Colibacillus
Reported. Date Summary 3-15-71 By Sm

Flora A
Liver 1 - staph
Heart 1 - staph
Liver 2 - coli
Heart 2 - coli



18076-2	1*
3	1*

WAYNE

Department of Avian Diseases

Date 10-III-71 Accession No. -18076
From MR. C.A. Leenhouts via R. Glor
Address East Williamson, N.Y.
Breed De Kalb 161 No. 3 (20) Age 72 wks

Other Material Glor Hatchery - 2 Grower
.75/month 11 CAGES 45% PRODUCE PERINA Pro-Lay mild
15000 off feed 1 1/2 days 16% Branch
New WACC

PM10 - good flesh; vent traumatized; liver
mottled flaccid ova;

PM2 - good flesh; molting - ova developing
catarrhal enteritis

PM3 - fair flesh; molting; ova beginning
to develop; catarrhal enteritis

Diagnosis Hepatitis

Reported. Date Summary 3-15-71 By JS

Blood Samp
2 FB

BGG
2 - Pos
3 - Pos

SBGS
Int - NSR



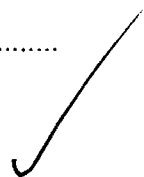

PM6 Desd. - Lt. wht; broken leg; internal organs neg.

PM7 Desd. - Lt. wht; leg broken; internal organs neg.

PM8 Desd. - Small - Lt. wht.; internal organs negative

PM9 - thin; iritis; multiple cysts - Kidney

PM10 - Fair flesh; fracture left leg; internal organs negative

3077-9	2+
10	-

Steuben

Glor

Department of Avian Diseases

Date 13-III-71 Accession No. -18077
From Bernard Jones R. Glor R. Kaser -
Address Cohocton, N.Y. History driver
Breed De Kalb 161 No. 10 (8D) Age 20 wks

Other Material

12,000

New 7 days
French 15 wks
AE - 9 wks
marks - 1 day
Purina Pullet Developer

PM1st - lt. wht. : spleen enlarged

PM2nd - lt. wht. : internal organs negative

PM3rd - thin : obstruction at junction of
intestine & ceca : peritonitis

PM4th - thin : liver & spleen enlarged - lymphoid tissue
lymphoid tumors - lungs

PM5th - fair flesh : broken wings & legs - injury :
internal organs negative

Diagnosis Ocular & visceral lymph. obstructive injury (fracture leg)

Reported. Date

Summary

By St.

Blood Samp

#9810

E

LD

Department of Avian Diseases

18073

Date. 16-III-71 Accession No. 18078
From WEIDNER FARMS VIA C. Barthel
Address N Collins
Breed H&N No. 20 Age 60 wks

Other Material

mortality & production drop
11-10-8-18-9-12-15

PM1821 - thin; dehydrated; internal organs
negative

PM20 - thin; dehydrated; internal layer - 6+
eggs in abdominal cavity

Diagnosis Dehydration, Internal layer.

Reported. Date Summary 4/6/71 By Siz

Blood A
Liver 10 - dry mouth
Heart 10 - " "
Liver 20 - " "
Heart 20 - " "

SBGS
L+H 1 - n/s B
L+H 2 - n/s B



LB3

E

Department of Avian Diseases

18074

Date 16-III-71 Accession No. 18079
 From WEIDNER FARMS via C. Barthel
 Address N. Collins
 Breed H & N No. 2D Age 86 weeks

Other Material

mortality - 23-14-17-11-18-8-9 : grad drop

PMID - dehydrated : good flesh : liver
Somewhat enlarged - mottled : flaccid via
myocarditis
PM2D - fair flesh : mottled liver

Diagnosis

Dehydration, Stup inf.

Reported.

Date Summary 4-6-71

By

SL

Blood Agar

Liver 1D Stup
Heart 1D Stup
Liver 2D no growth
Heart 2D - very little

SRGS

LN 192-

NSG



LB4

E

Department of Avian Diseases

18075

Date 16-III-71 Accession No. 18080
 From WEIDNER FARMS via G. Barthel
 Address N. Collins
 Breed H&N No. 2D Age 7 wks

Other Material

mortality - 32 - 25 - 23 - 5 - 28 - 16 - 23

Production drop

PM10 - good flesh; quite fat; liver - yellow,
 ruptured hematoma; ovary functioning

PM20 Lt wnt; dehydrated liver mottled
 friable; spleen somewhat enlarged
 flaccid ovar

Diagnosis dehydration, Fatty liver, step inf, step inf
 Reported. Date Summary 4-6-71 By SL

Blood A
 Liver 1 - No quant
 heart 1 - " "
 Liver 2 - step
 heart 2 - step - step

SEGS
LH112 - ALSG

✓

PM3 - good flesh ; perihepatitis ;
white fecal liver ; ovary functioning
peritonitis ; catarrhal enteritis ; ascariids 10^+

1808/-3/-

* cultures sent to Ithaca were *Pasturella multocida*
typed by Dr Bruner 4-5-71

Blood A
Liver 20 μ m - red
Heart 20 μ m - red
Periton 20 μ m

Sensitivity - v's penicillin

Orleans

Department of Avian Diseases

Date 17-III-71 Accession No. 18081

From Lavern Beaton via J. Christensen

Address Knowlesville, N.Y. ~~798-0759~~ 798-0759

Breed Babcock B 300 No. 3 (2D) Age 1 y R.

Other Material Babcock Ithaca @ 1 day
~~21~~ 2 days Straw 20% BRONCH new UAC
1000 floor PR.D. Agway Conc + grain

Sudden death

PM10 - good flesh cyanotic; perihepatitis
apt. white foci liver; peritonitis; ovary
functioning; catarrhal enteritis

PM20 good flesh; cyanotic slight
perihepatitis; peritonitis; ovary functioning
catarrhal enteritis; ascariids

Diagnosis Ascariids, Foul Choler

Reported. Date Chert J. Christensen By [Signature]
Blood A SBGS Blood Samp #3 -

Liver 10 - Exam - red -
heart - mix
Peritonium 2 - Exam - red.
Liver 3 - Exam - red
Heart 3 - Exam - red
Peri. 3 - mix

L+H 10 - NSB
L+H 3 - NSB
L+H 2 - NSB



ink on leg → UP STAIRS
Vedder's old farm

Cattaraugus

Department of Avian Diseases

Date 18-III-71

Accession No. 18082

From HOWARD CONVERSE

VIA P. BARTEL

Address FRANKLINVILLE

Breed H. N.

No. 4 Age 5 wks.

Other Material WEIDNER'S

343 1st 2 wks
14,000 worse

SAWDUST

FLOOR

MARKS VAN STARTER 1st 3 wks - NF-180
NIDRATUR

Pm1 upstairs - fair flesh; internal organs negative

Pm2 " fair flesh; sternum crooked;

Pm3 downstairs - fair flesh; internal organs negative

Pm4 " - lt. wht; pale beak & shanks

Diffuse enteritis - micro exam negative

Diagnosis Enteritis (not identified)

Reported. Date Summary 4-6-71 By Ln

SEGS

Int 4 →

Proteus

CATHARAUGUS

Department of Avian Diseases

18034

Date 12-III-71 Accession No. 18083

From Walter Makowski U/A G. Barthel

Address FREE DOM, N.Y.

Breed W & N No. 2 Age 12 wks

Other Material WEIDNER'S

1960/21,875 20 / CMES Bronch 18 wks New 2nd ment. wt. GROWER

Some bumps on heads

PM1 (2wks) - fair flesh; internal organs negative

PM2 - fair flesh; internal organs negative

Diagnosis Negative

Reported. Date Summary 4-6-71 By

Pen
Summit
Ridge
bush got
dirt
floor

Wyoming

Department of Avian Diseases

SEE 18030

Date 18-III-71 Accession No. 18084

From Charles Rowley VIA G. Barthel

Address Castile, N.Y.

Breed H&N No. 2 Age 16 wks

Other Material WEIDNER'S

657 5200 SHAVINGS floor BRONCH VACC New just vaccinated GROWER more's vaccine

PM1 - good flesh; internal organs negative

PM2 - fair flesh; tail traumatized; feathers
bloody internal organs negative

Diagnosis Neg. Injury

Reported. Date Summer 4-6-71 By L



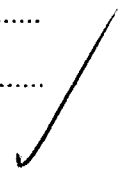

downstairs - marked - 7 wks

Chautauque

Department of Avian Diseases

SEE 18042

Date 19-III-71

Accession No. 18085

From Leo Roman

VIA G. Barthel

Address Dunkirk, N.Y.

Breed H&N

No. 4 (2D) Age 8 wks

Other Material WEIDNER FARMS

284 / 15,000 floor sawdust

Bronch, Vace
New 3/19
moreks

Grower n. d. r. a. t. u. r

PM1 - fair flesh; internal organs negative

PM2 - same; fair flesh; vagus nerves & sciatic
nerves enlarged

PM3 - fair flesh; lungs congested

PM4 - thin; internal organs negative

Diagnosis

Neurolymphomatosis, smetzel

Reported.

Date Summary 4-6-71 By

Ln



CATTARAUGUS

Department of Avian Diseases

SEE 18041

Date. 19-III-71 Accession No. -18086

From LARRY ROSS V.I.A. G. Barthel

Address PERRYBURG
PERRYBURG, N.Y.

Breed H&N No. 2 Age 16 wks +

Other Material 302 ~~4200~~ Weidner's
Sawdust Floor Brooder New > 14 wks. Grower
MAREKS

PM1 - ear lobe traumatized; good flesh;
internal organs negative

PM2 - fair flesh; internal organs negative

Diagnosis Injury

Reported. Date Summary 1-6-71 By Sn



18087-1	-
Small	-

Steuben

Department of Avian Diseases

Date 19-III-71 Accession No. 18087
From Bernard Jones via Bill Ghor
Address Cohocton, N.Y.
Breed DeKalb 161 (Breeders) No. 3 (20) Age 18 wks
Other Material (CAGE GROWN)
13,000 ^{new} ^{7 days} ^{18 wks}
_{branch} _{4 weeks} _{16 weeks} _{R.E. - 9 wks} CAGE

PM1D - dehydrated; thin; decomposed

PM2D - Lt. wght; lungs congested

PM3^{or} - Lt. wght; Fracture left tibia; sternal
bursitis

PM4 - Small; Lt. wght; injury foot-scap; internal
organs negative (est. mate. ... etc.)

Diagnosis Dehydration, Fracture tibia,

Reported. Date Summary 5/6 By Sn

BREEDS:

white Giants - 3
 Black Giants - 3
 Butter Cups - 6
 Black Polish - 3
 Golden Polish - 3
 Black Minorca - 13
 Buff Minorca - 13

411 Submitted 3-25-71 - with soft beaks

PM20 - heavy-brown with dk. feathers

long bones soft & pliable - beaded ribs;
 1 1/2" bent nail - gizzard perforating proventriculus

PM30 - long bones soft & pliable - beaded ribs

PM40 - Lt. Buff color

long bones soft - beaded ribs; proventriculus
 hyperemic

Small - dk feathers head - whitewing tips - dark shank

PM50 - long bones soft & pliable; beaded ribs

B. GRAM.

Liver 2 - No Growth
 3 - No Growth
 4 - mi-v
 5 - Coll

SAGS

Livers 2 & 3 - nsc
 Liver 4 - nsc
 Int 4 - nsc
 Int 5 - nsc
 Liver 5 - nsc

E

Department of Avian Diseases

Date 22-III-71 Accession No. 18088
From William Heister LY-9385
Address E Holland Rd Holland
Breed Black Muscovy No. 1D + 45 Age 1 month +
Other Material Murray Mc Murray Hatchery Webster City
Iowa
16 49 in wooden box - paper on floor Temp 97°F
AGWAY Chick Starter - yellow corn meal
Toes curl - lay there - stand around dopey

PMID Thin: beaded ribs: long bones & sternum
pliable: lungs congested: gizzard full
of corn

Diagnosis Rickets

Reported.

Date

Oral

By

for

Blood A

B Green

LIVER - coli

-

coli

Lungs - coli + Hem.

-

coli

SEGS

1st - 1st

Int - Paracalc. 1.

✓

100 to 900 - highest level Amprot mixed

PM7D - fair flesh; severe enteritis posterior $\frac{1}{3}$

PM8D - small, thin; diffuse enteritis entire length
oocysts E. acerulina

PM9Da - fair flesh; severe enteritis posterior $\frac{1}{4}$

PM10 - lt. wht.; severe enteritis posterior $\frac{1}{3}$

PM11 - lt. wht.; severe enteritis posterior $\frac{1}{3}$

PM12 - lt. wht.; severe enteritis posterior $\frac{1}{3}$

PM13 - fair flesh; internal organs negative

Marshall's

Pa

Department of Avian Diseases

Date 22-III - 71 Accession No. 18089

From Virgil Van Gorder

Address RD 2 - Eldred, Pa.

Breed Kimber No. 13 (GD) Age 5 1/2 wks

Other Material Marshall Bros. SAWDUST AGWAY Chick Starter 0.08 Amps
46 higher SAWDUST branch new 14 days debeaked @ 7 wks
23.75 fast few days mark's

general flock - looks good 1.05% sick

PM10 - fair flesh; severe enteritis posterior 1/3

oocysts E. brunetti

PM20 - fair flesh; severe enteritis posterior 1/3

oocysts E.

PM30 - fair flesh; severe enteritis posterior 1/4

PM40 - fair flesh; slight enteritis posterior 1/4

PM50 - fair flesh; severe enteritis posterior 1/3 oocysts E. brunetti

PM60 - fair flesh; severe enteritis posterior 1/3

Diagnosis E. brunetti, E. acervulina

Reported. Date April By Dr. [Signature]

Rx Treat for cecum
+ Increase level of cecum

LBH

E

Department of Avian Diseases

18028

Date 23-III-71 Accession No. -18030
 From WEIDNER Farms VIA G. Barthel
 Address North Collins
 Breed H&N No. 4(2D) Age 6/wks
 Other Material

Production still dropping
PM1D - fair flesh; dehydrated; flaccid ova;
CAUGHT IN WIRE; BARE BACK
PM2D - V. thin; INTERNAL LAYER - 17 YOLKS - Abdominal cavity
5 soft shelled eggs in oviduct
PM3 - fair flesh tumors pectoral muscle; ppt
hemorrhages - liver; ovary functioning; catarrhal
enteritis
PM4 - fair flesh; ribs soft; sternum pliable; neck molt

Diagnosis Dehydration, Staph Inf, Tumors (misc),
Osteoporosis
 Reported. Date Summary 4-6-71 By Sh

Blood A
 Liver 10 High
 Heart 10 High
 Liver 20 No growth
 Heart 20 High

Blood A
 Liver 31 - No growth
 Heart 3 - No growth
 Liver 4 - No growth
 Heart 4 - No growth

BSP
 3 - NEG.
 4 - NEG.

✓

LBH

E

Department of Avian Diseases

18080

Date 23-III-71 Accession No. 18091
 From WEIDNER FARMS U/A B. BARTEL
 Address North Collins
 Breed H&N No. 4(2D) Age 72 wks
 Other Material

Production Still dropping

PM1D - thin; dehydrated; internal organs negative

PM2D - good flesh vent traumatized; mottled liver; flaccid ova

PM3 - good flesh; ovary functioning; peritonitis; ppt. hemorrhages liver; long bones thickened

PM4 - good flesh; liver somewhat enlarged fatty? nodules omentum; intestine;

pericardium; flaccid ova; catarrhal enteritis

Diagnosis Dehydration, Trauma, Staph Inf, Hepatitis, Osteopetrosis.

Reported. Date Summary 4-6-71 By LS

Blood A
 Liver 1 - No growth
 Heart 1 - No growth
 Liver 2 - slight
 Heart 2 - slight

Blood A
 Liver 3 - No growth
 Heart 3 - No growth
 Liver 4 - No growth
 Heart 4 - No growth

StB
 3 - NEG.
 4 - Pos.

nodules + in formalin



18092-1/2⁺

Department of Avian Diseases

SEE 17693

Date 23-III-71 Accession No. 18092

From RICHARD TURK

Address SAUSAGE Rd. CHATTEE 496-7509

Breed Vantress Cross No. 1 Age 1 yr.

Other Material REX Poultry Farm @ 1 day

3/25 FLOORS DRY NO VACC AGWAY Egg Producer
15-20 eggs/day

PMI - lame lt wht VAGUS & sciatic nerves
enlarged; lymphoid tumors - kidney;
ascaris 10⁺

Diagnosis Neural & visc Lympho, Ascarids

Reported. Date Dial By Lr

Good Samp
#1

stink-bones



PM900A [♂] NAVAL SCAB; feed in gizzard; dehydrated

PM1000A [♂] feed in gizzard; dehydrated

PM1100A [♀] dehydrated; gizzard empty

PM1200A [♂] dehydrated; feed in gizzard

PM1300A [♂] dehydrated; feed in gizzard

PM1400A [♀] dehydrated; feed in gizzard

PM1500A [♂] dehydrated; feed in gizzard

<u>Blood A</u>		<u>B Green</u>
Yolks 6 - Slaph	-	Magnum
7 - ???	-	Magnum
8 - Calc & matter	-	Calc & matter
9 - Slaph	-	Magnum
10 - Slaph	-	Magnum

200

Pa

Department of Avian Diseases

Date 23-11-71 Accession No. 18093 Condorport Agency AGWAY TRUCK DRIVER
 From EAST SHARON POULTRY FARM VIA Charles Black
 Address SHINGLEHOUSE, PA 16748 814-697-6271
 Breed PENOBSCOT No. 15 Sex ♂ Age 4 days
 Other Material MATTERNS
480 40,000 floor AGWAY Chick Starter

won't eat or drink

- pm1 [♂] - dehydrated; gizzard empty; ^{small} unabsorbed yolk
pm2 [♀] Small unabsorbed yolk; feed in gizzard; dehydrated
pm3 [♂] Small unabsorbed yolk; grit in gizzard; dehydrated
pm4 [♀] Small unabsorbed yolk; feed in gizzard; dehydrated
pm5 [♂] Small unabsorbed yolk; grit in gizzard; dehydrated
pm6 [♀] Feed in gizzard; dehydrated
pm7 [♀] Naval scab; feed in gizzard; dehydrated
pm8 [♀] Naval scab; feed in gizzard; dehydrated

Diagnosis Dehydration, Amptitis

Reported.

Date

Letter March 31, 71 By Ln8 Green
NSGSBGSYolks 1-5 - no growth
Yolks 6-10 - rotten

Blood A

Yolk

1 - high2 - high +3 - high +4 - high +5 - high +

"

"

"



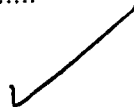

Pm5 - fair flesh; molting; Slight catarrhal enteritis
micro exam neg.

Pm6 - fair flesh; ovary functioning; slight catarrhal enteritis

ppt.	18094-2	-
	3	2+
	4	2+
	5	ppt
	6	2+
1+		

ALLEGANY

Department of Avian Diseases

17664
17699

18094

Date 23-III-71 Accession No. 18094
From JAMES Fitzpatrick U.I.A. Ron Forness
Address Whitesville, N.Y.
Breed Babcock No. 6(10) Age 72 wks

Other Material

119 last wk.

26,000

5/CAGE

61%

PRODUCE

Purina Pro Lay

2-3% of flock affected

PM1 - lt. wht. ; vent. traumatized ; hard & soft shelled eggs in oviduct

PM2 - lt. wht. ; molting ; ~~inter~~ slight catarrhal enteritis

PM3 - thin ; iritis both eyes ; vagus & sciatic nerves enlarged ; slight catarrhal enteritis

PM4 - lt. wht. ; abscess - corner of mouth ; catarrhal enteritis

Diagnosis Injury (vent) Ocular & nasal lymph Hepatitis

Reported. Date Letter 3-25-71 By Sm

Blood Sample

2-6

BGB

2-Pos

3-Pos

4-Pos

BGB

5-Pos

6-Pos

R 200 gram Fungicide/1/2

♂ Dubbed

<u>PM7D</u>	Dehydrated;	gizzard	empty
<u>PM8D</u>	"	"	"
<u>PM9D</u>	"	"	"
<u>PM10D</u>	"	"	"

Blood A
Yolk 3 Cells + Protins

B. Green
Cells + Protins

E

AQ

Department of Avian Diseases

Date 24-11-71

Accession No. 18095

From Bert WEIDNER

VIA G. BARTHEL

Address.....EDEN

Breed H&N BREEDERS No. 160 (15) Age 6 days

Other Material N&D hatchery - Atlanta, Georgia

18-3500 ♀ 300 ♂ ; 1A-3519 ♀ ; 315 ♂

71 STAYS DAY
FLOOR

vacc formareks - hatchery **STARTER**

NF-180

2, 2, 3, 1, 2¹⁰ mortality $\rightarrow$ 4, 4, 1¹⁰, 5¹⁰, 33

PMO⁸ dehydrated; naval infection; peritonitis

Qm20 - Dehydrated: gizzard empty, sm-

PM30 - dehydrated small caseous unabsorbed yolk
feed in gizzard

Q14D: dehydrated gizzard empty

QMSD:-

PM6D

Diagnosis: Dehydration, Starvation, Anorexia

Reported. Date Summary 4-6-71 By SP-5

5865

Yolks 108 -

~~Yates~~ *Aspidomeres*

Yolk 3 -

Blood A

B. Green

Yolk ID# - Coli + Crabbing

LIVER 2 - pseudomonas
2 - liver

3- ~~10/10~~
4- ~~10/10~~
5- ~~10/10~~ + Cul

6 - Mr. [unclear]

Cells & Proteins

Pseudomonas
N5th

9/5/6

nis a-
nis a-

and Bursa of Fabricius and intestine)

18096-4	1*
---------	----

Department of Avian Diseases

Date 24-III-71 Accession No. -18096

From Pat. Castricone via R. Chor

Address EDEN, N.Y.

Breed DE KALB No. 4 (3D) Age 30 wks

Other Material Chor Hatchery B. Jones - GROWER

87% 3200 73% PROD. CAGES PURINA NEW BRANCH YARD REMOVS
PROD. about 10% less (were on 15% protein)

PM1D - U. thin; dehydrated - flaccid ova; fracture
left tibia

PM2D - Lt. wht.; prolapse; traumatized; ovary
functioning

PM3D - Fair flesh; prolapse - traumatized; ovary
functioning

PM4 - thin; iris; both eyes; tumors liver →

Diagnosis Ocular & Visc. Lymphs, prolapse, fracture tibia

Reported. Date Summary 5/6 By Sh
Anal. tel & rec'd 4/1/71

All Birds fair flesh -

Farm: 66/dgs - 4 were filled with 72,000 chicks between
1-12-71 → 2-17-71 : all affected except last group - 2-17-71

ON floor - coffee bean hull liter

FEED: AGWAY - Cafeteros Pacemaker Starter Mash (21% P.) (Amkol.)

MEDICATION - Terramycin; NF-180 - Tylan

VACC - Marek's @ Hatchery

infectious Bursa/disease - 10 days in water

infectious Bronch & Newcastle - 21 days in water

Symptoms - Difficult breathing, gasping, eyes affected
with mucus, some enteritis, greenish liver
Started week ending Feb. 27, 71 - 4 out of 6

C T R			TO	VIA
007. Sp-157805 75			Buf	EA
TOTAL PIECES IN SHIP	TOTAL SHIP WEIGHT	WEIGHT THIS PIECE	FLIGHT / DATE	
1	10		9/4/52	
DEST. AIRPORT	ONLINE TRANSFER POINT		EASTERN	
Buf	D			

Mr. Van Over - EXT. 331
Mr. Stan Smith - EXT. 234
Entirely ^{NEW} 885-9600

Fowl Pox
CCRD

Puerto Rico

Department of Avian Diseases

Date 24-III-71 Accession No. 18097

From Coop. Cafeteros de Puerto Rico

Address PO Box 10235
DE KALB 161 9wks + 3 days
CAPARRA HEIGHTS, P.R. 00922 VIA MR. VANOVER

Breed PRINCESS No. 5 Age 7 WKS

Other Material

DE KALB 161 - 9wks + 3 days - Dixieland Pullets, Hazlet, Ga. 2251
11,000

PRINCESS - 7wks - INDIANA FARM Bureau Coop. Indianapolis, IND. 3834
11,000

OM10 - blood tinged mucous-trachea
abscess
Kidney

OM20 - blood tinged mucous-trachea

OM30 - greenish cast liver - scattered hemorrhagic
foci - air sac membranes cloudy

OM40 - air sac membranes thickened - scab-eyed

OM50 - ppt. hemorrhages liver

Diagnosis Colibacillosis, Resp Inf.

Reported. Date Dr. Stan Smith By Stan

3/000 A
LIVERS - 3 - Cili
- 4 - Cili
- 5 - Cili

SEGS
LIVERS 3-5 - No growth

Scab #4 frozen

Slides made & tracheas frozen
TRACHEA 1 -
2 -

N. Zoogranis Fungus-like

lney abscess - 1 - Cili

PM3D-1 ~~Heart~~ fair flesh
 our beginning to develop
 Spleen somewhat ENLARGED & mottled; lungs
 somewhat congested thyroid glands enlarged
 & hyperemic

	<u>Blood A</u>		<u>B. GREEN</u>
LIVER 2 -	Na granules	-	Na granules
LUNG 2 -	Hemolytic granules	-	Na granules
HEART 2 -	Na granules	-	Na granules
SPLEEN 2 -	Na granules	-	Na granules
LIVER 3 -	Na granules	-	Na granules
LUNG 3 -	" "	-	" "
HEART 3 -	" "	-	" "
SPLEEN 3 -	" "	-	" "

Department of Avian Diseases

Date 29-III-71 Accession No. 18098From Harold GrayAddress OAKfield, N.Y. 948-5146Breed Pheasants No. 3D Age 1 yr.Other Material Own hatch reared in pens under wire~~708~~ since weaners~~1000~~
open penJan - Vacc for Erysipels ABWAY Game Birds
Laying feed

no med

PMO - good flesh ova developing LIVER & spleen
somewhat enlarged & friable; thyroid
~~PMO~~ glands somewhat enlarged & hyperemic
lungs congestedPMO - good flesh; ova developing LIVER & spleen
somewhat ENLARGED & friable; lungs congested
Thyroid glands apparently normalDiagnosis Pulmonary EdemaReported. Date Summary 5/5 By ShBlood AG. GREENLIVER 1 - no growth - no growth
LUNG 1 - no growth - no growth
HEART 1 - hemolytic growth - no growth
Spleen 1 - no growth - no growthSBGSLHLS #1 - no growth
LHLS #2 - " "
LHLS #3 - " "

Cattaraugus

Department of Avian Diseases

18083

Date 29-III-71 Accession No. 18099
From Walter Makowski via Mr. A. Eckert
Address Freedom, N.Y.
Breed HAN No. 2D Age 14+ wks
Other Material Weidner Hatchery

PM10 - fair flesh; greenish cast liver; spleen
somewhat enlarged

PM20 - lt. wht; greenish cast liver; bone
marrow pale;

Diagnosis Hepatitis, Colibacillasis, Hepatitis
Reported. Date Summary 4-6-71 By Sh

Blood A.
LIVER 14 stagnant
2 - Coli.

BGB
1 - Neg.
2 - Pos.

R Furazolidone ✓
200 mgm / ten
for 7-10 days

Marshall's

Bldg. 6-9

CATTARAUGUS

Department of Avian Diseases

18100

Date 29-III-71 Accession No.

From Birdsfoot Acres via P. Newiser

Address Hinsdale, N.Y.

Breed Kimber 137 No. 4(10) Age 6 wks.

Other Material Marshall Bros Hatchery

95/11,700 floor Shavings Bronch new 2 wks AGWAY Amprol⁺

MAIEX's debarked @ 7 days
very severe reaction to vaccc 2 wks after vaccc.

PM1- fair flesh; large hematoma subcutaneous -
left leg; internal organs negative

PM2- fair flesh; diffuse enteritis anterior $\frac{2}{3}$

PM3- fair flesh diffuse enteritis anterior $\frac{1}{2}$
micro exam negative

PM4 Lt wht; hematoma $\rightarrow$ subcutaneous - left leg
intestines clear

Diagnosis Injury, Enteritis (not identified)

Reported. Date Summary/s By

SBGS

Int. 2-3 - NSG.

Marshall's
Eldg #1

Cattaraugus

Department of Avian Diseases

Date 29-11-71 Accession No. 18101
From Birdfoot Acres VIA B. Newsen
Address Hinsdale
Breed Kimber 137 No. 4 Age 6 wks & 2 days
Other Material Marshall Bros. @ 1 day
50/2200 floor shavings Branch new 2 wks Always - Amputated 3/26 pm
marks cleaved @ 7 dgs
Severe reaction to vacc

PM1 - Thin; diffuse enteritis entire length

PM2 - Lt. wht; diffuse enteritis anterior 1/3

PM3 - Lt. wht; diffuse enteritis with few white streaks anterior 1/2; oocysts E. acervulina

PM4 - fair flesh; internal organs negative

Diagnosis E. acervulina, Enteritis (not identified)

Reported.

Date

Summary 5/5

By

Sm
E

5/6/5
Tut Ali

✓

PM51 - fair flesh; liver, spleen & kidney enlarged
tumors intestine)

PM61 - Lt. wht.; liver, spleen, kidney, ovary &
Bursa of Fabricius enlarged; tumors - omentum
& intestine)

PM71 - thin liver, spleen, kidney & Bursa of Fabricius
enlarged; tumors omentum

CATHARAUGUS

Department of Avian Diseases

17975

Date 30-III-71

Accession No. 18102

From John Childs

via JAMES JORDAN (DRIVER PORTVILLE AGWAY)

Address Portville, N.Y.

Breed Kimber

No. 7D Age 20 wks 5 days

Other Material MARSHALL BRAS.

104 (7 - last 3 days)
45.00

Agway Growing Mash

PM10 - good flesh; ovary functioning; tumors - spleen large tumor - Bursa of Fabricius - ruptured - internal hemorrhage

PM20 - good flesh; large tumor - Bursa of Fabricius - hemorrhage - Bursa; kidneys enlarged

PM30 - good flesh; perihepatitis; peritonitis; ovary functioning

PM40 - wt. & liver, spleen, kidney & Bursa of Fabricius enlarged

Diagnosis Visc. Lymph. Colibacillosis

Reported. Date Oral to J Childs By Dr

Box A

- Livers - 1 - No growth
2 - No growth
3 - coli



Ppt

18103-4 / -

Cathartes

Department of Avian Diseases

SEE 18086

Date 30-III-71 Accession No. 18103

From LARRY ROSS via G. Barthel

Address Perrysburg

Breed H & N No. 4 (2D) Age 18 wks

Other Material WEIDNER

4200 SNOWDUST Branches 3/5 Grower
FLOOR New

Slight resp trouble on bottom ^{-2k} & 2nd floor

PM1D - dehydrated; fair flesh

PM2D - dehydrated; fair flesh

PM3DRA - (shot) good flesh; internal organs negative

PM4 - good flesh; internal organs negative

Diagnosis Dehydration

Reported. Date Summary 4-6-71 By Ln

Blood Samp
#4

slides - trachea #3 & #4

3 Top - marked - 4 1/2 wks
3 bottom - 8 1/2 wks

Chautaugua

Department of Avian Diseases

SEE 18085

Date 30-III-71 Accession No. 18104
From Leo Roman U.I.A. G. Barthel
Address Dunkirk, N.Y.
Breed H&N No. 6 Age 8 1/2 & 9 1/2 wks
Other Material WEIDNER FARMS
332 (360) floor sawdust Groneb uase
15,000 New 3/19 Grower
marek's

dumpy looking

1/10 PM1 - 0. thin; Diffuse enteritis entire length
1/10 PM2 - thin; Diffuse enteritis anterior 2/3
fair flesh; internal organs negative

bottom floor
PM1 - thin; Diffuse enteritis - anterior 2/3
PM2 - lt. wht.; scattered ulcers - intestines middle 1/3
PM3 - fair flesh; slight enteritis middle 1/3

Diagnosis Ulcerative enteritis

Reported. Date SUMMARY 4-6-71 By

SBGS
Top - Intest.
Bottom - Intest.

R. Furazolidone 7-10 days
Neomycin - 5 days
with H₂O

Genesee

Department of Avian Diseases

18098

Date 1-10-71 Accession No. 18105

From Harold Gray V.I.A. Sen

Address Oakfield

Breed PHEASANT No. 10 Age 1 yr

Other Material Own hatch in pens under wire
Since 3/29 1000 10% prod. Vacc for Jdm. Ensisp. AGWAY GAME BIRD

PMID - Very good flesh; ovary functioning
hemorrhages in lung; blood in mouth

Diagnosis Pulmonary edema

Reported. Date Summary 5/5 By [Signature]

Blood A
LIVER No growth
Spleen 1/4 mm x 1/2
Lung - Bacilli chains
Heart No growth

5/5/65
LLH - no growth



PM7 - U. thin mucosa intestine thickened

anterior $\frac{1}{2}$ oocysts *E. brunetti*

PM8 - U. thin diffuse enteritis - mucosa thickened
posterior $\frac{1}{2}$.

PM9 - U. thin; diffuse enteritis - mucosa thickened
anterior $\frac{1}{4}$ & posterior $\frac{2}{3}$

PM10 - U. thin; mucosa intestine thickened posterior $\frac{1}{3}$

Department of Avian Diseases

18089

Date 2-11-71 Accession No. 18106
 From Virgil Van Gorder 814-225-4872
 Address RD 2 Eldred, Pa
 Breed Kimber No. 10 (SD) Age 7 wks
 Other Material MARSHALL BROS.
72 7375 SAWDUST Grain new 14 days VACC AGWAY Chick Starter
Floor Amprolin H₂O

PM1D - U. thin diffuse enteritis - pronounced anterior 1/2; oocysts E. brunetti

PM2D - U. thin; diffuse enteritis pronounced anterior 1/2

PM3D - U. thin; diffuse enteritis pronounced anterior 1/2

PM4D - U. thin; diffuse enteritis pronounced anterior 1/2

PM5D - U. thin; diffuse enteritis pronounced anterior 1/2

PM6 - U. thin; ^{enteritis with} ulcers anterior 1/3 - mucosa thickened posterior 1/2; salpingitis oocysts E. acervulina

Diagnosis E. brunetti, E. acervulina, ulcerative enteritis

Reported. Date oral

By sn

R - High level excitostat
 Top dress litter
 Antibiotic may help

E

Department of Avian Diseases

Date 2-14-71 Accession No. 18107

From Robert ROUE 652-8657

Address 182 Mill St. E. Aurora

Breed SCWL No. 1 Age 2 yrs +

Other Material

30 mixed { 30 wr - 27 eggs/day (dest. 1 whk)
40 WL - 26 eggs/day (dest. 1 rock)
ABWAY PRODUCER & SCRATCH

QmID - Othin Lice - Salpingitis

Diagnosis Lice, Salpingitis

Reported. Date Oral By Ln

Blood Sample
1



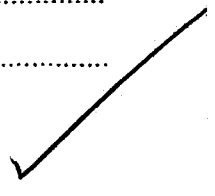

3 bottles which contained vaccine used.
Cultures on Blood Agar Plate:

#1 - mix - staph & coli

#2 - " " "

#3 - " ~~1~~ ~~2~~ "

PM8 subcutaneous edema; flaccid yolk

PM9 subcutaneous edema; flaccid yolk

Sensitivity

Subcut 8

Perit 7

five 129
100⁺

E

Department of Avian Diseases

Date 6-11-71 Accession No. -18108
From GLOR HATCHERY VIA Rich GLOR
Address LEWIS ROAD HOLLAND
Breed DE KALB No. 28 (6D) Age 1 DAY
Other Material Burr Hatchery Tunkhannock, Pa
Loss of 2 or 3 chicks / box
Dubbed ♀ & vacc w PABCOCK Subcutaneous vacc

PM1D subcutaneous edema; ruptured egg yolk

PM2D ruptured egg yolk

PM3D - liver pale

PM4D - ruptured egg yolk

PM5D ruptured egg yolk

PM6D - ruptured egg yolk

PM7 ♀ Subcutaneous edema; flaccid yolk

Diagnosis Coliform inf + Staphylococcus inf

Reported. Date Summary 5/6

By

Blood Agar

Subcutaneous 1D Staph
Per Fluor 1D "
" 2D "
" 3D cr

Sub #1 - Staph
Int fluid #1 - Staph + Coli
Yolk #1 - Staph
Sub #2 - Staph
Yolk #2 - Coli
Yolk #3 - Staph

SB65

Yolk #1 89 - Mix - Coli + Staph

✓

18109-2	1+
3	1+

Glor

ONTARIO

Department of Avian Diseases

18109

Date 6-14-71 Accession No.

From George Wells UFA R. Glor

Address CANANDAIGUA

Breed DE KALB No. 3 (ID) Age 13 mos.

Other Material Glor Hatchery B. Jones - coxarthrosis
16,000 4 CAGES Bronch Purina Pro-lay
2.0 75% Production Drop - on Terramycin
Now Taken to Ithaca last week - Hepatitis

PM1 Thin SCIATIC NERVES ENLARGED

PM2 - thin; VAGUS & SCIATIC NERVES ENLARGED
mottled liver; tumors heart

PM3 - lt. wht; ribs soft sternum pliable
fracture tibia right leg; mottled liver;
air sac membranes cloudy

Diagnosis Neural + Visc Lympho, Osteopetrosis (CLP), Hepatitis

Reported. Date Summary 5/6 By AGAR

Blood Samp
#2 & #3

BGB
1 Sus.
2 Pos.
3 Pos.

Blood AGAR

LIVER ID - no growth
2 - no growth
3 - no growth
Heart 2 - Hemolytic strain + rods

PM9D - Thin; Gizzard empty

PM10 NAVAL SCAB; caseous yolk; feed in gizzard

PM11 - Small; soiled feathers below vent; feed in gizzard

PM12 - ♂ internal organs negative; feed in gizzard

PM13 - internal organs negative; feed in gizzard

* All dead birds dehydrated

	<u>Blood</u>	
Yolk - 10	Coli -	
Per - 11	Coli -	
Per - 12	Coli + Proteins	
Per 13	Coli + Proteins	

<u>B. Green</u>
Coli
no growth
no growth
no growth

<u>SBGS</u>
Yolk 10 →
Coli.

cc-W. Weydman

ALLEGANY

Department of Avian Diseases

Date 7-11-76 Accession No. 18110
 From James Fitzpatrick VIA R. Forness
 Address Whitesville, N.Y.
 Breed Babcock R 305 No. 13 (9D) Age 5 days

Other Material Babcock Ithaca
~~50/200~~ 1st 3 days floor Purina Chik Starter
170 18,000 20.0125
marek's vacc few lumpy birds -

PM10A - NAVAL scab; food in gizzard
PM20 - NAVAL scab; caseous yolk; food in gizzard
PM30 - NAVAL scab; gizzard empty
PM40 - NAVAL scab; caseous yolk; food in gizzard
PM50 - NAVAL scab; caseous yolk food in gizzard
PM60 - NAVAL scab; feed in gizzard
PM70 - thin; gizzard empty
PM80 - thin; gizzard empty

Diagnosis Amphalitis, Sterneant

Reported. Date Letter 5/6 By SGS

Blood A
PER10 - Coli
Yolk 20 - Coli
Yolk 30 - Coli
Yolk 40 - Coli
Yolk 50 - Coli

B. Green
Coli
Coli
Coli
Coli
Coli

SGS
10 → 50 → Coli



Department of Avian Diseases

18105

Date 7-IV-71 Accession No. 18111

From Harold Gray

Address Oakfield

Breed Pheasant No. 10 Age 1 yr

Other Material own hatch

Since 4/1 40%
1000 PRODUCE

Away Game Birds

PMID- good flesh; ovary functioning;
 perihepatitis; Spleen enlarged-mottled;
 lungs congested

Diagnosis Pulmonary edema

Reported. Date Summary 5/5 By [Signature]

Blood A

Liver - no growth + no nodules
 Film - no growth
 Heart - Calc +
 Lung - Calc +
 Spleen - no growth

SBGS

LLHLS - NSQ
 Int - NSQ

Department of Avian Diseases

SEE 18107

Date 8-11-71 Accession No. 18112
From Robert Bove via Bill Doogan 652-8657
Address 182 Mill St. E. Aurora
Breed white rock No. 1D Age 11 mos.

Other Material

30 wk - 25 eggs
To mixers
Away Roscoe & Scott
1 Rooster - Resp problems

PMID - thin; Flaccid ova; air sac
membranes cloudy (dead lice on bird)

Diagnosis

Lice

Reported.

Date

Oct

By

Ln

Rf. Repeat treatment
for lice

P₂

Department of Avian Diseases

Date 8-IV-71 Accession No. 18113

From John Hartford VIA R. Ghor

Address W. Siler, Pa

Breed De Kalb No. 17(150) Age 7 days

Other Material Burr Hatchery - Tunkhannock, Pa
6300 CAGES marek's & Debeaked Tioga Mills

All severely debeaked & dehydrated

PM1 - thin; gizzards empty

PM2 - thin; gizzards empty

PM3D → 7D → gizzards empty

PM8D → 16D - dehydrated; food in gizzard

PM 16D & 17D - decomposed

Diagnosis severe debarking, dehydration, starvation

Reported. Date summary 5/17 By on

Blood A
 Liver 1 - No growth
 2 - No growth
B. Green
No growth
5665
 Levers 1 & 2 - No growth



PM6⁰⁷ - Lt. wht.; diffuse enteritis
- micro exam negative

CATHARAUGUS

Department of Avian Diseases

SEE 18101

Date 12-10-71 Accession No. 18114
From Birdshot Acres W.A. R. Newison ^{at home 12:00-12:30}
Address WINDDALE 716-557-2203
Breed Kimber 137 No. 6 Age 8 wk
Other Material Marshall's @ 1 Day ^{Amprol +}
65-5 post wk 7200 ^{Grand 2 sub} Agway Growing Mast
^{new marks} NEOMycin 6 DAYS
Amprol 5 DAYS
Mohasess 4 DAYS
Some new cases; 5% pale Droopy;

PM1 ^{4/15} fair flesh; enteritis with ulcers

anterior 1/3; bone marrow pale

PM2 ^{4/14} U thin; ^{small} Diffuse enteritis;

PM3 - U thin; small; Diffuse enteritis

PM4 fair flesh; slight Diffuse enteritis

Spleen enlarged

PM5 - fair flesh; Diffuse enteritis

Diagnosis Ulcerative enteritis

Reported. Date Summary 5/5 By Sn



E

Department of Avian Diseases

Date 9-10-71 Accession No. 718115
From A. J. MAZURAWSKI 683-7994
Address 4968 Clinton St W. SENECA
Breed Bantam No. 10 Age - 1 yr

Other Material

22 or 23 Wallenberg Scratch

good flesh; yellow nodules under
skin in facia (subcutaneous mites)

Diagnosis Laminosioptes cipticola

Reported. Date Oral 4/19/71 Tel By 



E

Department of Avian Diseases

Date 15-10-71 Accession No. 18116
From Mrs Daniel Clark
Address Ostrander Rd. E Aurora
Breed Goose No. Age 4 yrs
Other Material

fracture distal end of left
metatarsal

Diagnosis Fracture (Metatarsal bone)
Reported. Date Oral By Sh

✓

E

Department of Avian Diseases

Date 15-10-71 Accession No. 18117

From Richard Tally

Address South Rd Arcade 492-1747

Breed Cornish & W Rock cross No. Age 18 mos.

Other Material Morrison's Hatchery - N.J. @ 1 day
200 floor shavings ^{new 16-12} prod. 1/ day Agway Egg Producer
^{cracked}

lost 6 ducks this winter - stop eating
no equilibrium : 1 chicken - sneezes

PM 1D ♂ good flesh heart enlarged
flabby : ascites : lungs partially
congested : Liver somewhat enlarged
lymphoid(?) no dules - surface

Diagnosis Heart anomaly

Reported. Date anal By Ln

Blood A
Liver
Heart

SEGS
Litt no growth



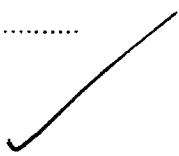

Re submitted 20-10-71

PM1 - 5758(1510)69 ♂ - marked loss of wgt.
Liver green; thick yellow
exudate - air sac inculdes intestine
micro exam negative (intestinal scraping)
PM2 681(70) ♂ - f.flesh; unsteady on legs
enteritis anterior 1/2 oocysts

Blood A
Liver 2 - No grunts
Heart 2 - No grunts

B. Green
No grunts
No grunts

Department of Avian Diseases

Date 16-10-71 Accession No. 18118

From Thomas Kowalczyk via wife 674-9169

Address 201 Union Rd W. Seneca

Breed RACING Pigeons No. 2 Age 2 yr ^{1 yr +}

Other Material. own hatch

48 in this lot (100 total) 24 or 25 young

1- can't walk (in both each set own)

Myzon in water treated with Piperazine

Tracheal Slide 1 - ^{micro} EXAMINE: Active for trichomonads (68/170)

2 - micro exam negative (5758/1510 '69)

Fecal smears of both birds

negative also

.....

.....

Diagnosis Paratyphoid 0

Reported. Date Summary s/k By SLR

BCS 1 (170) - No growth Blood A 1 6 Green Sal 2 SACS LAS 1 -

2 (69) - Sel L. insect 2- ? Sel. Ext 1 -
A - Soc 0 - ~~1~~ Sel. 147 -

Int2 -

281

E

Department of Avian Diseases

18090

Date 20-10-71 Accession No. 18119
 From WEIDNER FARMS DIA C. Barthel
 Address N. Collins
 Breed H&N No. 20 Age 6.5 wks
 Other Material

production dropping

PMO Fair flesh; Kidneys enlarged - urates
 urates liver & heart - flaccid ova

PMO Good flesh; fat; liver enlarged -
 yellow; large hematoma - rupture - internal
 hemorrhage & ovary functioning

Diagnosis Visceral gout, Fatty liver syndrome
 Reported. Date Summary 5/6 By Sh
2

Blood A

liver 1 -
 Heart 1 -
 Liver 2 - No growth
 Heart 2 - no growth

✓

LB4

E

Department of Avian Diseases

18091

Date 20-11-71 Accession No. 18120
 From WEIDNER FARMS via G Barthel
 Address North Collins, NY
 Breed W/AN No. 20 Age 76 wks
 Other Material WEIDNER
PRODUCTION DROPPING

PM10 - fair flesh Kidneys enlarged - urates
 urates liver & heart; ova developing

PM20 - mottled liver; flaccid ova; good flesh

Diagnosis Visceral gout, Stept. inf.
 Reported. Date Summary 5/6 By Ln

Blood A
 Liver 1 - no growth
 Heart 1 - no growth
 Liver 2 - Stept.
 Heart 2 - Stept.

✓

BR-8

E

Department of Avian Diseases

18051

18121

Date 20-IV-71 Accession No.

From Bert Weidner VIA G. Barthel

Address EDEN

Breed HAN No. 1D0⁺ Age 66 wks

Other Material WEIDNER

9♂ Last month Gressler NE-180 4 LB/T

Production Drop 2 wks ago

PMID⁺ thin liver mottled - Cirrhotic
 Caseous necrotic nodules spleen

Diagnosis Strep inf, & Staph inf

Reported. Date Summary 5/6 By Sn

Food A
 Liver - Strep
 Heart - Strep & Staph

GR 10

Department of Avian Diseases

Date 20-IV-71 Accession No. 18122
 From Bert Weiner VIA C Garthel
 Address EDEN
 Breed H&N breeders No. 2 D Age 5 wks
 Other Material Weidner's
General check mask vacc Starter nt-18p
floor stays dry ndr

PM1D - mucous trachea ; lungs congested

PM2D - mucous trachea ; lungs congested

Diagnosis No Diagnosis
 Reported. Date Summary 5/6 By Sn



A6

E

Department of Avian Diseases

18095

Date 20-IV-71 Accession No. 18123
From ~~BE~~ WEINER VIA G. Barthel
Address EDEN
Breed H&N No. 1D Age 6 wks
Other Material WEINER
Hoop stays dry mass. wacc. Starter NF-180
Widom

PMID - Smothered lungs congested

Diagnosis Smothered
Reported. Date Summary 5/6 By 



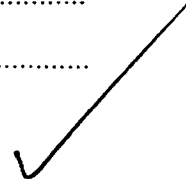

Department of Avian Diseases

Date 20-10-71 Accession No. -18124
 From SANDERS Egg Farm via H. Stevenson
 Address SUGAR GROVE, Pa.
 Breed Babcock B-305 No. 6 Age 7 wks

Other Material Babcock Ithaca Co 1 day
~~250 - 35-40/wk~~ SHAVINGS + NE & French - 4 days 4 wks Pyrim. 0.125
15,000 floor chick starter Am. prot.

General Check

PM1 - lame; fair flesh; cecum & sciatic nerves
enlarged

PM2 - thin; sm. diffuse enteritis anterior 1/3 - micro exam neg
caseous unabsorbed yolk

PM3 - fair flesh; internal organs negative

PM4 - Small & thin; gizzard enlarged full of fibrous
material enteritis posterior 1/2 - cecum E. coli

PM5 - Small & thin; caseous case ceca necrotic mucosa
micro exam negative

Diagnosis Neur. lympho, E. acervulina

Reported. Date Summary 5-5 By Sn

SGGS

Yolk 2 - diagnosed



Pm5 - N.F. mites; thin; bumblefoot; internal bursitis

Pm6 - N.F. mites; thin; Salpingitis & peritonitis

1*	18125-5	-
	6	-

Chautauqua

Department of Avian Diseases

Date 20-10-71 Accession No. -18125
 From SANDSTROM Egg Farm VIA Al Stevenson
 Address Ashville, N.Y. 7-3-8346
 Breed Rabcock R 305 No. 6(40) Age 5 weeks
 Other Material Rabcock - J. Fitzpatrick - Grower
3000 79% in wks 8 Broncho
20,000 69% prodic /cases New or
(Terra) Paramecin in No cases Purina Pro-Lay - Mild
weekend

PM10 - thin: liver, spleen & Kidney enlarged
PM20 - thin: Vagus ^{nerves} enlarged lymphoid tumor
heart & Kidney N.F. mites

PM30 - thin: N.F. mites - liver, spleen, Kidney &
ovary enlarged

PM40 - 1 flesh: N.F. mites liver, spleen enlarged
Salpingitis; long bones thickened

Diagnosis N.F. mites, Hepatitis, Neural & Visc Lymphs, Osteopet
Salpingitis, Bumblefoot

Reported. Date Letter 5/17 By [Signature]

Blood SAM P
#5 & #6

Blood A
liver 5 - Nagamts
Heart 5 - " "
liver 6 - " "
Heart 6 - " "

RCB
5 - Positive
6 - NEGATIVE

Blood A
Liver 2 -
2 sec -
Spleen 2 -

B. Green
2 sec
2 sec
2 sec

Department of Avian Diseases

SEE 18118

Date 20-10-71 Accession No. 18123
 From Thomas Kowalczyk via wife
 Address 201 Union Rd. 674-9169
 Breed RACING PIGEONS No. 20 Age 12-20 Days
 Other Material OWN hatch
24-25 young myzon in H₂O

PMID - 7/12 - liver enlarged; necrotic foci;
 caseous exudate - air sac; spleen &
 kidney enlarged; abscess - lung

M/20 4/19 - pericarditis perihepatitis
 liver enlarged necrotic foci;
 spleen & kidney enlarged

Diagnosis Paratyphoid, Aspergillosis

Reported. Date Summary 5/5

By

Blood A
 LIVER Sect 1 -
 Sect. 1 -
 LUNG Sect 1 -

B. Green
 del
 del
 del +

SEGS
 L₁L₂1 -
 L₁S₂2 -
 Tnt 1 -
 Tnt 2 -

J. B. P.
 L₁L₂1 - Mold.



intestine thickened anterior 2/3
micro exam negative

DM3 0 thin; diffuse enteritis

marked Crow - more noticeable

CATHARAUGUS

Department of Avian Diseases

Date 20-IV-71 Accession No. -18127

From HOWARD CONVERSE VIA C. BARTEL

Address FRANKLINVILLE, N.Y.

Breed CHN No. 6 Age 9 wks

Other Material WEIDNER

14,000 CROWDING 11 SAND DUST NEW & BROCK 8 WKS MARKS WACC GROWER NIDRATOR

lumpy & pale

UPSTAIRS

PM1 - lt. wht: Diffuse enteritis: micro exam neg.

PM2 - V. thin: mucosa intestine thickened with
ulcers entire length

PM3 - thin: Diffuse enteritis entire length

DOWNSTAIRS

PM1 - V. thin Diffuse enteritis with ulcers

PM2 - V. thin, Diffuse enteritis: mucosa →

Diagnosis Ulcerative enteritis

Reported. Date Summary 5/6 By Sm

Antibiotic
or Fung. ✓

18128-2	1+
3	1+

Fatty Serum

Department of Avian Diseases

Date 21-IV-71

Accession No. 18128

From MRS ANNA WILL

VIA J. CHRISTIANSEN

Address HAM RD. CAKFIELD

948-6662

Breed Kimber

No. 3(10) Age 10 mos

Other Material MARSHALL'S @ 20 wks

4/wk

4/CAGE

63%

Bronch

new score AGWAY 16%

GRADUAL PRODUCTION DEOP

PM1 DRA Thin; part of soft shelled egg in abdominal cavity; soft shelled egg in oviduct

PM2 - good flesh; pale comb; mottled liver; ovary functioning

PM3 - fair flesh; pale comb; greenish cast liver; yellow exudate abdominal cavity; ovary functioning; catarrhal enteritis

Diagnosis No Diagnosis (Possibly Hepatitis)

Reported. Date Summary 5-5-71 By

BLOOD AGAR

LIVER 2 - no growth
HEART 2 - no growth
LIVER 3 - no growth
HEART 3 - no growth

BGA

2 - NEG
3 - NEG

BLOOD SAMP

203

Sh
Z

18/29.-3	-
4	-
5	PPI

FATTY SERUM

ALLEGANY

Kreher.

Department of Avian Diseases

18059

Date 21-IV-71

Accession No. -18129

From J. m. Rickettson

VIA J. Christiansen

Address Houghton, N.Y.

Breed Bantock R 300

No. 5/20 Age 38 wks

Other Material KREHER @ 20 wks - S Hawley (Grouper)

100/wk
14,000

3/CAGE

80%

75.7

PRODUC

AWAY 18%

hameness

Gronch

New UACC

PM12 - U. thin: VAGUS Nerves, liver, Kidney & proventriculus enlarged; lymphoid tumors - heart

PM20 - U. thin: lymphoid tumors omentum

PM3 - U. thin: VAGUS Nerves & proventriculus enlarged

PM4 - fat flesh: Ovary functioning mottled Liver catarrhal enteritis

PM5 - Lt wht lymphoid tumors liver, spleen, Kidney & heart; catarrhal enteritis

Diagnosis Neural & Visc Lymph (Hepatitis?)

Reported. Date Summary 5-5-71

By

Blood Samp

3, 4, 5

Blood A

Hearts 1 - Hemolytic
2 - "
3 - No growth
4 - "
5 - "

RGB

4 - Bus.
5 - Nec.



	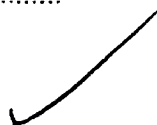 18130 GREEN RC	-
1+	LC	-
1+	BC	1+
1+	RED RC	-
1+	LC	-
Ppt	BC	-

L32

E

Department of Avian Diseases

18103

18104

Date 21-10-71 Accession No. 18130
 From WEIDNER FARMS U/A G Barthel
 Address North Collins, NY
 Breed H&N No. 6 Age (22 1/2 wks)
 Other Material MARKERS
NEW BRANCH / VACC LAYER I - NO MED
ROSS - GROWER RED / 4000 - 22 wks
Rowley - GROWER - GREEN - / 5000 - 23 wks
PM1 - ova beginning to develop
PM2 - ova beginning to develop
PM3 - ova beginning to develop

Diagnosis Immature - PLO susceptible

Reported. Date Summary 5/6 By Sn

Blood Sample
 Rowley - Green RC -
 RC -
 RC -
 RC -
 Ross - RED RC -
 RC -
 RC -

✓

1+	18131-Pink	RC	H
ppt		LC	H
1+		BC	ppt

slightly fatty

BR 8

Department of Avian Diseases

18121

Date 21-10-71 Accession No. 18131
From Bert Weidner VIA C Garthel
Address EDEN, N.Y.
Breed HAN BREEDERS No. 3 Age 66 wks
Other Material WEIDNER
Gressler Produce Down some mortality BREEDER II

Diagnosis PPLO susceptible
Reported. Date Summary 5/6 By Sn

Blood Smear
PINK LC
RC
EC



1+	18132	Yellow	1	-
1+			RC	-
			LC	-

Slightly fatty serum

BR 9

E

Department of Avian Diseases

Ser 18063

Date 21-10-71 Accession No. 18132
 From WEIDNER, Bert via G. Barthel
 Address EDEN, N.Y.
 Breed H+N FREEDERS No. 3 Age 5/wks.
 Other Material WEIDNER TIRMS
BRESSLER BREEDER II

PML - U. thin; long bones thickened; internal
ORGANS NEGATIVE

Diagnosis PPLO susceptible, Osteopetrosis
 Reported. Date Summary/G By Sn

Gloss Samr?

Yellow RC
 LC

" # 1



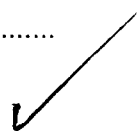

22-10-77
White owl - 1 yr. old (7048268)

2 mos. → Ted Rocky (given by)
No treatment

Separated from others.

Pm1 ♀ air flesh; sm white spots - mouth; mucosa crop
rough - micro exam ^{Positive} ~~negative~~ for trichomonads - mouth
mucosa intestine thickened anterior 1/3

Blood A
LIVER - ~~Staph~~
HEART - No growth.

G GREEN
LIVER - ~~no growth~~
HEART - No growth.

SBCS
L.H. -
Int -

SABOUR
CROP - ~~NSC~~
Int. - ~~NSC~~

Department of Avian Diseases

Date 21-10-71 Accession No. -18123
From HoJNACKI, John 822-5880
Address 85 COCHRANE CREEK TOWABA
Breed RACING Pigeons No. 3-1 Age 2-1yr
Other Material OWN hatch

130 4 lofts - 35 each williamsville, N.Y. 0 mills
~~Some~~ PIPERAZINE, Emtryl, Sulmet - last 2 days
Some birds vacce for Pox 1 yrs only
Some sores on roof of mouth mostly FLYING LEFT
95% FERTILITY - good Production

Small white lesions roof of mouth -
all 3 birds micro exam on two
negative for trichomonads

Diagnosis Trichomoniasis (~~Trichomonas~~)

Reported. Date Real By Sh

Department of Avian Diseases

Date 21-IV-71 Accession No. 18134
From MRS ANDRES 652-8952
Address _____
Breed PEACOCK FECAL SPECIMEN No. _____ Age 11 yrs
Other Material _____

Diagnosis Negative
Reported. Date April 1st By [Signature]

SBS
Nagant



Mary Ph. L. Wassworth

WAYNE

Department of Avian Diseases

Date 21-10-71 Accession No. -18135
From Wegman Farms VIA Rich Glor
Address Walcott, N.Y. 315-594-2906
Breed D. Kalb No. 6(40) Age 9 wks
Other Material Glor Hatchery
⁹⁰⁰ 31,500 20/CAGES Purina Grower ^{ac med}
harmeness 30-35 less marks Ground 15 day
New 6 wks

PM10 - fair flesh necrotic lesions liver. spleen
enlarged

PM20 - fair flesh necrotic lesions liver

PM20 thin & small ascites; heart enlarged - flabby

PM4 good flesh; lungs congested

PM5 - thin & small hocks enlarged; yellow exudate

PM6 - same 20/OK 21 - fair flesh; internal organs neg.

Diagnosis

Staphylococci arthritis, + spp.

Reported

Date Summary MA/7, 71

By

[Signature]

Blood A

Hock rt 5 -

Left 5 -

LIVER 1 -

2 -

Staph
Staph
N. gonorrhoeae
Staph

Department of Avian Diseases

Date 21-10-71 Accession No. -18133
 From Pat Castricone via R Chor
 Address EDEN, N.Y.
 Breed DE KALB No. 40 Age 29 wks
 Other Material Chor Hatchery GROWER B. JONES - Cohasset
~~1/2 week~~ 3,000 3/ CAGES 78% produce Purina 18% Pro-Lay
ventilation? Some Harms new Uacc NE-180-4165/T
Still on

PM10 - thin: Liver & Kidney enlarged

PM20 - thin: lymphoid tumors liver, omentum
and Bursa of Fabricius

PM30 - U thin: Tumors liver & Kidney

PM40 - U thin: enteritis? micro exam negative
right sciatic nerve enlarged

All 4 birds were destroyed

Diagnosis Neural Visceral Lymphoma

Reported. Date Summary 5/17 By Ln



ONTARIO

Department of Avian Diseases

Date 21-10-71 Accession No. -18137

From Leonard Struik VIA R GLOR

Address Phelps, N.Y.

Breed DE KALB No. 20 Age 40 wks

Other Material GLOR Hatchery @ 10³ wks Growers SPANG & J. HARTFORD
1000 5/CAGES 79% PRODUC. PURINA PRO-LAY 18%
mites - have been sprayed BRONCH NEW VACC

PMID - mites ; thin ; prolapse ; vent
traumatized

PMAD - mites good flesh ; ribs soft ; sternum
pliable ; ovary functioning

Diagnosis N.F. Mites , Prolapse , Osteoporosis (CLF)

Reported. Date Summary 5/17 By Sn

✓

18138	1	-
	2	-
	3	-
	4	-

MARKED → UPSTAIRS

CH
CATARAUGUS

Department of Avian Diseases

18127

Date 22-10-71 Accession No. 18128
From HOWARD CONVERSE VIA G. BARTHEL
Address FRANKLINVILLE, N.Y.
Breed H&N No. 4 Age 9 wks 2 days
Other Material WEIDNER HATCHERY
14,000 Floor SAWDUST NEW BRANCH 8 wks GROWER NIDRATUR
MARKS

exam 5/6
Tot
PM1 - 1st wht diffuse enteritis; mucosa intestine thickened
PM2 - thin mottled liver, marked enteritis micro exam negative
PM3 - 1st wht diffuse enteritis
PM4 - thin.

Diagnosis

Enteritis (not identified)

Reported. Date

Summary 5/6

By

Am
2

Blood SAMP

1, 2, 3, 4,



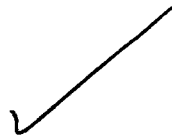

10/29	UBC	-
	NC	-
	MCC	-
	AC	-

MARKED → 18 WKS
UNMARKED → 17 WKS

CATHARANGUS

Department of Avian Diseases

18083

Date 22-IV-71 Accession No. 18139
From WALTER MAKOWSKI VIA G. BARTEL
Address FREEDOM, NEW YORK
Breed H & N No. 4 Age 18 WKS
Other Material WEIDNER HATCHERY
21,875 20/CAGES BRONCH, 8 WKS
NEW, 14 WKS
MAREK'S

Diagnosis PLO susceptible

Reported. Date Summary 5/17 By Sm

Plas Stamp

RC, LC, BC, NC
PINK BANDS

Blood A
Liver 3
Heart 3

G Green
Liver 3
Heart 3-

~~8665~~
271

Wyoming

Department of Avian Diseases

Date 26-10-71 Accession No. 18140

From MR. ALBERT DEGENFELDER VIA MR. FALLY

Address RT 98 ARCADE, N.Y. 609-451

Breed GOLDEN SEX LINKS No. 8D Age 10 mos

Other Material GARRISON ⁶⁰⁹⁻⁴⁵¹⁻¹³¹⁴ HATCHERY BRIDGETON, N.J.

¹¹⁰⁰
1600 Floor AGWAY CASH MAKER Bks

PM1D - Lt wht Liver spleen & Kidney enlarged
mucosa intestine thickened

PM2D - fair flesh; peritonitis

PM3D - fair flesh; Kidneys enlarged - full of urates

PM4D - thin; Liver, spleen & Kidney enlarged

PM5D - U thin; VAGUS & Sciatic nerves enlarged. ^{Tumor} proventriculus

PM6D - U thin; Tumors Liver & Spleen

PM7D - U thin; VAGUS NERVES enlarged

PM8D - U thin; tumors urinary & omentum & proventriculus

Diagnosis Neural & Visceral Lymphs, Colibacillosis

Reported. Date Letter 5/17

Blood AGAC

B Green

By

SBGS

LHS 1-

LHP 2-

Liver 1D -
Heart 1D -
Spleen 1D -
Liver 2D -
Heart 2D -
Per 2D -

Jones	-
Gloria ♂	1 ^r

Steuben

Department of Avian Diseases

Date 23-11-71 Accession No. -18141
From Bernard Jones U/A P. G. LOR
Address Cohocton, N.Y.
Breed De Kalb 161 Breeders No. 1 Age 22 wks
Other Material Ghor

13000

Little mortality - only ♂ sick

PM 10 - Thin; Kidneys enlarged & pale;
heart enlarged & flabby

Diagnosis

Heart anomaly

Reported.

Date

Summary 5/7

By

SL
2

✓

Typed at Paracolony ARIZONA 8/18/71
E

Department of Avian Diseases

Date 26-IV-71 Accession No. 18142
From GERALD F. POLCYN 937-6860
Address S-751 - FOUR ROD RD. ALDEN, N.Y.
Breed Turkey picked up from No. 1D Age 2 wks + 2 days
Other Material PINE Creek Turkey Hatchery Holland, Mich.
1/25 Stays DRY suspended floor Griggs & Ball Turkey Starter
right eye closed 2 days before death

PMID - white exudate right eye
pericarditis exudate air sac membranes
caseous unabsorbed yolk

Diagnosis Paratyphoid

Reported. Date

By

Blood A
eye
Liver
Vent

B Green
eye -
Liver -
Heart -
Yolk
AS. -

SGGS
EYE -
L.H. -
Yolk -

Chautauqua

Department of Avian Diseases

Date 27-11-71 Accession No. 18143

From ROGER VINCENT VIA GUY CUPPS

Address RD 4 - JAMESTOWN 716-484-8581

Breed BABCOCK B 300 No. 2 Age 15 mos.

Other Material BABCOCK @ 20 wks

1% drop in production 300 3 CAGES 50% brood PRODUCE new LAY AGWAY 16%

15% drop in production

PM1 - fair flesh; ribs soft sternum pliable; mottled

liver; ovary functioning; catarrhal enteritis

PM2 - fair flesh; ribs soft sternum pliable mottled

liver - hematocysts

Diagnosis Osteoporosis CLF

Reported Date Letter 5/7 By [Signature]

Blood Samp 1#2

BCE 1 - NEGATIVE 2 - NEGATIVE

Rf Oyster Shell

pp⁺

18144	1	1 ⁺
	2	1 ⁺

Chautauqua

Department of Avian Diseases

Date 27-11-71 Accession No. 18144
From ROGER VINCENT VIA Guy CUPPS
Address R.D. 4 JAMESTOWN 716-484-8581
Breed Babcock B 300 No. 2 Age 12 mos

Other Material Babcock @ 20 wks
170/month 65% 3/cage Brand
2000 PRODUC NEW ABWAY 16%
15% EGG PROD. Drop

PM1 - fair flesh ribs soft sternum pliable
mottled liver with several old hematoxysts; ovary functioning
AIR SAC MEMBRANES somewhat cloudy
PM2 - fair flesh; ribs soft; STERNUM pliable; greenish
cast liver few hematoxysts; ovary functioning
AIR SAC MEMBRANES cloudy

Diagnosis Osteoporosis (CLF)

Reported. Date Letter 5/17 By Sm
Blood Samp BEB
1 & 2 1 - NEGATIVE
2 - NEGATIVE
Rx Oyster shell.

1+	18145-2	1+
ppt	white	1+

Serum quite fat

1st road
West house

MONROE

Department of Avian Diseases

Date 27-11-71 Accession No. 18145
From Summit Ridge via J. Christiansen
Address Hilton

Breed H&N No. 2 Age 9 mos.

Other Material VEDDER - FRANKLAUville WEIDNER
13 - Last 9 days 9/ BRONCH @ 20wks
4900 LACE New FAULT PO ANCE AWAY 18% NF-186 4114

Produce - 75% drop 5% last week

PM1 - white band OVARY func caseous
unabsorbed yolk adhering to gizzard

PM2 - fair flesh ; ovary functioning

Diagnosis Hepatitis (1110 susceptible)

Reported. Date Summary 5/17 By Sy
Blood Samp BGE SBS
white, #2 1 - Positive Yolk NSR
2 - Negative

ppt	18146	1	1 ⁺
ppt.		2	2 ⁺
		3	2 ⁺

BROODER
CAGE HOUSE

MONROE

Department of Avian Diseases

12988

Date 27-IV-71 Accession No. -18146
From Summit Ridge U/A J. Christiansen
Address Hilton
Breed H&N No. 3 Age 10 mos.

Other Material WEIDNER @ 20 WKS - WEIDN.
87% 5 mos 24/CAGE 50% BRONCH NEW FOWL POX BOWS AGWAY 18%
2600 off wt - 180
4/23

Produce never reached 75%

Some lameness; border line hysteria
PM1 fair flesh; OVARY FUNCTIONING; slight CATARRHAL
ENTERITIS

PM2 - fair flesh; molting; long bones thickened

PM3 - fair flesh; few hematocysts liver, ovary functioning
air sac membranes cloudy;

Diagnosis Osteopetrosis, Hepatitis, (Hypovitaminosis)

Reported. Date Summary 5/12 By SN

Blood Samp
1, 2, 3

BGG
1 - Suspicious
2 - Positive
3 - Positive

SGGS
Int NSB

Department of Avian Diseases

18062

Date 27-10-71 Accession No. 18147

From JOSEPH MYERS

Address 1922 Sweet Rd E. Aurora 652-2122

Breed Am. White x Cornish x RIRED No. 10 Age 8 wks

Other Material PARKS POULTRY FARM - ALTOONA, PA

104 SHAVINGS NO VACC NO WAY PRACEMAKER

2 NAME

PMID - Good flesh; lungs congested heart somewhat ENLARGED

Diagnosis Staphylococcus inf.

Reported. Date Oral By Sn

Blood AGAR
HEART - Staph
LIVER - Staph



PMS - Good flesh; PPT. hemorrhages Liver
mucous trachea; AIR SAC membranes cloudy
OVARY functioning; CATARRHAL ENTERITIS

18148-3	1+
4	-
5	-

Serum somewhat fat

Serum somewhat fat

Marshall's

LIVINGSTON

Department of Avian Diseases

17910

Date 27-11-71 Accession No. 18148

From GEORGE Foote 468-5928

Address NUNDA, New York

Breed Kimber No. 5 (20) Age 60 WKS

Other Material Marshall's @ 15 WKS

1000 10,000 60% 40% 6/CAGES EGG SIZE DOWN (dropped 1400 eggs) BRONCH New, see NGWAY Nu CASHMALLER 16% + OYSTER SHELS FEED CHANGED 1 month AGO 12% 16% Protein

PM1D - U thin LARGE lymphoid tumor Bursa of Fabricius tumors omentum & OVARY; AIR SAC MEMBRANES cloudy

PM2D - thin; tumors pectoral muscle

PM3 - Good flesh; fat; ppt hemorrhages liver; ovary functioning; CATARRHAL ENTERITIS

PM4 - Good flesh; fat; ppt hemorrhages liver; ovary functioning CATARRHAL ENTERITIS

Diagnosis Visc Lympho, Hepatiti (Pflv susceptible)

Reported. Date Oral Test By Sir

Blood Samp #3,4,5 3- Positive 4- Negative 5- Positive

Department of Avian Diseases

Pa

Date 27-10-71 Accession No. 18149 MGR. Ken Rogers
 From RAY SPONG via CHARLES BLACK Coudersport
 Address AUE B. COUDERSPORT, Pa. 1-814-274-9695 AGWAY
 Breed No. 2 Age 2 wks. or monthly
 Other Material CHARS HATCHERY
68.00 N.O. MED. F. 520

PM1 - Lt. wht. : diffuse enteritis anterior $\frac{1}{3}$
 posterior $\frac{1}{4}$: oocysts E. brunetti

PM2 - Lt wht. : diffuse enteritis entire length

Diagnosis E. brunetti

Reported. Date Nov - note

By LS

Rf Treat for Cocc
Note given to Mr Black

Wyoming

Department of Avian Diseases

Date 27-10-71 Accession No. 18150
From MR. FAHY
Address South Rd. ARCADE 492-1247
Breed Muscovy Duck No. 10 Age 9 mos
Other Material OWN Hatch
17/1yr outside CRACKED CORN +
Seemed okay AGWAY LAYING MASH

PMID ♀ Lt wht. ulcer base of tongue;
heart somewhat enlarged; lungs
partially congested enteritis anterior 1/4
micro exam negative

Diagnosis No Diagnosis
Reported. Date Real By [Signature]

Blood AGAR

Liver -
Heart -

SBGS
Int - 1150

✓

Pm8 - Lt. wht.; ulcers intestine & ceca
enteritis with white streaks anterior 1/2
numerous oocysts E. aceroulina

Pm9 fair flesh; internal organs negative

Pm10 - Thin; Slight diffuse enteritis

Pm11 - Lt. wht.; mucosa intestine thickened anterior 1/2

Pm12 - Lt. wht.; Diffuse enteritis - few white streaks

Department of Avian Diseases

Pa

18124

Date 28-10-71 Accession No. 18151
 From SANDERS Egg farm U.I.A. N. Stevenson
 Address SUGAR GROVE Pa
 Breed Babcock @ 30s No. 12(4D) Age 8wks

Other Material Babcock Ithaca @ 1 DAY
 15-16/10/71 15,000 SHAVINGS NC - Bred 40 days 4 wks 0/25
floor mark's vacc Chick Starter

PM10- Lt wht. Abscess lungs; plaques
Air sac membranes

PM20- fair flesh; Abscess lungs

PM30- thin; ulcers intestine & ceca

PM40- Lt wht; Abscesses lungs; perihepatitis

PM5- Vagus & Sciatic NERVES ENLARGED

PM6- ^{light} VAGUS NERVES ENLARGED

PM7- thin; internal ORGANS NEGATIVE

Diagnosis Neurolympho, Ulcerative enteritis, E. aeruginosa
& Aspergillus

Reported. Date Summary 5-5 By SH

SABOUR
Lungs 1- mold
IR SAC 1- mold

SBGS
Lungs - NSG

Rx Antibiotic in H₂O
or Fumic in Feed
Then Ampicil in H₂O for 2-3 days

Wayne

Department of Avian Diseases

18135

Date 28-10-71 Accession No. 18152

From WEGMAN FARMS LIA B. G. LOR

Address Walcott, N.Y.

Breed De Kalb 161 No. 4(10) Age 10 wks

Other Material GLOR Hatchery
60-80/week 30,000 20/cage Broncho new 15 day 6 wks more's care PURINA Grower

PM1D - Uthin lymphoid tumors liver, kidney
& proventriculus

PM2 - thin caseous unabsorbed yolk adhering
to proventriculus kidneys enlarged

PM3 - thick internal organs negative

PM4 - thin vagus nerves enlarged & sciatic
nerves enlarged

Neural
Diagnosis Visc Lympho

Reported. Date Summary 5/7 By Ly

Cult SRCs ent
~ N. S. C.
week 2-

✓

WAYNE

Department of Avian Diseases

Date 28-10-71 Accession No. -18153

From ~~Arbor Acres~~ Wegman farm VIA B Glor

Address

Breed ~~De Katt Moor~~ Acres^{#26} No. 6(40) Age 36 wks

Other Material

27.1.72 30,000 4/CAGE BROCH NEW UACC Purina P. L. 15%
NO MARKS

PM1D - 1 thin : liver & kidney ENLARGED : tumor Bursa
of Fabricius

PM2D - 1 thin : liver & kidney enlarged

PM3D - 1 thin : liver & kidney enlarged : lymphoid
tumors

PM4D - 1 thin : liver & kidney enlarged

PM5D - 1 thin : liver & ovary enlarged : lymphoid
tumors omentum & Bursa of Fabricius

Diagnosis Visceral Lympho

Reported. Date summary 5/7 By shy

Top Floor

Wyoming

Department of Avian Diseases

Date 3-V-71 Accession No. 18154

From ELIOT DODGE 535-7502

Address 2040 CREEK RD. Aftica

Breed BABCOCK B 300 No. 13(6D) Age 2 wks

Other Material BABCOCK - Ithaca @ 1 DAY

~~40-27-23~~ 27 16,000 27 CAGES BRONCHY NEW LAST WED. AWAY CAGE CHICKEN

1st floor little or no mortality of cages

PMID-6D All birds with toes injured

1 with laceration of skin: crop area

2 with lungs congested

PM7 - dehydrated: internal organs negative

PM8 - dehydrated: internal organs negative

PM9 - internal organs negative

PM10 - " " "

PM11 - " " "

Diagnosis Dehydration, Toe picking

Reported. Date Oral By for

Rx REDUCE LIGHT

✓

1894

CATTARAUGUS

Department of Avian Diseases

18114

Date 3-V-71 Accession No. 18155
 From BIRDSTOCK ACRES
 Address HINSDALE
 Breed KIMBER 137 No. 7 (20) Age 11 wks + 3 days

Other Material MARSHALL'S @ 1 DAY
~~2200~~ SHAVINGS CRACKED NEW 2 wks
floor marks
cleared & relays

PM10 - V. thin; soiled vent feathers; hocks enlarged

PM20 - V. thin; soiled vent feathers; hocks enlarged

PM3 - fair flesh; vagus & sciatic nerves enlarged

PM4 - fair flesh; tumor pectoral muscle

PM5 - lt. wht; sternal bursitis hocks enlarged;

Spleen & Kidney ^{somewhat} enlarged

PM6 - thin; hocks enlarged; spleen somewhat enlarged

PM7 - V. thin; dehydrated; vent feathers soiled; diffuse enteritis

Diagnosis Neurolymphoma, lymphoma, Staphylococcus

Reported. Date Summary 5/5 By E

Blood A
4 wks 3 - NSR
4 - "
5 - "
6 - "
7 - "

Blood A
Hocks - 15 - NSR
R 6 - "
L 7 - Staph



PM5 - Lt. wht., marked diffuse enteritis
few ulcers posterior 1/4; micro exam negative

PM6 - Lt. wht. tender beak, slight diffuse enteritis;
ascaris; spleen enlarged

Department of Avian Diseases

18100

-18153

Date 3-V-71 Accession No. 18153From Birdsfoot AcresAddress HinsdaleBreed Kimber 137 No. 6 (2D) Age 11 wksOther Material MARSHALL'S @ 1 DAY151 3 days SHAWING BRONCH 12 wks11, 200 FLOOR NEW MARKSdeceased 7 daysbirds wormed 5 wks ago: Neomycin since ThursPM1D - fair flesh: lungs congested - smothered(pectoral muscles fish colored)PM2D - U thin: VENT feathers soiled: diffuse enteritismicro exam negativePM3 - f flesh: left hock enlarged: thick exudate:internal organs negativePM4 - thin both hocks enlarged with exudateinternal organs negativeDiagnosis Ulcerative enteritis, Ascariids, Synovitis, Septic arthritisReported. Date Summary 5/5 By [Signature]

Blood A

- RS 1/4/3 -

Left 4 - NSA

RT 4 - NSA

Blood A

Hearts 3 - NSA

4 - "

5 - "

6 - "

Rx Tetracycline

18157-4	-
5	-
6	-

Department of Avian Diseases

Date 3-V-71 Accession No. -18157
 From Birostost-Acres
 Address Hinsdale, N.Y.
 Breed Kimber No. 6 (3D) Age 24 wks

Other Material 8/Day 2 wks +
6/100 Had. Staph. inf. when 1-2 wks old.

PM1st - thin: STERNAL bursitis; peritonitis; ^{Left hock} enlarged exudate.

PM2nd - thin: AIR SAC membranes thickened with yellow exudate.

PM3D - V thin: VAGUS & Sciatic NERVES enlarged.

PM4 - thin: liver, spleen & kidney enlarged; air sac membranes cloudy.

PM5 - V thin: sciatic nerves enlarged; kidneys enlarged.

PM6 - thin: long bones thickened; kidneys enlarged.

Diagnosis. Neural & visc. Lympho., Osteopetrosis, Staphylococcus

Reported. Date 5/5 By SN

BLOOD AGAR
 PART 1 - Hemolytic Staph 4, 5, 6
 2R 1 - Hemolytic Staph
 PART 2 - Hemolytic Staph
 R 2 - Hemolytic Staph

BLOOD AGAR
 PART 4 - Hemolytic Staph
 5 - No growth
 6 - no growth

R/F. Furazolidone
 or Aureomycin

18158-1	-
2	-
3	-
4	-
5	-
6	-

Steuben

Department of Avian Diseases

Date 3-V-71 Accession No. -18158

From BERNARD JONES U.A. P. GLO

Address Cohocton

Breed DEKALB 161 (BREEDERS) No. 6 Age 23 wks

Other Material @ 22 wks from E. Durnham - Waynesville, Ohio
broiler floor grown
AE-Tomors UACE PURINA

50 PPLO Tested → NEGATIVE (All wattles swollen & injured)

PM1 ♂ thin; wattle internal organs negative

PM2 ♂ thin; air sac membranes cloudy; some yellow exudate

PM3 ♂ - V thin; internal organs negative

PM4 ♂ - U thin; INTERNAL ORGANS NEGATIVE

PM5 ♂ - thin; INTERNAL ORGANS NEGATIVE

PM6 ♂ - V thin; INTERNAL ORGANS NEGATIVE

Diagnosis Injury Wattle (PPLO susceptible)

Reported. Date Summary 5/17 By SN

Blood Sample

1 → 6



18159-2	-
RC	-
LC	-
TC	-

P₂

Department of Avian Diseases

Date 3-V-71 Accession No. -18459

From John Hartford U.I.A. B. Glob

Address Wister, Pa

Breed 5 (10) No. 3 Age 4 wks.

Other Material Glob
8% loss vaccine (12/wk last 2 wks) 12/CAGE March 7 days
13,000 max. exs. dehydrated TIOGA FEED
20.

Test PPLO

PM1D² - dehydrated

PM2 - internal organs negative

Diagnosis Dehydration (PPLO susceptible)

Reported. Date Summary 5/17 By Ly

Blood Samp
LC, AC, TC, 2



E

Department of Avian Diseases

Date A-V-71 Accession No. -18160

From William Bonessa

Address 169 Belmont St. 683-6705

Breed Guail (Camule) No. 1 Age 1 yr

Other Material

1/75 AGWAY GAME & TURKEY STARTER
600.0000

PMID: large infarct liver friable w/eterakis

Diagnosis No Diagnosis

Reported. Date Oral tet. By Sn

Head A
Liver small colonie
hemorrhagic
- lost unable to culture

SEGS
Liver hemorrhagic

✓

Department of Avian Diseases

Date 4-V-71 Accession No. 18161
 From HENRY BECKER
 Address 1401 Sweet Rd NL 2-6231
 Breed White Holland (Turkey) No. 1D Age
 Other Material 2/50

PMID - vent traumatized lungs congested
intestinal contents thick & white -
micro exam negative for protozoa

Diagnosis Trauma

Reported. Date April

Blood A
 liver - swollen liver liver
 heart - NSB
 BGR
 liver - NSB
 heart - NSB

By SN
 SSGS
 LH - NSB
 NT - Coli



BR8 (marked)

E

Department of Avian Diseases

18/31

Date 4-11-71 Accession No. 18162
From Bert Weidner U.A. C. Barthel
Address Eden, N.Y.
Breed 7/8 N breeders No. 2 (1 Do) Age 68 wks
Other Material
mortality, little
4300 high broiler product low 4 wks ago
NF-180

PM100A - fair flesh; ovary functioning;
lungs partially congested (heart prostration)

PM2 (Red) Subcutaneous abscess head; Lt. wht.
ribs soft sternum pliable air sac membranes
cloudy with yellow exudate

Diagnosis Osteoporosis, Hepatitis, (P110??)

Reported. Date Summary 5/17 By

Clood Samp
1 + RED

ECB
2 - Pos.

✓

BR9

Department of Avian Diseases

18132

Date 4-V-71

Accession No. 18163

From Bert WEIDNER

WIA G. Barthel

Address EDEN, N.Y.

Breed 1/4 N breeders

No. 2 Age 53 wks

Other Material

5200 bressler produc - decent

4 wks ago
NE-180

pm (gr) Lt. wht. mottled liver

PM2 white - thin; molting; tumors intestine;
spleen enlarged

Diagnosis Hepatitis (P110 susceptible)

Reported.

Date

summary 5/17

By

Sn

Blood Samp
White & Green

BCG
1 - Pos
2 - Pos

✓

1+	18164	yellow	2+
		white	1+
		RED	ppt
		LIME	1+

FATTY SERUM

Department of Avian Diseases

Date 4-V-71 Accession No. -18164
From John GREDZINSKI V/A G. Barthel
Address NORTH COLLINS
Breed HEN No. 4 Age 74 wks.

Other Material

high mortality 55%
88.00 PRODUCE no med.

Lot of feathers around - egg quality - fair

PM1 - fair flesh; ribs soft, sternum pliable
liver somewhat enlarged injury skin

PM2 lime U. thin lymphoid tumors liver, ovary & omentum

PM3 white Lt wht, old hematocysts liver; long bones
thickened

PM4 Yellow Lt wht; greenish cast liver; molting

Diagnosis Osteopetrosis, CLF, Osteopetrosis, V. lympho. (H₂O??)

Reported. Date Summary 5/72 By Stn
2

Blood Samp
Red, white, lime,
Yellow

18165-1	-
2	-
3	-
LC	-
RC	-

Chautauque

Department of Avian Diseases

18104

Date 4-V-71 Accession No. 18163
From Leo Roman W.A. G. Baerhel
Address Dunkirk
Breed H&N No. 5 Age 15 wks.

Other Material

15,000 SAWDUST FLOOR

breed just got
new 2nd one
marek's

No coccidiosis
lost wt - NF-180
WESTADINE INH₂₀

✓ few lame

PM1 - Lt. wht. tumor - face; internal organs neg.
PM2 - Lt. wht. tumors pectoral muscle
PM3⁰⁷ - Lt. wht; internal organs negative

Diagnosis Tumors (not identified) (PPLO susceptible)

Reported. Date Summary 5/7 By Sh

Blood smap
1 → 3
LC + RC (20)

✓

18166M-Pink	BC	-
	LC	-
	RC	-
U. GREEN	NC	-
	LC	-
	RC	-

Ross marked

LB 2

E

Department of Avian Diseases

18130

Date 4-8-71 Accession No. 18163

From WEIDNER FARMS VIA C. Barthel

Address North Collins

Breed H&N No. 6 Age 24 wks 25 wks

Other Material Ross & Rowley Growers

9,000 CAGES no med.

Diagnosis (P/O susceptible)

Reported. Date Summary 5/17 By

2/000 SAMP
marked - GREEN
- RE - NC
marked PINK
- RE - RE

KREHER

Genesee

Department of Avian Diseases

Date 4-V-71 Accession No. 18167
From Stephen Hawley VIA J. CHRISTIANSEN
Address BANK ST. BATAVIA FI 3-6708
Breed SHAYERS No. 3(10) Age 7 wks
Other Material Owl Kill FARMS Albany, N.Y. Amper 0125
25-30 birds SHAW & SHAWINGS Grand New York Amper 0125
16,000 last few days + 1000 marks All PASH GROWER W
debeated 1 wk ago Sat. depressed & cullish.

PM1D - Intussusception

PM2 - 14 wks; marked enteritis with white
streaks - anterior 1/2; oocysts E. acervulina & E. brunetti,

PM3 - thin; enteritis with ulcers anterior 1/4
oocysts

Diagnosis Intussusception, E. acervulina, E. brunetti, ulcerative enteritis
Reported. Date Oral to Jim C. By SL



Department of Avian Diseases

Date 5-V-71 Accession No. -18168From DEAN Williams VIA Charles PierceAddress West ValleyBreed DE KALB No. 6(30) Age 26 wksOther Material Bernard Jones → North NORWELL @ 20 wks114 8920 3 / CAGES PROV new marks 70% PROD Purina Pile-Lay Temp 416 NF-180PM1 - thin; Prolapse; Vent traumatized; Kidneys enlarged - full of uratesPM2 - V. thin; Liver, spleen & Kidneys enlargedPM3 - V. thin; VAGUS & Sciatic NERVES enlargedPM4D - Prolapse - traumatized; good flesh;ovary functioningPM5D - Thin; tumors liver, omentum, ovary, Bursa of FabriciusPM6D - thin; liver, spleen & Kidney enlargedDiagnosis Neural & lymph (Hio immune)Reported. Date Summary 5/17 By ShBlood SamP#1, 2, 3

Department of Avian Diseases

Date 5-V-71 Accession No. -18169

From DEAN Williams via C Perce

Address. West Valley

Breed KIMBER No. 2 Age 23 wks

Other Material J. Chamberlain @ 17 wks

23/805 3/CAGE Branch New Maret > UACC 85% produc. Purina Pro-Lay mild Temp
4165 NF-180

AML - V. thin; LIVER & KIDNEY ENLARGED; tumors
omentum

Qm2- Vthin; CAUGHT IN wire-traumatized

Diagnosis Visc Lympho, Injury (C/W susceptible)

Reported. Date Summary 5/12 By Ln

Blood Samp
182

E

Department of Avian Diseases

Date 5-V-71 Accession No. -18170

From RICHARD BARTZ

Address RD 2 - East Aurora 652-7340

Breed H&N No. 1D Age 1 1/2 yrs

Other Material WEIDNER HATCHERY @ 1 day

15% since start 80% floor STRAW 80% PRODUCE LAPLACE BROILER CONC

Some Resp.

PMID - fair flesh; Lice; necrotic foci liver;
hydro pericardium; peritonitis; lungs
congested; ascarids 10⁺

Diagnosis Lice, Ascarids

Reported. Date Oral tel 5/12/71 By Lu

Blood A
Heart - NSG
Liver - NSG
A. & S. - NSG

Rx - TURAZOLIDONE
TETRACYCLINE
for 7-10 days

CATTARAUGUS

Department of Avian Diseases

Date 7-V-71 Accession No. -18171
From RAY Luksch VIA W. Weydman
Address S. Dayton, N.Y. 988-3310
Breed Rabcock B 300 No. 3 Age 27 wks
Other Material Rabcock @ 2 wks Kranda - Moscow, Pa
2350 23 CAGES Bronch 1400 CORN
80% (CAPAC-29000) NEW 600 Kraft 37% Conc.
PROD. SIZE good - 10% of egg yolks are pale 1.7.5.7a practica

PM1 - Lt. wht; ovary functioning; Ascarids 5+

PM2 Gr. ff ovary functioning; few ascarids

yolk normal

PM3 Yel - fair flesh; ovary functioning; ascarids 10+

micro exam neg

Diagnosis Ascarids

Reported.

Date

Letter 5/17

By

Sn

Blood Samp

Ortel & Weydman 5/10

1 Ga, Yel.

R. Venter

Wyoming

Department of Avian Diseases

18117

18150

Date 7-V-71 Accession No. 18172
From MR. FAHY
Address South Road ARCADE 492-1747
Breed CURNISH x W R CROSS No. 1D ♂ Age 18 mos. & 3 wks
Other Material Morrison's hatchery N. J.
2nd floor

PMID ♂ good flesh; foot pads thickened -
cracked & necrotic (planter necrosis)
Liver & spleen congested

Diagnosis planter necrosis

Reported. Date

Oral

By

Sh

Blood A

Liver - no growth
Sp - no growth
Heart - no growth

B. Green

Liver - no growth
Spleen - no growth
Heart - no growth

SGS

LSH - NSG
Int. - NSG



Department of Avian Diseases

18161

Date 10-11-71

Accession No. 18173

From HENRY BECKER

Address 1401 SWEET RD E. Aurora, IL 2-6231

Breed White Holland Turkey No. 2D Age 10 days

Other Material Hoffman Hatchery Pa

50 floor straw

Agway Turkey Crumbs
Amprol 9.6% Sol bacitracin

PM1D (white) - Slight congestion lungs
heart muscle pale gizzard full of
grit; catarrhal enteritis; grit in intestine

PM2D (bronze) gizzard full of grit
enteritis with grit in intestine

Diagnosis Enteritis (grit).

Reported. Date

10-11-71

By

SN

3 blood A
liver - white - Ruten
heart - white - Ruten
liver - Cali + Ruten
heart - Cali + Ruten

B. Green
white Liver - Ruten
Heart - Ruten
liver - Cali
bronze Heart - Cali

SBGS
L+H W -
L+H B -
Int W -
Int B -



Department of Avian Diseases

Date 10-V-71 Accession No. 18171

From Mrs Clayton Hopper 652-7740

Address 4 Rod RD. E. Aurora

Breed Pheasant No. 1 Age 1 yr

Other Material own hatch

300 outdoors

4 with runny behinds

Purina Game bird layer
Terryman 10% H₂O
last week (4 days)
hydra

PMI - prolapse; traumatizes; gape worms
trachea; ova developing
numerous capillaria & ova - crop
capillaria worms demonstrated - crop

Diagnosis Prolapse, Syngamus trachea, Aspullerii

Reported. Date Anal By Sm

Department of Avian Diseases

Date 10-V-71 Accession No. -18175

From Mrs. ECELWORTH

Address 4789 SENECA ST.

Breed GOLDEN SEABRIGHT No. 1 ♂ Age 2 yrs

Other Material Mr. ? Cole Rd O.P.

3

foam in medial canthus eye
lice & SCALEY leg mites

Diagnosis Lice, Knemidokoptes mutans, Resp Inf

Reported. Date Anal.

By

[Signature]
✓

Typed as VARACOLON ARIZONA 5/19/71

E

Department of Avian Diseases

18142

Date 10-1-71 Accession No. 18173

From GERALD POLCYN

Address 5-751 FOUR ROD RD Alden

Breed Turkey No. 1 ♀ Age 5 wks

Other Material

25

PM 1/2 size of rest of flock

gasping for air & diarrhea

CASEOUS EXUDATE AIR SAC

Diagnosis Paratyphoid

Reported. Date By

Blood A.
Liver - no growth
Heart - no growth
A.S. - Sal.?

B.G.
Lio - no growth
Heart - no growth
A.S. - Sal

SBGS
L.H.S. -
Int -
SAB. - A.S. - no mold.

LB1

E

Department of Avian Diseases

18119

Date 11-V-71 Accession No. 18177
 From WEIDNER FARMS via G. Barthel
 Address North Collins
 Breed H&N No. 2 Age 68wks

Other Material
 mortality little high; egg prodn dropping

PM1 fair flesh; OVARY functioning

PM2 - fair flesh; completing molt
 OVA beginning to develop

Diagnosis Molting (P/O immune)

Reported. Date summary 5/72 By [signature]

Blood Sample
 1 & 2

Blood A
 Liver 1. megablasts
 2. megablasts



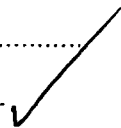

184

E

Department of Avian Diseases

18120
~~18091~~

Date 11-V-71 Accession No. -18173
From Weidner Farms VIA C. Barthel
Address North Collins
Breed H & N No. 2(1000) Age 79 wks

Other Material
mortality little ~~eg~~ high; drop in produce.

PM100 - ~~Good~~ Ovary functioning (smothered in box)

PM2 - ~~But~~ flesh ovary functioning liver mottled; cystic oviduct (right)

Diagnosis Cystic oviduct (H&N immune)

Reported. Date Summary 5/72 By SN

Blood Samp

1 & 2

Blood A
Liver 1 - negative
2 - negative

✓

18179-1	-
2	-
3	-
4	-

AG
BR #10
marked

PPLO

Department of Avian Diseases

18122

Date 11-V-71 Accession No. 18179

From Bert WEIDNER VIA C. Barthel

Address EDEN, N.Y.

Breed H & N BREEDERS No. 4 Age 7 WKS.

Other Material
2000 pile ups floor stays DAY STAYERS

- PM1 - fair flesh; internal organs negative
PM2 - fair flesh; bursa of fabricius mucosa hyperemic
PM3 - fair flesh; internal organs negative
PM4 - fair flesh; internal organs negative

Diagnosis

(PPLO susceptible) (infectious bursal disease)

Reported.

Date Summary 5/12

By

Blood Sample

#1 → 4

R heat

18180-1	-
2	-
3	-
41	-

AB
pplo

Department of Avian Diseases

18/23

Date 11-V-71 Accession No. 18180

From WEIDNER FARMS VIA G. BARTHEL

Address EDEN

Breed H & N No. 4 Age 8 wks

Other Material WEIDNER

16,000 pile ups floor STAYS DRY

STARTER NIDRATUR

PM1 - internal organs negative; fair flesh

PM2 - fair flesh; internal organs negative

PM3 - fair flesh; internal organs negative

PM4 Lt. wht.; slight enteritis; few oocysts

Bursa of Fabricius somewhat enlarged

mucosa hyperemic

Diagnosis Int. coeci (m. p. l.). (PPLO susceptible) (Mayhew)

Reported. Date Summary 5/12 By

Blood Samp

#1 → 4

R heat ✓

5 days	18181-1	-
	2	-
	3	-
12 days	1	-
	2	-
	3	-

AC ppLo marked 12 days

E

Department of Avian Diseases

Date 11-V-71 Accession No. -18181
From WEIDNER FARMS VIA G. BARTHEL
Address EDEN
Breed H&N No. 6 Age 5 days
Other Material WEIDNER HATCHERY
19,000 Tot. 1 CAGES 1 Starter

PM1 - internal organs negative
PM2 - internal organs negative
PM3 - internal organs negative
PM4 - " " "
PM5 - " " "
PM6 - " " "

Diagnosis Negative (PPLO susceptible)

Reported. Date Summary 5/17 By Ln
2

✓

PM6 - Lt. wht.; lame; hocks enlarged with
exudate, leg traumatized; internal organs
negative

18182-2	-
3	-
4	-
5	-
6	-

Call HARRAUGUS

Department of Avian Diseases

18156

Date 11-V-71 Accession No. 18182
 From BIRDS FOOT ACRES VIA
 Address HINSDALE, N.Y.
 Breed Kimber 137 No. 6 (10) Age 12 wks.
 Other Material MARSHALL'S @ 1 day
~~#200~~ 2200 floor SHAVINGS BRON
MARKS

PM10 - thin; ASCITES; tumor OVARY
PM2 - lt wht; hocks enlarged with exudate;
 internal organs negative
PM3 - lt wht; hocks enlarged with exudate
 slight enteritis
PM4 - lt wht; hocks & foot pads enlarged with
 exudate; internal organs negative
PM5 - thin; dehydrated; internal organs neg.
 Diagnosis synovitis; Tumor (not classified)

Reported, Date Chal tet.
31000 SAMP Blood FARR
 # 2 → 6
 Hocks 2 - No growth
3 - " "
4 - " "
5 - " "
6 - " "

By 5/12 Chal tet to Ben Nevin

Chautauqua

Department of Avian Diseases

Date 11-V-71 Accession No. -18183

From Kasbahrn Poultry VIA R.A. BAKER

Address FREDONIA, N.Y.

Breed Honegger No. 5(10) Age 7 wks.

Other Material Honegger Forest City, Ill.

1/DAY SAW DUST NEW 0.08 NEW 0.125
4/200 floor 0.001 7 days AMRAC
MARKS Wayne Corn

Dumpy Looking

PM1 - thin; marked diffuse enteritis with
ulcers; micro exam negative for coccidia

PM2 - thin; pericarditis perihepatitis ulcers intestine
perforating; caseous unabsorbed yolk

PM3 - thin; small; ulcers intestine

PM4 - thin; diffuse enteritis with ulcers - posterior 1/2
micro exam negative

PM5 - fair flesh; patch enteritis with ulcers mid intestine

Diagnosis Ulcerative enteritis

Reported. Date Summary 5/17 By SL

SKS
Yolk



181842 -

Chautauqua

Department of Avian Diseases

Date 11-V-71 Accession No. -18184

From Kasbohm Poultry VIA R.A. BAKER

Address FREDONIA, N.Y.

Breed ARBOR ACRES AA[#] 26 No. 2 (10) Age 18 WKS

Other Material ARBOR ACRES GLASTONBURY Conn.
13 in 2ms 1/2 DAY SAWDUST new ground 7 DAYS 0.125 Ampol
1800 floor WAYNE Corn + Corn

PM1 thin; liver spleen & Kidney greatly enlarged

PM2 - Lt. wht; ^{some} Sciatic nerves enlarged

Diagnosis Neural & Visc Lymph

Reported. Date Summary 5/17 By 

Blood Samp
#2

✓

Wyoming

Department of Avian Diseases

Date 12-V-71 Accession No. -18185
From Apple Hill Farm VIA MARCIA ELSTACE
Address Castile, NY 493-2398
Breed Babcock B300 No. 5(3D) Age 21 wks
Other Material Babcock @ 20 wks KARANDA - Mt Cobb, Pa.
3/1000 tiered roost 35% New branch 16 wks
partial litter PROD. marets AGWAY feed (conc)
& home mix
Blue combs & wattles inactive die within day 1 lb. bifuram - 3 wks
PM1D - Lt wht: dehydrated: urates heart: kidneys pale,
~~PM1D~~ canorous: chalky white
PM2D - Lt wht: dehydrated: urates liver & heart
Kidney full of urates pancreas mottled
PM3D - Lt wht: dehydrated: urates liver & heart: kidney
full of urates: pancreas mottled
PM4 - Lt wht: dehydrated
PM5 - Lt thin: severely debeked:
Diagnosis Dehydration, severe debeking
Reported. Date Dr. L. H. Custer By [Signature]
Rf Waters ✓
+ Malleson

(MABON FARM)

Department of Avian Diseases

Date 20-V-71 Accession No. -18183
From GEORGE Church VIA Everett Henderson
Address UPPER Mt. ROAD SANBORN 731-3831
Breed SHADERS No. 2(10) Age 23 wks

Other Material Kreher's @ 20 wks

4 ^{in 2 days}
350

50 EGGS

WAYNE CONC ^{home} + grains

PM 10 Severe hemorrhagic enteritis middle $\frac{2}{3}$
Schizonts; ovary functioning

PM 2 - severe enteritis middle $\frac{2}{3}$ shizonts
ovary functioning

Diagnosis E. necatrix

Reported. Date

Oral fed 5/21/71
to Mrs Church.

By

Sn

Rx treat for cocci
+ Amprol infed.

any other pullets should be (started) fed
Coccidiostat in feed (Amprol 0.0125%) for 3-4 wks